Masahiro Daimon

List of Publications by Year in descending order

Source: https://exaly.com/author-pdf/9490507/publications.pdf Version: 2024-02-01

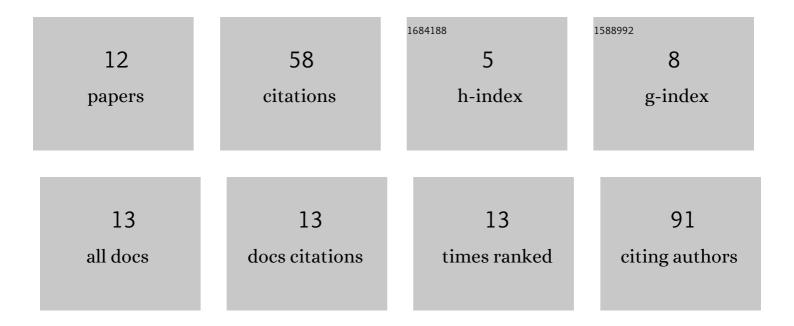

MASAHIPO DAIMON

#	Article	IF	CITATIONS
1	IgG4-positive cell infiltration in various cardiovascular disorders - results from histopathological analysis of surgical samples. BMC Cardiovascular Disorders, 2017, 17, 52.	1.7	19
2	Successful Surgical Treatment for Dilated Cardiomyopathy With Cardiac Sarcoidosis. Annals of Thoracic Surgery, 2007, 84, e12-e13.	1.3	12
3	A Case of Aortic Stenosis with Serum IgG4 Elevation, and IgG4-Positive Plasmacytic Infiltration in the Aortic Valve, Epicardium, and Aortic Adventitia. International Heart Journal, 2018, 59, 1149-1154.	1.0	7
4	IgG4-Positive Plasmacytic Infiltration in Aortic Wall and Aortic Valve Surgical Samples and Its Relation to Preoperative Serum IgG4 Levels. International Heart Journal, 2019, 60, 688-694.	1.0	6
5	Outcomes of Thoracic Aortic Surgery in Patients With Coronary Artery Disease ― Based on the Japan Adult Cardiovascular Surgery Database ―. Circulation Journal, 2019, 83, 978-984.	1.6	6
6	Aneurysm of a Right-Sided Descending Aorta With a Normal Left-Sided Aortic Arch. Annals of Thoracic Surgery, 2008, 85, 641-643.	1.3	3
7	Ruptured Coronary Aneurysm with a Congenital Coronary Arteriovenous Fistula. Japanese Journal of Cardiovascular Surgery, 2015, 44, 198-202.	0.0	2
8	Repetitive complications after prosthetic graft for inflammatory aortic aneurysm. SAGE Open Medical Case Reports, 2013, 1, 2050313X1351323.	0.3	1
9	Repair of a Kommerell's diverticulum with an absent left subclavian artery and a right aortic arch. Journal of Cardiac Surgery, 2018, 33, 149-150.	0.7	1
10	A modified multi-patch technique for double-layered repair of ischemic posterior ventricular septal rupture. Surgical Case Reports, 2018, 4, 27.	0.6	1
11	A surgical case of primary perivascular epithelioid cell tumor of the heart. Journal of Cardiac Surgery, 2020, 35, 1732-1735.	0.7	0
12	Perforation of a Vascular Prosthesis Caused by Calcified Foci on the Aortic Cuff Remaining Late after Thoracic Aortic Aneurysm Repair. The Journal of Japanese College of Angiology, 2020, 60, 161-165.	0.0	0