Hao Xiang

List of Publications by Year in descending order

Source: https://exaly.com/author-pdf/9490488/publications.pdf Version: 2024-02-01

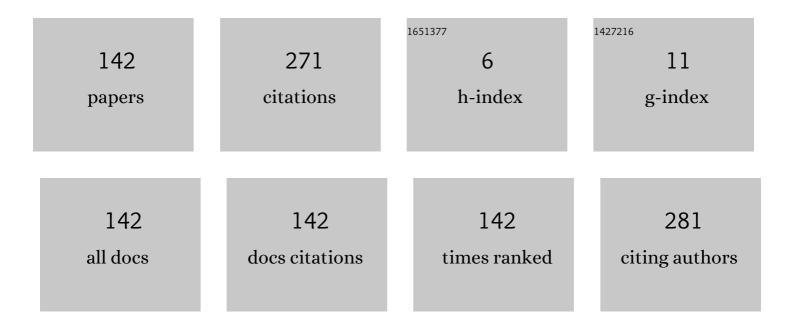

HAO XIANO

#	Article	IF	CITATIONS
1	Treatment of Barcelona Clinic Liver Cancer Stage C hepatocellular carcinoma: liver resection versus TACE and beyond. Annals of Translational Medicine, 2020, 8, 1209-1209.	0.7	0
2	High prevalence of asymptomatic internal hernias after laparoscopic anterior resection in a retrospective analysis of postoperative computed tomography. International Journal of Colorectal Disease, 2020, 35, 929-932.	1.0	7
3	Survival, tumour response and safety of 70â€150 μm versus 100â€300 μm doxorubicin drugâ€eluting beads ir transarterial chemoembolisation for hepatocellular carcinoma. Journal of Medical Imaging and Radiation Oncology, 2019, 63, 802-811.	ו 0.9	17
4	The "Bovine Aortic Arch― Time to Rethink the True Origin of the Term?. American Journal of Neuroradiology, 2019, 40, E7-E8.	1.2	0
5	How often does computed tomography (CT) of the brain demonstrate a cause for psychosis? A 7-year retrospective study at a tertiary metropolitan hospital. Australasian Psychiatry, 2019, 27, 183-186.	0.4	1
6	Horseshoe lung. Journal of Medical Imaging and Radiation Oncology, 2018, 62, 32-32.	0.9	0
7	Staghorn sign: Extraâ€abdominal desmoid fibromatosis. Journal of Medical Imaging and Radiation Oncology, 2018, 62, 157-158.	0.9	0
8	Tadpole appearance: Azygous fissure. Journal of Medical Imaging and Radiation Oncology, 2018, 62, 48-48.	0.9	1
9	Tail sign: Soft tissue tumour. Journal of Medical Imaging and Radiation Oncology, 2018, 62, 163-163.	0.9	1
10	Seagull appearance: Vascular anatomy on ultrasound. Journal of Medical Imaging and Radiation Oncology, 2018, 62, 104-104.	0.9	0
11	Zebra spleen and liver. Journal of Medical Imaging and Radiation Oncology, 2018, 62, 117-117.	0.9	0
12	Beaking of bowel: Bowel obstruction. Journal of Medical Imaging and Radiation Oncology, 2018, 62, 55-55.	0.9	1
13	Beaver tail liver: Anatomic variant. Journal of Medical Imaging and Radiation Oncology, 2018, 62, 57-57.	0.9	8
14	Horseshoe abscess: Hand. Journal of Medical Imaging and Radiation Oncology, 2018, 62, 143-143.	0.9	1
15	Fish tail pancreas: Anatomic variant. Journal of Medical Imaging and Radiation Oncology, 2018, 62, 76-76.	0.9	0
16	Porcupine appearance: Gout. Journal of Medical Imaging and Radiation Oncology, 2018, 62, 149-149.	0.9	0
17	Snake or serpent sign: Hydatid. Journal of Medical Imaging and Radiation Oncology, 2018, 62, 107-107.	0.9	1
18	Tadpole adrenal and seagull adrenal: Normal anatomic appearance. Journal of Medical Imaging and Radiation Oncology, 2018, 62, 112-112.	0.9	0

#	Article	IF	CITATIONS
19	Bullfrog swallow: Bilateral pharyngocoeles. Journal of Medical Imaging and Radiation Oncology, 2018, 62, 59-59.	0.9	2
20	Chipmunk swallow: Piecemeal deglutition. Journal of Medical Imaging and Radiation Oncology, 2018, 62, 65-65.	0.9	0
21	Crow's feet appearance: Fissured gallstones. Journal of Medical Imaging and Radiation Oncology, 2018, 62, 70-70.	0.9	1
22	Anemone appearance: Papillary fibroelastoma. Journal of Medical Imaging and Radiation Oncology, 2018, 62, 12-12.	0.9	3
23	Dromedary hump: Anatomic variant. Journal of Medical Imaging and Radiation Oncology, 2018, 62, 72-72.	0.9	1
24	Tail sign: Phlebolith. Journal of Medical Imaging and Radiation Oncology, 2018, 62, 113-113.	0.9	2
25	Pes anserinus: Normal anatomy. Journal of Medical Imaging and Radiation Oncology, 2018, 62, 148-148.	0.9	1
26	Scotty dog: Normal anatomy – pars interarticularis. Journal of Medical Imaging and Radiation Oncology, 2018, 62, 152-152.	0.9	1
27	Snail shell sign: Testicular/ovarian torsion. Journal of Medical Imaging and Radiation Oncology, 2018, 62, 106-106.	0.9	1
28	Staghorn calculus. Journal of Medical Imaging and Radiation Oncology, 2018, 62, 111-111.	0.9	2
29	Araneid limbâ€like sign: Eosinophilic enteritis. Journal of Medical Imaging and Radiation Oncology, 2018, 62, 53-53.	0.9	4
30	Beakâ€ŧype Pellegrini Stieda lesion. Journal of Medical Imaging and Radiation Oncology, 2018, 62, 120-120.	0.9	1
31	Bull'sâ€eye sign: Various manifestations in the gastrointestinal tract. Journal of Medical Imaging and Radiation Oncology, 2018, 62, 60-60.	0.9	1
32	Animal signs in Radiology: method of creating a compendium. Journal of Medical Imaging and Radiation Oncology, 2018, 62, 7-11.	0.9	3
33	Goose neck appearance: Endocardial cushion defect. Journal of Medical Imaging and Radiation Oncology, 2018, 62, 31-31.	0.9	0
34	Horseshoe sign: Sigmoid volvulus. Journal of Medical Imaging and Radiation Oncology, 2018, 62, 85-86.	0.9	3
35	Fish hook ureter: 2 types of variant course. Journal of Medical Imaging and Radiation Oncology, 2018, 62, 75-75.	0.9	0
36	Seagull sign: Peritoneal line on rectal MRI. Journal of Medical Imaging and Radiation Oncology, 2018, 62, 105-105.	0.9	0

#	Article	IF	CITATIONS
37	Rat tail sign: Breast implants. Journal of Medical Imaging and Radiation Oncology, 2018, 62, 42-42.	0.9	Ο
38	Fishnet/cobweb ovary: Haemorrhagic ovarian cyst. Journal of Medical Imaging and Radiation Oncology, 2018, 62, 77-77.	0.9	2
39	Butterfly vertebra: Congenital variant. Journal of Medical Imaging and Radiation Oncology, 2018, 62, 121-122.	0.9	4
40	Cobra head sign: Ureterocele. Journal of Medical Imaging and Radiation Oncology, 2018, 62, 67-67.	0.9	1
41	Chicken intestine: Intestinal tuberculosis. Journal of Medical Imaging and Radiation Oncology, 2018, 62, 62-62.	0.9	2
42	Feather pattern: Muscle disease. Journal of Medical Imaging and Radiation Oncology, 2018, 62, 133-134.	0.9	0
43	Claw sign: Origin of a mass. Journal of Medical Imaging and Radiation Oncology, 2018, 62, 66-66.	0.9	4
44	Parrot beak and fish mouth signs: Meniscal tear. Journal of Medical Imaging and Radiation Oncology, 2018, 62, 146-146.	0.9	1
45	Lobster claw sign: Renal papillary necrosis. Journal of Medical Imaging and Radiation Oncology, 2018, 62, 90-90.	0.9	5
46	Avian appendix: Anatomic variant. Journal of Medical Imaging and Radiation Oncology, 2018, 62, 54-54.	0.9	0
47	Bird's beak configuration: Thoracic aortic graft. Journal of Medical Imaging and Radiation Oncology, 2018, 62, 19-19.	0.9	0
48	Chinese dragon: Splenic artery. Journal of Medical Imaging and Radiation Oncology, 2018, 62, 64-64.	0.9	1
49	Serpentine lines: Osteonecrosis. Journal of Medical Imaging and Radiation Oncology, 2018, 62, 153-153.	0.9	0
50	Horseshoe adrenal: Anatomical variant. Journal of Medical Imaging and Radiation Oncology, 2018, 62, 82-82.	0.9	0
51	Seagull sign: Respiratory motion artefact. Journal of Medical Imaging and Radiation Oncology, 2018, 62, 46-46.	0.9	1
52	Tadpole sign: Ganglion. Journal of Medical Imaging and Radiation Oncology, 2018, 62, 161-161.	0.9	0
53	Rat tail appearance: Gastrointestinal strictures. Journal of Medical Imaging and Radiation Oncology, 2018, 62, 102-102.	0.9	0
54	Pig bronchus. Journal of Medical Imaging and Radiation Oncology, 2018, 62, 34-34.	0.9	1

#	Article	IF	CITATIONS
55	Pleural mouse: fibrin bodies. Journal of Medical Imaging and Radiation Oncology, 2018, 62, 36-36.	0.9	0
56	Antler sign: Pulmonary venous hypertension. Journal of Medical Imaging and Radiation Oncology, 2018, 62, 13-13.	0.9	2
57	Coracoid and coronoid: Normal anatomy. Journal of Medical Imaging and Radiation Oncology, 2018, 62, 128-129.	0.9	1
58	Elephants of Rogers: Normal anatomy. Journal of Medical Imaging and Radiation Oncology, 2018, 62, 130-130.	0.9	0
59	Gorilla rib: Anatomic variant. Journal of Medical Imaging and Radiation Oncology, 2018, 62, 139-140.	0.9	0
60	Cocoon sign: Sclerosing encapsulating peritonitis. Journal of Medical Imaging and Radiation Oncology, 2018, 62, 68-68.	0.9	1
61	Fish mouth sign: Bicuspid aortic valve. Journal of Medical Imaging and Radiation Oncology, 2018, 62, 29-29.	0.9	0
62	Gullâ€wing deformity: Osteoarthritis. Journal of Medical Imaging and Radiation Oncology, 2018, 62, 141-141.	0.9	2
63	Dog ears appearance: Ascites. Journal of Medical Imaging and Radiation Oncology, 2018, 62, 71-71.	0.9	0
64	Pleural tail sign: pleural tags. Journal of Medical Imaging and Radiation Oncology, 2018, 62, 37-37.	0.9	4
65	Rat bite erosion: Gout. Journal of Medical Imaging and Radiation Oncology, 2018, 62, 150-151.	0.9	0
66	Winking owl sign: Unilateral absent pedicle. Journal of Medical Imaging and Radiation Oncology, 2018, 62, 168-168.	0.9	4
67	Marsupial cava: Anatomic variant. Journal of Medical Imaging and Radiation Oncology, 2018, 62, 91-91.	0.9	1
68	Perirenal cobwebs: Perinephric stranding. Journal of Medical Imaging and Radiation Oncology, 2018, 62, 96-96.	0.9	2
69	Snakeskin sign: Oesophageal candidiasis. Journal of Medical Imaging and Radiation Oncology, 2018, 62, 108-109.	0.9	3
70	Snoopy sign: Congenital absence of the left pericardium. Journal of Medical Imaging and Radiation Oncology, 2018, 62, 47-47.	0.9	4
71	Moth eaten: Infiltrative destruction of bone. Journal of Medical Imaging and Radiation Oncology, 2018, 62, 144-144.	0.9	0
72	Rabbit's ears sign: Mucoid impaction in bronchi. Journal of Medical Imaging and Radiation Oncology, 2018, 62, 40-41.	0.9	0

#	Article	IF	CITATIONS
73	Leaping dolphin sign: Pneumoperitoneum. Journal of Medical Imaging and Radiation Oncology, 2018, 62, 87-87.	0.9	2
74	Feline oesophagus. Journal of Medical Imaging and Radiation Oncology, 2018, 62, 73-73.	0.9	0
75	Zebra stripe sign: Transverse sclerotic lines in the long bones. Journal of Medical Imaging and Radiation Oncology, 2018, 62, 169-170.	0.9	1
76	Tail sign: Pulmonary sclerosing pneumocytoma. Journal of Medical Imaging and Radiation Oncology, 2018, 62, 49-49.	0.9	3
77	Endosteal scalloping: Pattern of bone erosion. Journal of Medical Imaging and Radiation Oncology, 2018, 62, 131-132.	0.9	3
78	Coral reef aorta. Journal of Medical Imaging and Radiation Oncology, 2018, 62, 26-26.	0.9	0
79	Rabbit's ears: Pulmonary arteriovenous malformations. Journal of Medical Imaging and Radiation Oncology, 2018, 62, 39-39.	0.9	0
80	Playboy bunny and moose head sign: Hepatic veins in congestive heart failure. Journal of Medical Imaging and Radiation Oncology, 2018, 62, 99-100.	0.9	1
81	Anteater nose and reverse anteater signs: Calcaneoâ€navicular coalition. Journal of Medical Imaging and Radiation Oncology, 2018, 62, 118-119.	0.9	5
82	Claw osteophyte: Spine. Journal of Medical Imaging and Radiation Oncology, 2018, 62, 124-124.	0.9	0
83	Wasp waist sign: Congenital vertebral fusion. Journal of Medical Imaging and Radiation Oncology, 2018, 62, 166-167.	0.9	3
84	Pica: Eating disorder. Journal of Medical Imaging and Radiation Oncology, 2018, 62, 97-98.	0.9	1
85	Giant dog ear: Left atrial appendage aneurysm. Journal of Medical Imaging and Radiation Oncology, 2018, 62, 30-30.	0.9	0
86	Goose head: Pelvic floor spasm. Journal of Medical Imaging and Radiation Oncology, 2018, 62, 78-78.	0.9	0
87	Goose neck: Intestinal tuberculosis. Journal of Medical Imaging and Radiation Oncology, 2018, 62, 79-79.	0.9	0
88	Horseshoe appendix: Anatomical variant. Journal of Medical Imaging and Radiation Oncology, 2018, 62, 83-83.	0.9	1
89	Canine tooth: Mature cystic teratoma. Journal of Medical Imaging and Radiation Oncology, 2018, 62, 61-61.	0.9	1
90	Uterus didelphys: Anatomic variant. Journal of Medical Imaging and Radiation Oncology, 2018, 62, 115-115.	0.9	1

#	Article	IF	CITATIONS
91	Bird's beak sign: Achalasia. Journal of Medical Imaging and Radiation Oncology, 2018, 62, 58-58.	0.9	4
92	Bat wing or butterfly sign: Pulmonary oedema. Journal of Medical Imaging and Radiation Oncology, 2018, 62, 18-18.	0.9	0
93	Bovine aortic arch. Journal of Medical Imaging and Radiation Oncology, 2018, 62, 20-21.	0.9	4
94	Fish vertebrae: Osteoporosis. Journal of Medical Imaging and Radiation Oncology, 2018, 62, 135-136.	0.9	0
95	Crow's feet: Asbestos related lung changes. Journal of Medical Imaging and Radiation Oncology, 2018, 62, 27-27.	0.9	1
96	Plankton sign: Pleural effusion. Journal of Medical Imaging and Radiation Oncology, 2018, 62, 35-35.	0.9	3
97	Pectus carinatum: Chest deformity. Journal of Medical Imaging and Radiation Oncology, 2018, 62, 147-147.	0.9	6
98	Saddle embolism: Pulmonary thromboembolism. Journal of Medical Imaging and Radiation Oncology, 2018, 62, 43-43.	0.9	0
99	Chicken wing configuration: Left atrial appendage. Journal of Medical Imaging and Radiation Oncology, 2018, 62, 24-24.	0.9	0
100	Fish mouth appearance: Mitral valve. Journal of Medical Imaging and Radiation Oncology, 2018, 62, 28-28.	0.9	0
101	Horseshoe abscess: Perianal and giant abdominal abscess. Journal of Medical Imaging and Radiation Oncology, 2018, 62, 81-81.	0.9	1
102	Mickey mouse signs. Journal of Medical Imaging and Radiation Oncology, 2018, 62, 92-92.	0.9	0
103	Spider's web sign: Buddâ€Chiari syndrome. Journal of Medical Imaging and Radiation Oncology, 2018, 62, 110-110.	0.9	3
104	Swan neck deformity. Journal of Medical Imaging and Radiation Oncology, 2018, 62, 159-160.	0.9	8
105	Liver atoll sign: Inflammatory hepatocellular adenoma. Journal of Medical Imaging and Radiation Oncology, 2018, 62, 89-89.	0.9	1
106	Medullary sponge kidney. Journal of Medical Imaging and Radiation Oncology, 2018, 62, 93-94.	0.9	6
107	Ram's Horn Sign: Gastric antrum in Crohn's disease. Journal of Medical Imaging and Radiation Oncology, 2018, 62, 101-101.	0.9	4
108	Aortic beak sign: Aortic dissection. Journal of Medical Imaging and Radiation Oncology, 2018, 62, 14-14.	0.9	3

#	Article	IF	CITATIONS
109	Aortic webs and cobwebs: Aortic dissection and arteriopathies. Journal of Medical Imaging and Radiation Oncology, 2018, 62, 15-16.	0.9	3
110	Chinese dragon sign: Ulcerative colitis. Journal of Medical Imaging and Radiation Oncology, 2018, 62, 63-63.	0.9	1
111	Cor bovinum: Large heart. Journal of Medical Imaging and Radiation Oncology, 2018, 62, 25-25.	0.9	Ο
112	Pulmonary artery webs: Chronic pulmonary thromboembolism. Journal of Medical Imaging and Radiation Oncology, 2018, 62, 38-38.	0.9	1
113	Hidebound sign: Small bowel in systemic sclerosis. Journal of Medical Imaging and Radiation Oncology, 2018, 62, 80-80.	0.9	Ο
114	Bear paw sign: Xanthogranulomatous pyelonephritis. Journal of Medical Imaging and Radiation Oncology, 2018, 62, 56-56.	0.9	2
115	Cauda equina: Normal anatomy. Journal of Medical Imaging and Radiation Oncology, 2018, 62, 123-123.	0.9	6
116	Fish hook coeliac: Median arcuate ligament syndrome. Journal of Medical Imaging and Radiation Oncology, 2018, 62, 74-74.	0.9	4
117	Liver atoll sign: Nodular regenerative hyperplasia. Journal of Medical Imaging and Radiation Oncology, 2018, 62, 84-84.	0.9	0
118	Liver atoll sign: Nodular regenerative hyperplasia. Journal of Medical Imaging and Radiation Oncology, 2018, 62, 88-88.	0.9	0
119	Talar beak sign: Tarsal coalition. Journal of Medical Imaging and Radiation Oncology, 2018, 62, 164-165.	0.9	5
120	Scalloping of the liver: Pseudomyxoma peritonei. Journal of Medical Imaging and Radiation Oncology, 2018, 62, 103-103.	0.9	3
121	Chicken on a fence sign: Pericardial effusion. Journal of Medical Imaging and Radiation Oncology, 2018, 62, 23-23.	0.9	2
122	Frog leg: Radiographic view. Journal of Medical Imaging and Radiation Oncology, 2018, 62, 137-138.	0.9	0
123	Serpentine varices. Journal of Medical Imaging and Radiation Oncology, 2018, 62, 154-155.	0.9	0
124	Takotsubo syndrome. Journal of Medical Imaging and Radiation Oncology, 2018, 62, 50-50.	0.9	0
125	Vermiform appendix: Normal anatomy. Journal of Medical Imaging and Radiation Oncology, 2018, 62, 116-116.	0.9	1
126	Atoll sign: High resolution CT. Journal of Medical Imaging and Radiation Oncology, 2018, 62, 17-17.	0.9	0

#	Article	IF	CITATIONS
127	Mouse ear erosions: Psoriatic arthritis. Journal of Medical Imaging and Radiation Oncology, 2018, 62, 145-145.	0.9	2
128	Scimitar sign: Anomalous pulmonary venous drainage. Journal of Medical Imaging and Radiation Oncology, 2018, 62, 45-45.	0.9	0
129	Tracheal and bronchial stenosis: Rat tails and Webs. Journal of Medical Imaging and Radiation Oncology, 2018, 62, 51-52.	0.9	0
130	Oesophageal web. Journal of Medical Imaging and Radiation Oncology, 2018, 62, 95-95.	0.9	1
131	Tadpole sign: Stener lesion. Journal of Medical Imaging and Radiation Oncology, 2018, 62, 162-162.	0.9	5
132	Claw sign: MRI of degenerative disc disease. Journal of Medical Imaging and Radiation Oncology, 2018, 62, 125-125.	0.9	1
133	Claw toe. Journal of Medical Imaging and Radiation Oncology, 2018, 62, 126-126.	0.9	2
134	Bunny waveform: Early feature of subclavian steal syndrome. Journal of Medical Imaging and Radiation Oncology, 2018, 62, 22-22.	0.9	1
135	Crocodile jaw sign: Annular pancreas. Journal of Medical Imaging and Radiation Oncology, 2018, 62, 69-69.	0.9	1
136	Jellyfish sign: Pleural effusion. Journal of Medical Imaging and Radiation Oncology, 2018, 62, 33-33.	0.9	6
137	Turtle Shell: Appearance of liver in schistosomiasis. Journal of Medical Imaging and Radiation Oncology, 2018, 62, 114-114.	0.9	0
138	Gullâ€wing sign: Acetabular fracture. Journal of Medical Imaging and Radiation Oncology, 2018, 62, 142-142.	0.9	0
139	Shark's fin sign: Unilateral facet joint dislocation. Journal of Medical Imaging and Radiation Oncology, 2018, 62, 156-156.	0.9	1
140	Cockscomb appearance: Retrocalcaneal bursitis. Journal of Medical Imaging and Radiation Oncology, 2018, 62, 127-127.	0.9	0
141	Scalloping: Various signs in the chest. Journal of Medical Imaging and Radiation Oncology, 2018, 62, 44-44.	0.9	Ο
142	Systematic review and metaâ€analysis of the diagnostic accuracy of lowâ€dose computed tomography of the kidneys, ureters and bladder for urolithiasis. Journal of Medical Imaging and Radiation Oncology, 2017, 61, 582-590.	0.9	47