Crochan John O'Sullivan

List of Publications by Year in descending order

Source: https://exaly.com/author-pdf/88898/publications.pdf Version: 2024-02-01

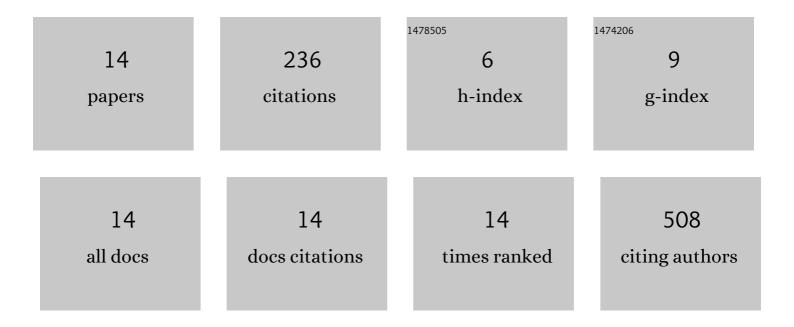

#	Article	IF	CITATIONS
1	Effect of Pulmonary Hypertension Hemodynamic Presentation on Clinical Outcomes in Patients With Severe Symptomatic Aortic Valve Stenosis Undergoing Transcatheter Aortic Valve Implantation. Circulation: Cardiovascular Interventions, 2015, 8, e002358.	3.9	107
2	Preinterventional screening of the TAVI patient: how to choose the suitable patient and the best procedure. Clinical Research in Cardiology, 2014, 103, 259-274.	3.3	38
3	Gender differences in patient and system delay for primary percutaneous coronary intervention: current trends in a Swiss ST-segment elevation myocardial infarction population. European Heart Journal: Acute Cardiovascular Care, 2019, 8, 283-290.	1.0	38
4	The impact of functional vs degenerative mitral regurgitation on clinical outcomes among patients undergoing transcatheter aortic valve implantation. American Heart Journal, 2017, 184, 71-80.	2.7	29
5	Optimizing clinical outcomes of transcatheter aortic valve implantation patients with comorbidities. Expert Review of Cardiovascular Therapy, 2015, 13, 1419-1432.	1.5	8
6	Can We Predict Quality of Life and Survival After Transcatheter Aortic Valve Replacement?. Circulation: Cardiovascular Interventions, 2015, 8, e003347.	3.9	6
7	Is There Currently a Place for Combined Mitral and Aortic Transcatheter Interventions?. Current Cardiology Reports, 2019, 21, 129.	2.9	3
8	Paradoxical embolism via a sinus venosus atrial septal defect causing an inferior ST-segment elevation myocardial infarction in a 23-year-old woman. BMJ Case Reports, 2016, 2016, bcr2016215184.	0.5	3
9	Left ventricular thrombus formation after acute myocardial infarction: vigilance still required in the modern era. Swiss Medical Weekly, 2015, 145, w14158.	1.6	3
10	Left ventricular pseudoaneurysm formation in a patient presenting with a subacute myocardial infarction. BMJ Case Reports, 2017, 2017, bcr-2017-222481.	0.5	1
11	Sudden cardiac arrest during emergency caesarean delivery in a 31-year-old woman, due to accelerated structural valve degeneration of an aortic valve bioprosthesis. BMJ Case Reports, 2015, 2015, bcr2015212575-bcr2015212575.	0.5	0
12	Intramural haematoma and delayed ischaemia of a non-target vessel following percutaneous coronary intervention: insights from optical coherence tomography. Acta Cardiologica, 2018, 73, 305-306.	0.9	0
13	An unusual cause of cardiac tamponade following pericardial window formation. Acta Cardiologica, 2018, 73, 183-184.	0.9	0
14	Transaortic Flow Rate Versus StrokeÂVolume Index in Low-Gradient Aortic Stenosis. JACC: Cardiovascular Imaging, 2019, 12, 1725-1727.	5.3	0