Engin Eceviz

List of Publications by Year in descending order

Source: https://exaly.com/author-pdf/8355511/publications.pdf Version: 2024-02-01

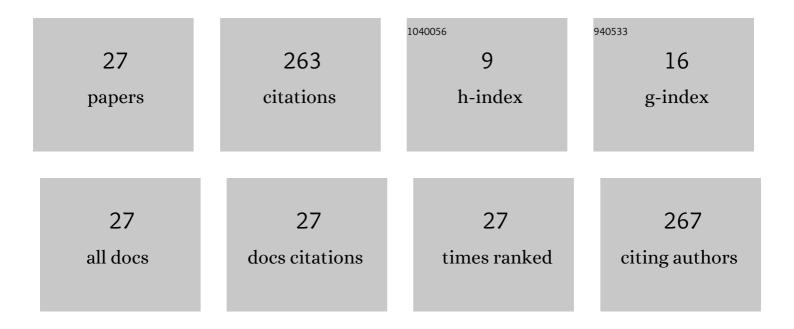

#	Article	IF	CITATIONS
1	Treatment of reverse oblique trochanteric femoral fractures with proximal femoral nail. International Orthopaedics, 2011, 35, 595-598.	1.9	38
2	Examination tests predictive of bone injury in patients with clinically suspected occult scaphoid fracture. Injury, 2009, 40, 1265-1268.	1.7	36
3	Reduction and fixation of radius neck fractures in children with intramedullary pin. Journal of Pediatric Orthopaedics Part B, 2010, 19, 289-293.	0.6	33
4	Distal unlocked proximal femoral intramedullary nailing for intertrochanteric femur fractures. International Orthopaedics, 2009, 33, 1397-1400.	1.9	30
5	Lack of experience is a significant factor in the missed diagnosis of perilunate fracture dislocation or isolated dislocation. Acta Orthopaedica Et Traumatologica Turcica, 2018, 52, 32-36.	0.8	18
6	Preliminary Report on the Role of Dry Needling Versus Corticosteroid Injection, an Effective Treatment Method for Plantar Fasciitis: A Randomized Controlled Trial. Journal of Foot and Ankle Surgery, 2019, 58, 301-305.	1.0	17
7	The effect of topical and systemic tranexamic acid on fracture healing in rats. Acta Orthopaedica Et Traumatologica Turcica, 2020, 54, 207-212.	0.8	12
8	Tenosynovial giant cell tumor in the foot and ankle. Foot and Ankle Surgery, 2020, 26, 712-716.	1.7	10
9	Bilateral clavicle osteomyelitis: A case report. International Journal of Surgery Case Reports, 2014, 5, 932-935.	0.6	9
10	Tenosynovial Giant Cell Tumor in the Hand: Experience with 173 Cases. journal of hand surgery Asian-Pacific volume, The, 2020, 25, 158-163.	0.4	9
11	Treatment of T¶nnis type II hip dysplasia with or without open reduction in children older than 18 months: A preliminary report. Journal of Children's Orthopaedics, 2009, 3, 307-311.	1.1	8
12	Shoelace Technique Plus Negative-Pressure Wound Therapy Closure in Fasciotomy Wounds. Advances in Skin and Wound Care, 2020, 33, 497-500.	1.0	8
13	Lateral dislocation of the knee joint after total knee arthroplasty: a case report. Cases Journal, 2008, 1, 75.	0.4	5
14	Early prediction of outcomes in hip fractures. Journal of Pediatric Orthopaedics Part B, 2016, 25, 228-233.	0.6	5
15	Mid-term radiological and clinical results of incomplete triple pelvic osteotomy. Acta Orthopaedica Et Traumatologica Turcica, 2016, 50, 660-664.	0.8	5
16	Chondroprotective effect of salicylate and chloroquine in pyogenic septic arthritis. Advances in Therapy, 2008, 25, 133-142.	2.9	4
17	Comparison of Intramedullary and Extramedullary Fixation of Basicervical Fractures of the Femur in the Elderly: A Prospective Randomized Study. Haseki Tip Bulteni, 2020, 58, 169-175.	0.3	4
18	Factors Predicting the Outcomes of Incomplete Triple Pelvic Osteotomy. HIP International, 2017, 27, 608-614.	1.7	3

Engin Eceviz

#	Article	IF	CITATIONS
19	Pedobarographic, Clinic, and Radiologic Evaluation after Surgically Treated Lisfranc Injury. Journal of Investigative Surgery, 2021, 34, 1191-1197.	1.3	3
20	Torus fracture of the distal radius associated with distal radioulnar joint instability: a case report. Journal of Pediatric Orthopaedics Part B, 2009, 18, 35-36.	0.6	2
21	Pyomyositis of tensor fascia lata: a case report. Journal of Medical Case Reports, 2008, 2, 236.	0.8	1
22	FOUR EXTREMITY FRACTURES IN A PATIENT WITH RENAL OSTEODYSTROPHY. Journal of Renal Care, 2010, 36, 21-24.	1.2	1
23	Incidence of Venous Thromboembolism After Achilles Tendon Surgery in Patients Receiving Thromboprophlaxis. Journal of the American Podiatric Medical Association, 2020, 110, Article3.	0.3	1
24	The Utılıty Of The Three-Poınt Index In The Determınatıon Of Reductıon Loss Durıng The Conservat Treatment Of Paedıatrıc Forearm Mıd-Thırd Fractures. Ulusal Travma Ve Acil Cerrahi Dergisi, 2018, 24, 474-480.	ıve 0.3	1
25	Ipsilateral femoral shaft and vertical patella fracture: a case report. Cases Journal, 2009, 2, 7210.	0.4	0
26	Traumatic Ipsilateral Multiple Open Metatarsal and Calcaneal Fractures With First Metatarsophalangeal Joint Dislocation. Foot and Ankle Specialist, 2010, 3, 129-131.	1.0	0
27	Foot Pain Frequently Associated with Vitamin D Deficiency: Bone Marrow Edema Syndrome. Medeniyet Medical Journal, 2018, , .	0.7	0