Hug Cuellar-Calabria

List of Publications by Year in descending order

Source: https://exaly.com/author-pdf/8233116/publications.pdf Version: 2024-02-01

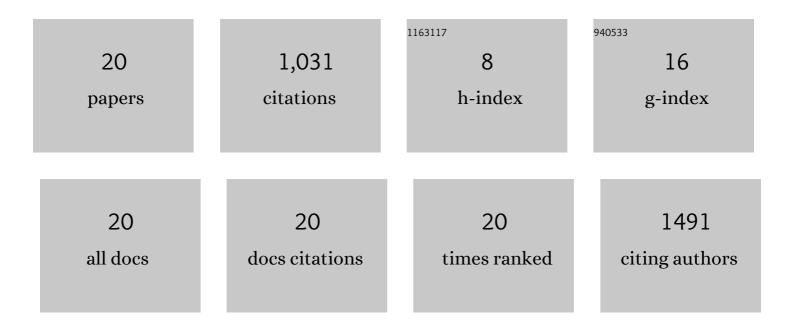

#	Article	IF	CITATIONS
1	Multimodality Imaging of Diseases of the Thoracic Aorta in Adults: From the American Society of Echocardiography and the European Association of Cardiovascular Imaging. Journal of the American Society of Echocardiography, 2015, 28, 119-182.	2.8	500
2	Improving the Diagnosis of Infective Endocarditis in Prosthetic Valves and Intracardiac Devices With ¹⁸ F-Fluordeoxyglucose Positron Emission Tomography/Computed Tomography Angiography. Circulation, 2015, 132, 1113-1126.	1.6	319
3	Morpho-metabolic post-surgical patterns of non-infected prosthetic heart valves by [18F]FDG PET/CTA: "normality―is a possible diagnosis. European Heart Journal Cardiovascular Imaging, 2020, 21, 24-33.	1.2	54
4	18 F-FDG-PET/CT angiography in the diagnosis of infective endocarditis and cardiac device infection in adult patients with congenital heart disease and prosthetic material. International Journal of Cardiology, 2017, 248, 396-402.	1.7	48
5	18 F-FDG-PET/CTA of Prosthetic CardiacÂValves and Valve-Tube Grafts. JACC: Cardiovascular Imaging, 2016, 9, 1224-1227.	5.3	44
6	False lumen rotational flow and aortic stiffness are associated with aortic growth rate in patients with chronic aortic dissection of the descending aorta: a 4D flow cardiovascular magnetic resonance study. Journal of Cardiovascular Magnetic Resonance, 2022, 24, 20.	3.3	16
7	Preprocedural imaging to guide transcoronary ethanol ablation for refractory septal ventricular tachycardia. Journal of Cardiovascular Electrophysiology, 2019, 30, 448-456.	1.7	12
8	Mosaic Bioprostheses May Mimic Infective Endocarditis by PET/CTA. JACC: Cardiovascular Imaging, 2020, 13, 2239-2244.	5.3	9
9	Differences in the Area of Proximal and Distal Entry Tears at CT Angiography Predict Long-term Clinical Outcomes in Aortic Dissection. Radiology: Cardiothoracic Imaging, 2021, 3, e210029.	2.5	9
10	The valve uptake index: improving assessment of prosthetic valve endocarditis and updating [18F]FDG PET/CT(A) imaging criteria. European Heart Journal Cardiovascular Imaging, 2022, 23, 1260-1271.	1.2	9
11	Gender differences in outcome in patients with diabetes mellitus. Journal of Nuclear Cardiology, 2022, 29, 72-82.	2.1	3
12	NOSOCOMIAL COVID-19 INFECTION IN AN LVAD PATIENT. Journal of the American College of Cardiology, 2021, 77, 3005.	2.8	3
13	Recurrent prosthetic mitral valve infective endocarditis and perivalvular abscess: first description by PET/CT angiography. European Journal of Nuclear Medicine and Molecular Imaging, 2016, 43, 1565-1565.	6.4	2
14	SPECT-CT of a Noncalcified Atherosclerotic Coronary Plaque. Revista Espanola De Cardiologia (English Ed), 2008, 61, 1103-1104.	0.6	1
15	Left main coronary artery compression by a large pulmonary artery aneurysm in the absence of pulmonary hypertension: a case report. European Heart Journal - Case Reports, 2018, 2, yty105.	0.6	1
16	Right-sided endocarditis on Contegra tube in a complex cianotic congenital heart disease. Journal of Nuclear Cardiology, 2020, 27, 1402-1404.	2.1	1
17	SPECT y TC de placa aterosclerótica coronaria no calcificada. Revista Espanola De Cardiologia, 2008, 61, 1103-1104.	1.2	0
18	Emergent Percutaneous Closure of a Free-Wall Perforation During Impella Implantation. Cardiovascular Revascularization Medicine, 2021, 28, 186-188.	0.8	0

#	Article	IF	CITATIONS
19	Long-term intense FDG uptake in a non-infected prosthetic aortic heart valve implanted 18 years ago. Journal of Nuclear Cardiology, 2023, 30, 408-410.	2.1	Ο
20	Cardiac Computed Tomography – Cardiologists and Radiologists – Together Is Better for Patients. European Cardiology Review, 2009, 5, 23.	2.2	0