## Kouichi Ohta

List of Publications by Year in descending order

Source: https://exaly.com/author-pdf/7232758/publications.pdf Version: 2024-02-01

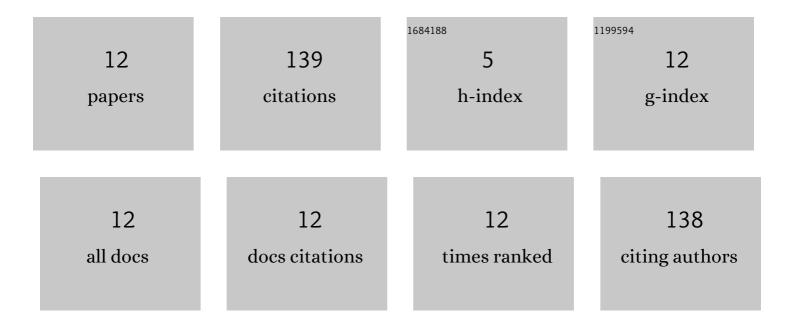

#	Article	IF	CITATIONS
1	Microperimetric determination of retinal sensitivity in areas of dissociated optic nerve fiber layer following internal limiting membrane peeling. Japanese Journal of Ophthalmology, 2010, 54, 435-440.	1.9	64
2	Retinal thickness in eyes with idiopathic macular hole after vitrectomy with internal limiting membrane peeling. Graefe's Archive for Clinical and Experimental Ophthalmology, 2013, 251, 1273-1279.	1.9	28
3	Spectral domain optical coherence tomographic findings at convalescent stage of acute zonal occult outer retinopathy. Clinical Ophthalmology, 2009, 3, 423.	1.8	18
4	Asymmetrical steepening of the foveal contour after macular hole surgery with internal limiting membrane peeling. Japanese Journal of Ophthalmology, 2016, 60, 388-394.	1.9	5
5	Displacement of fovea toward optic disk after macular hole surgery with internal limiting membrane peeling. International Medical Case Reports Journal, 2017, Volume 10, 345-348.	0.8	5
6	Comparisons of foveal thickness and slope after macular hole surgery with and without internal limiting membrane peeling. Clinical Ophthalmology, 2018, Volume 12, 503-510.	1.8	5
7	RETINAL INVOLVEMENT IN UVEITIS ASSOCIATED WITH HODGKIN DISEASE. Retinal Cases and Brief Reports, 2014, 8, 17-20.	0.6	4
8	Macular Hole Formation in Eye After Cryotherapy and Intravitreal Bevacizumab Treatment for Vasoproliferative Tumor. International Medical Case Reports Journal, 2020, Volume 13, 419-423.	0.8	3
9	Retinal Angiomatous Proliferation in an Eye with Cuticular Drusen. Case Reports in Ophthalmology, 2015, 6, 127-131.	0.7	2
10	<p>Stereopsis After Unilateral Macular Hole Surgery with Internal Limiting Membrane Peeling</p> . Clinical Ophthalmology, 2020, Volume 14, 1777-1783.	1.8	2
11	Late Dislocation of In-the-Bag Intraocular Lens in Three Patients with Multiple Chorioretinal Atrophy Associated with Sarcoidosis. International Medical Case Reports Journal, 2021, Volume 14, 95-100.	0.8	2
12	Transient Increase of Retinal Nerve Fiber Layer Thickness after Vitrectomy with ILM Peeling for Idiopathic Macular Hole. Journal of Ophthalmology, 2016, 2016, 1-6.	1.3	1