List of Publications by Year in descending order

Source: https://exaly.com/author-pdf/6948735/publications.pdf Version: 2024-02-01

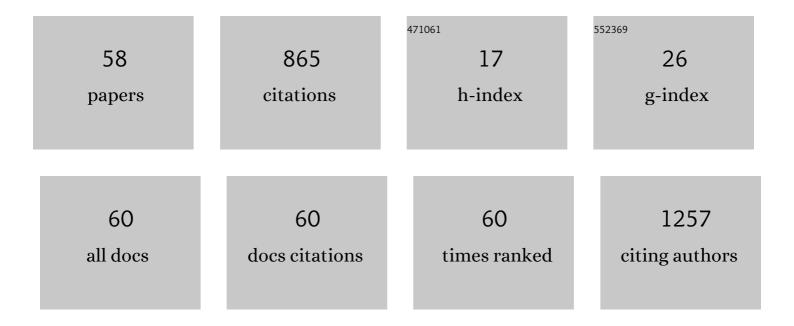

#	Article	IF	CITATIONS
1	Therapeutic strategy targeting the mTOR–HIFâ€1α–VEGF pathway in ovarian clear cell adenocarcinoma. Pathology International, 2009, 59, 19-27.	0.6	72
2	Precancerous lesions of the pancreas. Bailliere's Best Practice and Research in Clinical Gastroenterology, 2013, 27, 299-322.	1.0	62
3	Histopathology of gastrointestinal neuroendocrine neoplasms. Frontiers in Oncology, 2013, 3, 2.	1.3	45
4	A case of â€~lymphomatosis cerebri' diagnosed in an early phase and treated by whole brain radiation: case report and literature review. Journal of Neuro-Oncology, 2008, 86, 83-88.	1.4	41
5	Guidance for diagnosing autoimmune pancreatitis with biopsy tissues. Pathology International, 2020, 70, 699-711.	0.6	36
6	Perivascular epithelioid cell tumor (PEComa) of the pancreas: Immunoelectron microscopy and review of the literature. Pathology International, 2009, 59, 650-655.	0.6	31
7	Nectin expression in pancreatic adenocarcinoma: nectin-3 is associated with a poor prognosis. Surgery Today, 2015, 45, 487-494.	0.7	30
8	Ovarian nongestational choriocarcinoma mixed with various epithelial malignancies in association with endometriosis. Gynecologic Oncology, 2006, 102, 111-117.	0.6	26
9	Association of hypoxia-inducible factor-1 expression with histology in epithelial ovarian tumors: a quantitative analysis of HIF-1. Archives of Gynecology and Obstetrics, 2009, 279, 789-796.	0.8	26
10	Granulosa cell tumor with activated mTORâ€HIFâ€1αâ€VEGF pathway. Journal of Obstetrics and Gynaecology Research, 2010, 36, 448-453.	0.6	26
11	Wall-invasion pattern correlates with survival of patients with gallbladder adenocarcinoma. Anticancer Research, 2009, 29, 685-91.	0.5	24
12	Immunohistochemical expression of somatostatin type 2A receptor in neuroendocrine carcinoma of uterine cervix. Archives of Gynecology and Obstetrics, 2009, 279, 521-525.	0.8	22
13	Inflammatory myofibroblastic tumor of the ascending colon in adults manifested by positive fecal occult blood test. Gastrointestinal Endoscopy, 2010, 71, 214-216.	0.5	22
14	Stromal thrombospondin-1 expression is a prognostic indicator and a new marker of invasiveness in intraductal papillary-mucinous neoplasm of the pancreas. Biomedical Research, 2010, 31, 13-19.	0.3	21
15	Positive Intraoperative Peritoneal Lavage Cytology is a Negative Prognostic Factor in Pancreatic Ductal Adenocarcinoma: A Retrospective Single-Center Study. Frontiers in Oncology, 2015, 5, 182.	1.3	19
16	Nectin-1 expression in cancer-associated fibroblasts is a predictor of poor prognosis for pancreatic ductal adenocarcinoma. Surgery Today, 2018, 48, 510-516.	0.7	19
17	Clear Cell Adenocarcinoma Arising From Adenomyosis. International Journal of Gynecological Pathology, 2009, 28, 262-266.	0.9	18
18	Intratumoral heterogeneity of <scp>HER</scp> 2 protein and amplification of <i><scp>HER</scp>2</i> gene in salivary duct carcinoma. Pathology International, 2014, 64, 453-459.	0.6	18

#	Article	IF	CITATIONS
19	Sex differences in immunohistochemical expression and capillary density in pancreatic solid pseudopapillary neoplasm. Annals of Diagnostic Pathology, 2015, 19, 45-49.	0.6	17
20	Nonfunctioning pancreatic endocrine tumor with extension into the main pancreatic duct: Report of a case. Surgery Today, 2011, 41, 737-740.	0.7	15
21	Leiomyosarcoma of the pancreas: Report of a case. Surgery Today, 2011, 41, 1556-1561.	0.7	15
22	Clinical significance of wall invasion pattern of subserosa-invasive gallbladder carcinoma. Oncology Reports, 2012, 28, 1531-1536.	1.2	15
23	The distance of tumor spread in the main pancreatic duct of an intraductal papillaryâ€mucinous neoplasm: where to resect and how to predict it. Journal of Hepato-Biliary-Pancreatic Sciences, 2010, 17, 516-522.	1.4	14
24	Combined primary hepatic neuroendocrine carcinoma and hepatocellular carcinoma: case report and literature review. World Journal of Surgical Oncology, 2021, 19, 78.	0.8	14
25	An Up-to-Date Anti-Cancer Treatment Strategy Focusing on HIF-1.ALPHA. Suppression: Its Application for Refractory Ovarian Cancer. Acta Histochemica Et Cytochemica, 2007, 40, 139-142.	0.8	13
26	Cytological features of the cystic fluid of pancreatic schwannoma with cystic degeneration. A case report. JOP: Journal of the Pancreas, 2008, 9, 203-8.	1.5	13
27	Alterations in Mucin Expression in Ovarian Mucinous Tumors: Immunohistochemical Analysis of MUC2, MUC5AC, MUC6, and CD10 Expression. Acta Histochemica Et Cytochemica, 2008, 41, 15-21.	0.8	12
28	Stromal laminin-5Î ³ 2 chain expression is associated with the wall-invasion pattern of gallbladder adenocarcinoma. Biomedical Research, 2009, 30, 53-62.	0.3	12
29	Huge Ameloblastoma Associated With Hypercalcemia, Leukocytosis, and Elevated Tumor Markers via Production of Parathyroid Hormone–Related Protein and Granulocyte Colony-Stimulating Factor. Journal of Oral and Maxillofacial Surgery, 2012, 70, 1380-1385.	0.5	11
30	Epidermoid cysts are a characteristic feature of intrapancreatic but not of extrapancreatic accessory spleens. Virchows Archiv Fur Pathologische Anatomie Und Physiologie Und Fur Klinische Medizin, 2017, 471, 91-98.	1.4	11
31	Carcinosarcoma of the Ampulla of Vater. Journal of Clinical Gastroenterology, 2008, 42, 864-865.	1.1	10
32	A Case of Pancreatic Intraepithelial Neoplasia That Was Difficult to Diagnose Preoperatively. Case Reports in Oncology, 2015, 8, 30-36.	0.3	10
33	Molecular alterations in sporadic pancreatic neuroendocrine microadenomas. Pancreatology, 2016, 16, 411-415.	0.5	10
34	A case study of a collision tumor composed of cancers of the bile duct and pancreas. Surgical Case Reports, 2015, 1, 40.	0.2	9
35	Synchronous pancreatic solid pseudopapillary neoplasm and intraductal papillary mucinous neoplasm. World Journal of Gastroenterology, 2013, 19, 3358.	1.4	9
36	An annular pancreas associated with carcinoma of the papilla of Vater: report of a case. Surgery Today, 2012, 42, 497-501.	0.7	8

#	Article	IF	CITATIONS
37	Clinicopathological significance of Necl-4 expression in pancreatic ductal adenocarcinoma. Journal of Clinical Pathology, 2017, 70, 619-624.	1.0	8
38	Loss of nectinâ€3 expression as a marker of tumor aggressiveness in pancreatic neuroendocrine tumor. Pathology International, 2020, 70, 84-91.	0.6	8
39	Small serotonin-positive pancreatic endocrine tumors caused obstruction of the main pancreatic duct. World Journal of Gastroenterology, 2012, 18, 6669.	1.4	8
40	Do Solid Pseudopapillary Neoplasms Shrink After Menopause?. Pancreas, 2015, 44, 998-999.	0.5	7
41	Concordance of the histological diagnosis of type 1 autoimmune pancreatitis and its distinction from pancreatic ductal adenocarcinoma with endoscopic ultrasound-guided fine needle biopsy specimens: an interobserver agreement study. Virchows Archiv Fur Pathologische Anatomie Und Physiologie Und Fur Klinische Medizin, 2022, 480, 565-575.	1.4	7
42	A case of pancreatic solid-pseudopapillary neoplasm with marked ossification. Clinical Journal of Gastroenterology, 2011, 4, 112-117.	0.4	5
43	Bile duct carcinoma associated with congenital biliary dilatation in a 16-year-old female: a case report and literature review. Surgical Case Reports, 2016, 2, 5.	0.2	4
44	Low expression of DDX5 is associated with poor prognosis in patients with pancreatic ductal adenocarcinoma. Journal of Clinical Pathology, 2021, 74, 741-745.	1.0	4
45	Cancerâ€associated fibroblasts are a useful cytological finding for diagnosing pancreatic ductal adenocarcinoma. Cytopathology, 2020, 31, 310-314.	0.4	4
46	Recognition and pathological features of periampullary region adenocarcinoma with an indeterminable origin. Cancer Medicine, 2021, 10, 3499-3510.	1.3	4
47	Background features in the cytology of pancreatic neoplasms. DEN Open, 2022, 2, .	0.5	4
48	A case of oncocytic carcinoma of the endometrium. Archives of Gynecology and Obstetrics, 2009, 279, 733-738.	0.8	3
49	An Intraductal Papillary Neoplasm of the Bile Duct at the Duodenal Papilla. Case Reports in Oncology, 2014, 7, 417-421.	0.3	3
50	A Serous Cystic Neoplasm of the Pancreas Coexisting with High-Grade Pancreatic Intraepithelial Neoplasia Mimicking an Intraepithelial Papillary Mucinous Neoplasm: A Case Report. Case Reports in Oncology, 2017, 10, 143-150.	0.3	3
51	Hyalinized stroma is a characteristic feature of pancreatic intraductal oncocytic papillary neoplasm: An immunohistochemical study. Annals of Diagnostic Pathology, 2020, 49, 151639.	0.6	3
52	Regression of Lung Squamous Cell Carcinoma after the Withdrawal of Cyclosporin A Combined with Pirfenidone Treatment in a Patient with Idiopathic Pulmonary Fibrosis. Internal Medicine, 2021, 60, 617-621.	0.3	3
53	First case of primary phyllodes tumor of the pancreas: case report and findings of immunohistochemical and ultrastructural studies. Virchows Archiv Fur Pathologische Anatomie Und Physiologie Und Fur Klinische Medizin, 2010, 456, 587-593.	1.4	2
54	Bone morphogenetic proteinâ€2 expression in an intraductal papillary mucinous neoplasm with marked ossification: A case report. Pathology International, 2016, 66, 343-347.	0.6	2

#	Article	IF	CITATIONS
55	Histological and immunohistochemical analyses of splenic epidermoid cysts. Annals of Diagnostic Pathology, 2019, 41, 51-56.	0.6	2
56	The significance of tyrosine kinase receptor B and brain-derived neurotrophic factor expression in salivary duct carcinoma. Annals of Diagnostic Pathology, 2021, 50, 151673.	0.6	2
57	Pancreatobiliary type IPMN ; A Clinicopathological Analysis of 7 Patients. Japanese Journal of Gastroenterological Surgery, 2011, 44, 219-223.	0.0	2
58	A Case of a Giant Growing Serous Cystic Neoplasm of the Pancreas. Case Reports in Oncology, 2014, 7, 47-51.	0.3	1