## Koichi Nakagawa

List of Publications by Year in descending order

Source: https://exaly.com/author-pdf/6658601/publications.pdf Version: 2024-02-01

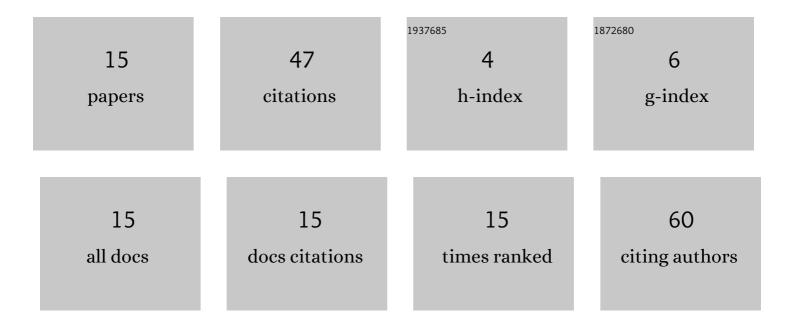

KOICHI NAKACAMA

#	Article	IF	CITATIONS
1	Sweat-gland carcinoma with neuroendocrine differentiation (SCAND): a clinicopathologic study of 13 cases with genetic analysis. Modern Pathology, 2022, 35, 33-43.	5.5	10
2	Case of ichthyosis with confetti caused by <scp><i>KRT10</i></scp> mutation, complicated with multiple malignant melanomas. Journal of Dermatology, 2022, 49, .	1.2	1
3	Diltiazemâ€associated photodistributed hyperpigmentation with abundant immature melanosome leakage into the dermis. Journal of Dermatology, 2021, 48, e390-e392.	1.2	2
4	Case of infective endocarditis caused by implanted artificial hair pyoderma. Journal of Dermatology, 2019, 46, e35-e36.	1.2	1
5	Case of lowâ€grade neuroendocrine carcinoma of the skin presenting metastases to lymph nodes and peritoneum. Journal of Dermatology, 2019, 46, 720-723.	1.2	7
6	Three cases of herpetic folliculitis causes by varicellaâ€zoster virus: Immunohistochemical analysis. Journal of Dermatology, 2017, 44, 1333-1334.	1.2	1
7	Melanoacanthoma on the genital region of a young woman. Journal of Dermatology, 2017, 44, 729-730.	1.2	1
8	Sonographic features of steatocystoma simplex on the abdomen. Journal of Dermatology, 2016, 43, 1111-1112.	1.2	4
9	Spitz nevus on the palm with crista transverse dots/dotted lines revealed by dermoscopic examination. Journal of Dermatology, 2015, 42, 649-650.	1.2	2
10	Case of pigmented eccrine poroma macroscopically simulated a malignant neoplasm with uptake of <sup>18</sup> Fâ€fluorodeoxyglucose on positron emission tomography/computed tomography. Journal of Dermatology, 2015, 42, 926-927.	1.2	1
11	Unusual case of phakomatosis pigmentovascularis in a Japanese female infant associated with three phakomatoses: Portâ€wine stain, dermal melanocytosis and cutis marmorata telangiectatica congenita. Journal of Dermatology, 2015, 42, 1006-1007.	1.2	4
12	Case of trichomycosis axillaris caused byCorynebacterium propinquum. Journal of Dermatology, 2014, 41, 467-469.	1.2	9
13	Plaque type herpetic folliculitis involving the eccrine gland: Immunohistochemical analysis. Journal of Dermatology, 2014, 41, 652-653.	1.2	4
14	Case of malignant melanoma with a clinically obvious bulla in a Japanese patient. Journal of Dermatology, 2014, 41, 1124-1126.	1.2	0
15	Development of terminal hairs following the treatment of pigmented nevus with vellus hairs by Q-switched alexandrite laser. Journal of Dermatology, 2014, 41, 1115-1116.	1.2	0