Thomas E Hartman

List of Publications by Year in descending order

Source: https://exaly.com/author-pdf/6155722/publications.pdf Version: 2024-02-01

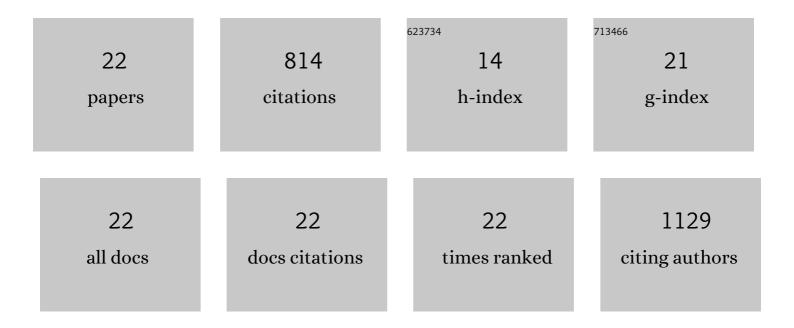

#	Article	IF	CITATIONS
1	Clinical, radiologic, and pathologic features and outcomes of pulmonary transthyretin amyloidosis. Respiratory Medicine, 2022, 194, 106761.	2.9	4
2	Presenting Clinicoradiologic Features, Causes, and Clinical Course of Exogenous Lipoid Pneumonia in Adults. Chest, 2021, 160, 624-632.	0.8	9
3	Managing Incidental Findings on Thoracic CT: Lung Findings. A White Paper of the ACR Incidental Findings Committee. Journal of the American College of Radiology, 2021, 18, 1267-1279.	1.8	18
4	Clinico-radiologic Features of Lung Disease Associated With Aspiration Identified on Lung Biopsy. Chest, 2019, 156, 1160-1166.	0.8	8
5	Correlation of pulmonary function and usual interstitial pneumonia computed tomography patterns in idiopathic pulmonary fibrosis. Respiratory Medicine, 2017, 129, 152-157.	2.9	15
6	Addition of the Fleischner Society Guidelines to Chest CT Examination Interpretive Reports Improves Adherence to Recommended Follow-up Care for Incidental Pulmonary Nodules. Academic Radiology, 2017, 24, 337-344.	2.5	44
7	Pulmonary fibrosis in dyskeratosis congenita: report of 2 cases. Human Pathology, 2015, 46, 147-152.	2.0	10
8	Idiopathic Pulmonary Fibrosis: Evolving Concepts. Mayo Clinic Proceedings, 2014, 89, 1130-1142.	3.0	117
9	Radiologic and Clinical Bronchiectasis Associated with Autosomal Dominant Polycystic Kidney Disease. PLoS ONE, 2014, 9, e93674.	2.5	24
10	Clinical Features and Outcomes in Combined Pulmonary Fibrosis and Emphysema in Idiopathic Pulmonary Fibrosis. Chest, 2013, 144, 234-240.	0.8	239
11	Frequency of Undiagnosed Cystic Lung Disease in Patients With Sporadic Renal Angiomyolipomas. Chest, 2012, 141, 163-168.	0.8	29
12	5-Year Lung Cancer Screening Experience. Chest, 2009, 136, 1586-1595.	0.8	81
13	Abnormal Fluorodeoxyglucose PET in Pulmonary Langerhans Cell Histiocytosis. Chest, 2009, 135, 1542-1549.	0.8	55
14	CT Findings of Granulomatous Pneumonitis Secondary toMycobacterium avium-intracellulareInhalation: "Hot Tub Lung― American Journal of Roentgenology, 2007, 188, 1050-1053.	2.2	42
15	CT screening for lung cancer. Seminars in Roentgenology, 2005, 40, 193-196.	0.6	5
16	Radiologic Evaluation of the Solitary Pulmonary Nodule. Radiologic Clinics of North America, 2005, 43, 459-465.	1.8	23
17	Lung cancer screening with low-dose computed tomography. Seminars in Roentgenology, 2003, 38, 34-38.	0.6	6
18	The HRCT Features of Extrinsic Allergic Alveolitis. Seminars in Respiratory and Critical Care Medicine, 2003, 24, 419-426.	2.1	35

2

THOMAS E HARTMAN

#	Article	IF	CITATIONS
19	Radiologic evaluation of the solitary pulmonary nodule. Seminars in Thoracic and Cardiovascular Surgery, 2002, 14, 261-267.	0.6	15
20	Initial experience with soft-copy display of computed radiography images on three picture archive and communication systems. Journal of Digital Imaging, 1997, 10, 47-50.	2.9	2
21	Evaluation of irreversible compression of digitized posterior-anterior chest radiographs. Journal of Digital Imaging, 1997, 10, 97-102.	2.9	33
22	Screening for Lung Cancer. , 0, , 46-56.		0