## Se Hwan Kwon

List of Publications by Year in descending order

Source: https://exaly.com/author-pdf/6117454/publications.pdf Version: 2024-02-01

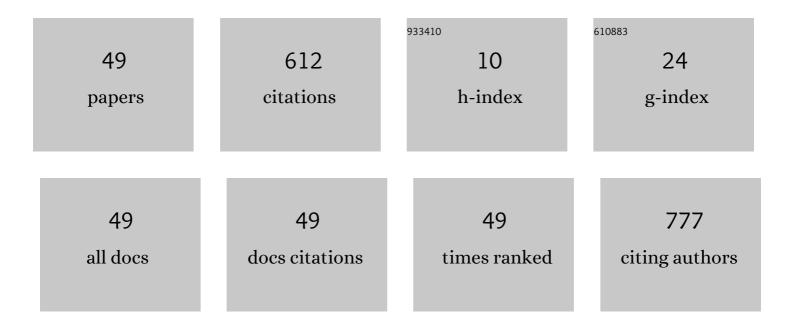

#	Article	IF	CITATIONS
1	Interventional treatment of a huge hepatic artery aneurysm as an unusual cause of upper gastrointestinal bleeding. International Journal of Gastrointestinal Intervention, 2020, 9, 24-26.	0.3	Ο
2	Basic Arterial Anatomy and Interpretation of CT Angiography for Intra-Abdominal or Gastrointestinal Bleeding: Correlation with Conventional Angiographic Findings for Beginners. Journal of the Korean Society of Radiology, 2020, 81, 119.	0.2	0
3	Incidental adult polysplenia with situs inversus, interrupted inferior vena cava with azygos continuation, patent ductus arteriosus, and aortic branches variations: a case report. Journal of Thoracic Disease, 2018, 10, E138-E141.	1.4	4
4	Clinical Findings and Interventional Treatment of Gastrointestinal Fistulae: Pictorial Essay. Journal of the Korean Society of Radiology, 2018, 78, 49.	0.2	0
5	Radiologic Placement of Uncovered Stents for the Treatment of Malignant Colonic Obstruction Proximal to the Descending Colon. CardioVascular and Interventional Radiology, 2017, 40, 99-105.	2.0	7
6	Endoscopic Vacuum-Assisted Closure (E-VAC) Treatment in a Patient with Delayed Anastomotic Perforation following a Perforated Gastric Conduit Repair after an Ivor-Lewis Esophagectomy. Annals of Thoracic and Cardiovascular Surgery, 2016, 22, 363-366.	0.8	9
7	Prophylactic Placement of an Inferior Vena Cava Filter During Aspiration Thrombectomy for Acute Deep Venous Thrombosis of the Lower Extremity. Vascular and Endovascular Surgery, 2016, 50, 270-276.	0.7	10
8	Stenting as a Bridge to Surgery for Obstructive Colon Cancer: Does It Have Surgical Merit or Oncologic Demerit?. Annals of Surgical Oncology, 2016, 23, 842-848.	1.5	27
9	Percutaneous Transhepatic Embolization of a Bronchobiliary Fistula Developing Secondary to a Biloma After Conventional Transarterial Chemoembolization in a Patient with Hepatocellular Carcinoma. CardioVascular and Interventional Radiology, 2016, 39, 628-631.	2.0	9
10	Aortic arch calcification on chest X-ray combined with coronary calcium score show additional benefit for diagnosis and outcome in patients with angina. Journal of Geriatric Cardiology, 2016, 13, 218-25.	0.2	10
11	Interrupted Inferior Vena Cava with Hemiazygos Continuation in an Adult with a Persistent Left Superior Vena Cava and Left Single Coronary Artery: A Case Report. Journal of the Korean Society of Radiology, 2016, 74, 394.	0.2	3
12	Communication between the Right and Circumflex Coronary Arteries Discovered Incidentally by Multidetector Computed Tomography. Journal of the Korean Society of Radiology, 2016, 75, 214.	0.2	1
13	Retrieval Technique of a Migrated Guide Wire. Journal of Vascular Access, 2015, 16, e11-e12.	0.9	1
14	Complications related to medical devices of the abdomen and pelvis: pictorial essay. Japanese Journal of Radiology, 2015, 33, 177-186.	2.4	0
15	Cystic Adventitial Disease of the Common Femoral Artery at a Previous Surgical Dissection Site. Annals of Vascular Surgery, 2015, 29, 365.e1-365.e3.	0.9	4
16	Successful Transumbilical Retrieval of a Broken Umbilical Venous Catheter in a 1-day-old New Born Baby. CardioVascular and Interventional Radiology, 2015, 38, 484-487.	2.0	3
17	Is It the Arc of Riolan or Meandering Mesenteric Artery?. Journal of Endovascular Therapy, 2015, 22, 825-826.	1.5	5
18	A large vertebral artery pseudoaneurysm due to percutaneous internal jugular vein cannulation. Intensive Care Medicine, 2014, 40, 1934-1934.	8.2	1

SE HWAN KWON

#	Article	IF	CITATIONS
19	Fluoroscopic Guide Wire Manipulation of Malfunctioning Peritoneal Dialysis Catheters Initially Placed by Interventional Radiologists. Journal of Vascular and Interventional Radiology, 2014, 25, 904-910.	0.5	16
20	Perforation in colorectal stenting: a meta-analysis and a search for risk factors. Gastrointestinal Endoscopy, 2014, 79, 970-982.e7.	1.0	151
21	Funtional significance of the intermediate lesion in a single coronary artery assessed by fractional flow reserve. Korean Journal of Internal Medicine, 2014, 29, 822.	1.7	1
22	Prospective Study of Transcatheter Arterial Chemoembolization for Unresectable Hepatocellular Carcinoma: An Asian Cooperative Study between Japan and Korea. Journal of Vascular and Interventional Radiology, 2013, 24, 490-500.	0.5	73
23	Percutaneous Placement of Self-Expandable Metallic Stents in Patients with Obstructive Jaundice Secondary to Metastatic Gastric Cancer after Gastrectomy. Korean Journal of Radiology, 2013, 14, 789.	3.4	7
24	Acute regional myocarditis with normal ventricular wall motion diagnosed by two-dimensional speckle tracking imaging. Korean Journal of Internal Medicine, 2013, 28, 732.	1.7	11
25	Congenital Anomalies of the Coronary Sinus: A Pictorial Essay. Journal of the Korean Society of Radiology, 2013, 69, 29.	0.2	0
26	Quadricuspid pulmonary valve in an adult patient: Discovered incidentally upon multidetector-row computed tomography. Archives of Cardiovascular Diseases, 2012, 105, 537-539.	1.6	1
27	Partially unroofed coronary sinus found incidentally in adult patient. Archives of Cardiovascular Diseases, 2011, 104, 202-203.	1.6	1
28	Incidentally found double-orifice mitral valve in an elderly patient. Archives of Cardiovascular Diseases, 2011, 104, 552-553.	1.6	3
29	Incidentally Found Situs Inversus Totalis With Congenitally Corrected Transposition of the Great Arteries in a 75-year-old Woman. Journal of Thoracic Imaging, 2011, 26, W137-W139.	1.5	0
30	Mobile Aortic Valve Vegetation in a Patient With Infective Endocarditis Due to Enterococcus: ECG-gated 64-Slice MDCT Findings. Clinical Cardiology, 2010, 33, E19-E19.	1.8	0
31	Polysplenia and Interrupted Inferior Vena Cava With Azygos Continuation: 64-Slice Multidetector Row Computed Tomography Findings. Pediatric Cardiology, 2010, 31, 927-928.	1.3	0
32	Abdominal Aortic Aneurysm Rupture With Vertebral Erosion Presenting With Severe Refractory Back Pain in Behçet's Disease. Annals of Vascular Surgery, 2010, 24, 254.e17-254.e19.	0.9	6
33	Congenitally corrected transposition of the great arteries in a 59-year-old man: ECG-gated 64-slice MDCT findings. International Journal of Cardiology, 2010, 144, e28-e30.	1.7	4
34	Radiologic Placement of Uncovered Stents for the Treatment of Malignant Colorectal Obstruction. Journal of Vascular and Interventional Radiology, 2010, 21, 1244-1249.	0.5	21
35	Multiple Giant Coronary Artery Aneurysms Due to Kawasaki Disease: Electrocardiogram-Gated 64-Slice Multidetector Row Computed Tomography Findings. Pediatric Cardiology, 2009, 30, 89-90.	1.3	3
36	Anomalous Origin of the Right Pulmonary Artery from the Ascending Aorta: 64-Slice MDCT Findings. Pediatric Cardiology, 2009, 30, 208-209.	1.3	2

SE HWAN KWON

#	Article	IF	CITATIONS
37	Persistent left superior vena cava. Pediatric Radiology, 2009, 39, 632-632.	2.0	1
38	Incidentally Found Right Pulmonary Aplasia in an Adult Patient. Journal of Thoracic Imaging, 2009, 24, 56-58.	1.5	4
39	Endovascular Repair of a Spontaneous Right Common Iliac Artery—Inferior Vena Cava Fistula Due to Infrarenal Aortoiliac Aneurysm. Vascular and Endovascular Surgery, 2008, 42, 279-283.	0.7	6
40	Interventional Management of Gastrointestinal Fistulas. Korean Journal of Radiology, 2008, 9, 541.	3.4	32
41	Transcatheter Ovarian Vein Embolization Using Coils for the Treatment of Pelvic Congestion Syndrome. CardioVascular and Interventional Radiology, 2007, 30, 655-661.	2.0	90
42	Efficacy of Single-Session Percutaneous Drainage and 50% Acetic Acid Sclerotherapy for Treatment of Simple Renal Cysts. CardioVascular and Interventional Radiology, 2007, 30, 1227-1233.	2.0	13
43	Primary Stent Placement for Chronic Spontaneous Infrarenal Abdominal Aortic Dissection: A Case Report. Journal of the Korean Radiological Society, 2007, 56, 321.	0.0	Ο
44	Efficacy of a Paclitaxel-Eluting Nitinol Stent on the Inhibition of Pseudointimal Hyperplasia in a Transjugular Intrahepatic Portosystemic Shunt: An Experimental Study in a Swine Model. Journal of the Korean Radiological Society, 2007, 56, 225.	0.0	0
45	Successful Interventional Treatment of a Spontaneous Right Common Iliac Artery Dissection Extending Retrogradely into the Left External Iliac Artery. Journal of Vascular and Interventional Radiology, 2006, 17, 717-721.	0.5	4
46	MR Arthrography in the Differential Diagnosis of Type II Superior Labral Anteroposterior Lesion and Sublabral Recess. American Journal of Roentgenology, 2006, 187, 887-893.	2.2	68
47	The Feasibility of CT-Guided Percutaneous Ethanol Injection Therapy for Hepatic Tumors. Journal of the Korean Radiological Society, 2001, 44, 193.	0.0	0
48	Primary Sclerosing Cholangitis in Patients with Ulcerative Colitis: Two Case Reports. Journal of the Korean Radiological Society, 1999, 40, 299.	0.0	0
49	Successful Interventional Management of Common Carotid Artery Rupture during Recurrent Parathyroid Cancer Surgery: A Case Report. Journal of the Korean Society of Radiology, 0, 83, .	0.2	0