## John Yiannikas

List of Publications by Year in descending order

Source: https://exaly.com/author-pdf/588910/publications.pdf Version: 2024-02-01

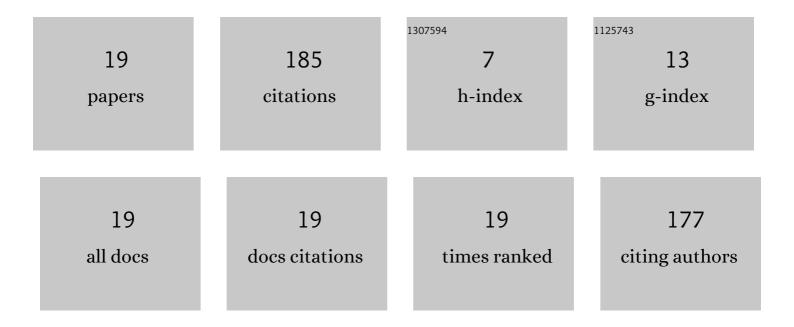

ΙΟΗΝ ΥΙΛΝΝΙΚΛΟ

#	Article	IF	CITATIONS
1	Cardiac manifestations of IgG4 related disease; a case series. European Heart Journal - Case Reports, 2022, 6, ytac153.	0.6	8
2	Haemoptysis: just another case of endocarditis? A case report. European Heart Journal - Case Reports, 2021, 5, ytab226.	0.6	0
3	Case report: A patient with transient sigmoid septum in takotsubo syndrome with left ventricular outflow tract obstruction. Journal of Cardiology Cases, 2021, 24, 272-275.	0.5	1
4	Incidentally identified coronary artery calcium on non-contrast CT scan of the chest predicts major adverse cardiac events among hospital inpatients. Open Heart, 2021, 8, e001695.	2.3	10
5	Feeding Induces Left Atrial Compression and Impedes Cardiac Filling in Patients With Large Hiatal Hernia. Journal of the American Society of Echocardiography, 2019, 32, 375-384.	2.8	0
6	Massive Right Heart Thrombus Causing Complete Cardiac Obstruction Relieved by Thrombolysis: A Case Report. European Journal of Case Reports in Internal Medicine, 2019, 7, 001644.	0.4	0
7	Left atrial compression and right ventricular outflow tract diameter on echocardiography are independently associated with exercise capacity in patients with large hiatal hernia. Echocardiography, 2018, 35, 592-602.	0.9	4
8	Posterior cardiac compression from a large hiatal hernia—A novel cause of ventricular tachycardia. HeartRhythm Case Reports, 2018, 4, 362-366.	0.4	10
9	Aspirin hypersensitivity in patients with coronary artery disease: linking pathophysiology to clinical practice. American Heart Journal, 2018, 203, 74-81.	2.7	2
10	Changes in lung volumes and gas trapping in patients with large hiatal hernia. Clinical Respiratory Journal, 2017, 11, 139-150.	1.6	15
11	Valsalva maneuver exacerbates left atrial compression in patients with large hiatal hernia. Echocardiography, 2017, 34, 1305-1314.	0.9	3
12	Fixed left ventricular outflow tract obstruction mimicking hypertrophic obstructive cardiomyopathy: pitfalls in diagnosis. Echocardiography, 2016, 33, 1753-1761.	0.9	5
13	Scombroid fish poisoning illness and coronary artery vasospasm. Australasian Medical Journal, 2015, 8, 96-99.	0.1	11
14	Postprandial left atrial filling is impaired in patients with large hiatal hernia and improves following surgical repair. International Journal of Cardiology, 2015, 182, 291-293.	1.7	8
15	Exertional fat embolism after hip joint replacement: a case report. Journal of Medical Case Reports, 2014, 8, 426.	0.8	2
16	Modulation of phasic left atrial function and left ventricular filling in patients with extrinsic left atrial compression by hiatal hernia. International Journal of Cardiology, 2014, 176, 1176-1178.	1.7	6
17	Isolated hypertrophy of the basal ventricular septum: Characteristics of patients with and without outflow tract obstruction. International Journal of Cardiology, 2014, 173, 487-493.	1.7	30
18	The Left Main Complication of the Bentall's Procedure. Cardiology Research, 2013, 4, 199-202.	1.1	3

#	Article	IF	CITATIONS
19	Left Atrial Compression and the Mechanism of Exercise Impairment in Patients With a Large Hiatal Hernia. Journal of the American College of Cardiology, 2011, 58, 1624-1634.	2.8	67