Alemayehu M Gezmu

List of Publications by Year in descending order

Source: https://exaly.com/author-pdf/5580704/publications.pdf

Version: 2024-02-01

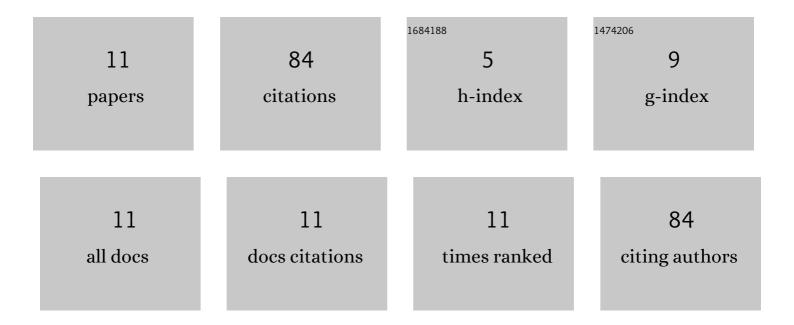

#	Article	IF	CITATIONS
1	Characterizing the bioburden of ESBL-producing organisms in a neonatal unit using chromogenic culture media: a feasible and efficient environmental sampling method. Antimicrobial Resistance and Infection Control, 2022, 11, 14.	4.1	9
2	Optimising the management of childhood acute diarrhoeal disease using a rapid test-and- treat strategy and/or <i>Lactobacillus reuteri</i> DSM 17938: a multicentre, randomised, controlled, factorial trial in Botswana. BMJ Global Health, 2022, 7, e007826.	4.7	6
3	Laboratory-confirmed bloodstream infections in two large neonatal units in sub-Saharan Africa. International Journal of Infectious Diseases, 2021, 103, 201-207.	3.3	12
4	Prevalence and Factors Associated with Microalbuminuria in Pediatric Patients with Type 1 Diabetes Mellitus at a Large Tertiary-Level Hospital in Botswana. Diabetes, Metabolic Syndrome and Obesity: Targets and Therapy, 2021, Volume 14, 4415-4422.	2.4	5
5	Radiation protection knowledge and practices in interventional cardiologists practicing in Africa: a cross sectional survey. Journal of Radiological Protection, 2020, 40, 311-318.	1.1	3
6	<p>Pediatric Spectrum of Allergic Diseases and Asthma in a Tertiary Level Hospital in Botswana: an Exploratory Retrospective Cross-Sectional Study</p> . Journal of Asthma and Allergy, 2020, Volume 13, 213-223.	3.4	4
7	<p>Incidence of Retinopathy of Prematurity in Botswana: A Prospective Observational Study</p> . Clinical Ophthalmology, 2020, Volume 14, 2417-2425.	1.8	5
8	Hydranencephaly in a Neonate: A Literature Review. Neurology India, 2020, 68, 199.	0.4	4
9	Sight threatening vitreous haemorrhage and retinal detachment in a patient with sickle cell disease. Pan African Medical Journal, 2020, 35, 1.	0.8	26
10	Presenting signs of retinoblastoma at a tertiary level teaching hospital in Ethiopia. Pan African Medical Journal, 2017, 28, 66.	0.8	10
11	A rare case of thymic hyperplasia in a 6-month-old hiv-exposed infant with signs of airway compression. African Journal of Medical and Health Sciences, 2017, 16, 120	0.3	0