Atsushi Tokuriki

List of Publications by Year in descending order

Source: https://exaly.com/author-pdf/5167008/publications.pdf Version: 2024-02-01

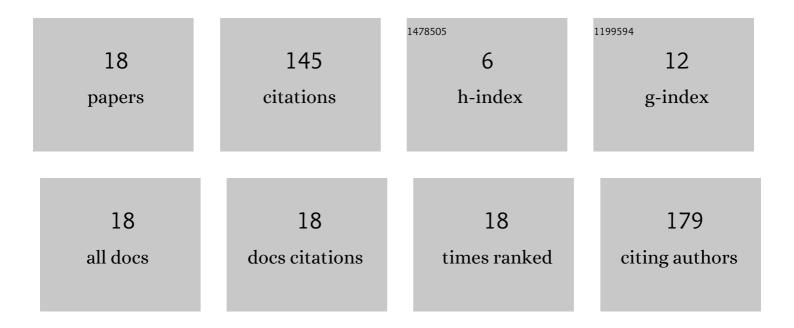

#	Article	IF	CITATIONS
1	Dominant expression of CXCR3 is associated with induced expression of IP-10 at hapten-challenged sites of murine contact hypersensitivity: a possible role for interferon-γ-producing CD8+ T cells in IP-10 expression. Journal of Dermatological Science, 2002, 28, 234-241.	1.9	34
2	Primary cutaneous signet ring cell carcinoma expressing cytokeratin 20 immunoreactivity. Journal of the American Academy of Dermatology, 2006, 54, 532-536.	1.2	32
3	Certolizumab pegol, a pegylated antiâ€TNFâ€Î± antagonist, caused de novo <i>â€</i> onset palmoplantar pustulosis followed by generalized pustular psoriasis in a patient with rheumatoid arthritis. Journal of Dermatology, 2017, 44, 723-724.	1.2	17
4	<scp>CD</scp> 34â€positive infantile myofibromatosis: Case report and review of hemangiopericytomaâ€like pattern tumors. Journal of Dermatology, 2016, 43, 1088-1091.	1.2	14
5	Homeostatic Function of Dermokine in the Skin Barrier and Inflammation. Journal of Investigative Dermatology, 2020, 140, 838-849.e9.	0.7	10
6	Spindle cell squamous cell carcinoma not expressing stratified but simple epithelial cytokeratin: Efficacy of simple epithelial cytokeratin immunoreactivity. Journal of Dermatology, 2012, 39, 72-75.	1.2	7
7	A Case of Lymphomatoid Papulosis with Extensive Limb Disease Followed by Extracutaneous Involvement and Acquired Ichthyosis. Acta Dermato-Venereologica, 2012, 92, 278-279.	1.3	6
8	Superficial sebaceous carcinoma on the areola clinically mimicking mammary <scp>P</scp> aget's disease. Journal of Dermatology, 2013, 40, 145-147.	1.2	5
9	Multiple subcutaneous cholesterol granulomas arising in eruptive vellus hair cysts: A case report and published work review of 11 cases. Journal of Dermatology, 2017, 44, 481-482.	1.2	5
10	Erythema induratum of Bazin which occurred after tumor necrosis factor antagonist therapy. Journal of Dermatology, 2017, 44, e87-e88.	1.2	5
11	Acral junctional nevus with prominent pagetoid spread. Journal of Dermatology, 2012, 39, 1032-1034.	1.2	4
12	Dual role for Id2 in chemical carcinogen-induced skin tumorigenesis. Carcinogenesis, 2009, 30, 1645-1650.	2.8	3
13	Electron-microscopy of Cherry Haemangioma in the Early Diagnosis of Fabry Disease. Acta Dermato-Venereologica, 2013, 93, 471-472.	1.3	2
14	Effectiveness of IVIG and balloon dilation combination therapy for refractory dysphagia in anti-TIF1-γ antibody-positive dermatomyositis. Modern Rheumatology Case Reports, 2018, 2, 49-53.	0.7	1
15	CAM5.2 immunoreactivity: Reply. Journal of Dermatology, 2012, 39, 1111-1111.	1.2	0
16	A Case with Cryoglobulin-positive Chronic Hepatitis C and Erythematosus-like Eruptions Nishinihon Journal of Dermatology, 2002, 64, 419-422.	0.0	0
17	Sebaceous carcinoma of the eyelid in two elderly patients successfully treated with radiation. Skin Cancer, 2015, 30, 193-197.	0.0	0
18	A case of squamous cell carcinoma, possibly arising from seborrheic keratosis. Skin Cancer, 2017, 31, 272-275	0.0	0