## Sari Saleh Al-Suhibani

List of Publications by Year in descending order

Source: https://exaly.com/author-pdf/4540936/publications.pdf Version: 2024-02-01

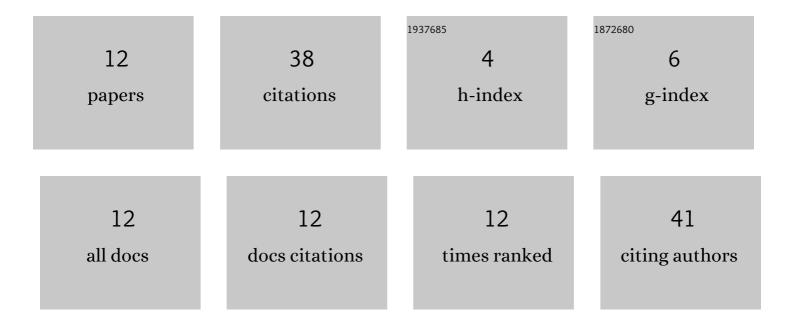

#	Article	IF	CITATIONS
1	A ruptured posterior communicating artery aneurysm presenting as tentorial and spinal isolated subdural hemorrhage: a case report and literature review. BMC Neurology, 2020, 20, 102.	1.8	8
2	Neuroschistosomiasis mimicking lower back pain: case report of a rare differential diagnosis in a pediatric patient. Patient Safety in Surgery, 2018, 12, 28.	2.3	6
3	Total Spondylectomy for Upper Thoracic Spine Giant Cell Tumor: A Case Report. Case Reports in Oncology, 2019, 12, 131-138.	0.7	6
4	Primary pigmented meningeal melanocytoma originating in Meckel cave in a patient with carney complex. Medicine (United States), 2020, 99, e18783.	1.0	5
5	A unique finding of cavum velum interpositum colloid-like cyst and literature review of a commonplace lesion in an uncommon place. International Journal of General Medicine, 2018, Volume 11, 301-305.	1.8	3
6	<p>Multiple Dural Arteriovenous Fistulas Manifesting as Progressive Otalgia and Tinnitus and Treated Using a Single Session of Endovascular Embolization</p> . Clinical Interventions in Aging, 2020, Volume 15, 2313-2320.	2.9	3
7	Posterior fossa extra-axial variations of medulloblastoma: a pictorial review as a primer for radiologists. Insights Into Imaging, 2021, 12, 43.	3.4	3
8	An Atypical Porencephalic Cyst Manifesting as a Simple Partial Seizure: A Case Report and Literature Review. Case Reports in Neurological Medicine, 2017, 2017, 1-4.	0.4	2
9	The Analysis of Morphoradiological Parameters in Predicting Risk of Basilar Artery Tip Aneurysm Rupture: A Retrospective Cohort Study. International Journal of General Medicine, 2021, Volume 14, 3335-3342.	1.8	1
10	A 37-Year-Old Saudi Man with a Calcified Intraventricular Astrocytoma. American Journal of Case Reports, 2020, 21, e928224.	0.8	1
11	Spinal anastomosed remnant imprints of vertebral veins linking the transverse foramina: a case report of a novel anatomic variant of the cervical venous plexus. Surgical and Radiologic Anatomy, 2021, 43, 109-115.	1.2	0
12	A 37-Year-Old Saudi Man with a Calcified Intraventricular Astrocytoma. American Journal of Case Reports, 2020, 21, e928224.	0.8	0