Ustun Aydingoz

List of Publications by Year in descending order

Source: https://exaly.com/author-pdf/4466843/publications.pdf Version: 2024-02-01

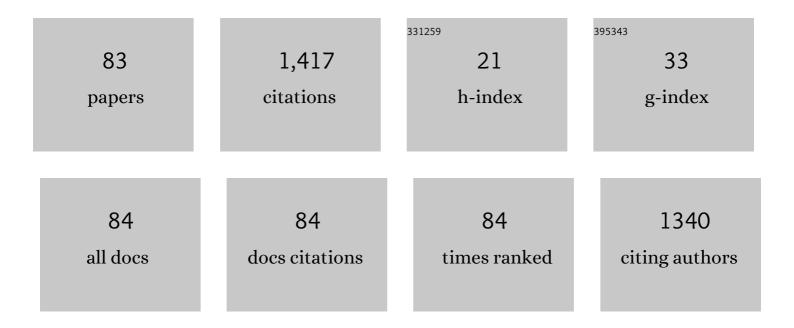

| # | Article | IF | CITATIONS |
|----|--|-----|-----------|
| 1 | Management of discoid lateral meniscus tears: Observations in 34 knees. Arthroscopy - Journal of Arthroscopic and Related Surgery, 2003, 19, 346-352. | 1.3 | 87 |
| 2 | Normative Measurements of Orbital Structures Using MRI. Journal of Computer Assisted Tomography, 2000, 24, 493-496. | 0.5 | 73 |
| 3 | Recessive PIEZO2 stop mutation causes distal arthrogryposis with distal muscle weakness, scoliosis and proprioception defects. Journal of Human Genetics, 2017, 62, 497-501. | 1.1 | 60 |
| 4 | MR imaging of the acetabular labrum: a comparative study of both hips in 180 asymptomatic volunteers. European Radiology, 2001, 11, 567-574. | 2.3 | 59 |
| 5 | MR imaging of meniscal bucket-handle tears: a review of signs and their relation to arthroscopic classification. European Radiology, 2003, 13, 618-625. | 2.3 | 55 |
| 6 | Comparison of MR Signal Intensities of Cerebral Perivascular (Virchow-Robin) and Subarachnoid Spaces. Journal of Computer Assisted Tomography, 2002, 26, 902-904. | 0.5 | 50 |
| 7 | Change in the Amputation Profile in Diabetic Foot in a Tertiary Reference Center: Efficacy of Team Working. Experimental and Clinical Endocrinology and Diabetes, 2004, 112, 526-530. | 0.6 | 50 |
| 8 | The Effect of Pedicle Screw Placement With or Without Application of Compression Across the Neurocentral Cartilage on the Morphology of the Spinal Canal and Pedicle in Immature Pigs. Spine, 2005, 30, 1287-1293. | 1.0 | 48 |
| 9 | MR imaging determination of the normal level of conus medullaris. Clinical Imaging, 2002, 26, 375-377. | 0.8 | 44 |
| 10 | Spontaneous rupture of the tibialis anterior tendon in a patient with psoriasis. Clinical Imaging, 2002, 26, 209-211. | 0.8 | 43 |
| 11 | Ischiofemoral Space on MRI in an Asymptomatic Population: Normative Width Measurements and Soft Tissue Signal Variations. European Radiology, 2015, 25, 2246-2253. | 2.3 | 42 |
| 12 | MR imaging of the anterior intermeniscal ligament: classification according to insertion sites. European Radiology, 2002, 12, 824-829. | 2.3 | 36 |
| 13 | Bilateral lipoma arborescens of the knee in a child: a case report. Knee Surgery, Sports Traumatology, Arthroscopy, 2005, 13, 463-467. | 2.3 | 33 |
| 14 | Water-lily sign on MR imaging of primary intramuscular hydatidosis of sartorius muscle. Skeletal Radiology, 2003, 32, 420-423. | 1.2 | 32 |
| 15 | Congenital infiltrating lipomatosis of the face with ipsilateral hemimegalencephaly. Pediatric Radiology, 2002, 32, 106-109. | 1.1 | 28 |
| 16 | Spinal cord compression due to epidural extramedullary haematopoiesis in thalassaemia: MRI. Neuroradiology, 1997, 39, 870-872. | 1.1 | 27 |
| 17 | Rhombencephalosynapsis associated with hand anomalies British Journal of Radiology, 1997, 70, 764-766. | 1.0 | 26 |
| 18 | Does Dega osteotomy increase acetabular volume in developmental dysplasia of the hip?. Journal of Pediatric Orthopaedics Part B, 2006, 15, 83-86. | 0.3 | 23 |

| # | Article | IF | CITATIONS |
|----|--|-----|-----------|
| 19 | Central nervous system involvement in incontinentia pigmenti: cranial MRI of two siblings. Neuroradiology, 1998, 40, 364-366. | 1.1 | 22 |
| 20 | Recesses along the posterior margin of the infrapatellar (Hoffa?s) fat pad: prevalence and morphology on routine MR imaging of the knee. European Radiology, 2005, 15, 988-994. | 2.3 | 22 |
| 21 | CT assessment of asymptomatic hip joints for the background of femoroacetabular impingement morphology. Diagnostic and Interventional Radiology, 2014, 20, 271-276. | 0.7 | 22 |
| 22 | Fat Fraction Estimation of the Vertebrae in Females Using the T2*-IDEAL Technique in Detection of Reduced Bone Mineralization Level. Journal of Computer Assisted Tomography, 2014, 38, 320-324. | 0.5 | 22 |
| 23 | Bilateral discoid medial menisci: association with bone changes in the tibia. Knee Surgery, Sports Traumatology, Arthroscopy, 2001, 9, 217-220. | 2.3 | 21 |
| 24 | Pigmented villonodular synovitis of the elbow in a 6-year-old girl. Journal of Shoulder and Elbow Surgery, 2002, 11, 274-277. | 1.2 | 21 |
| 25 | A critical overview of the imaging arm of the asas criteria for diagnosing axial spondyloarthritis: what the radiologist should know. Diagnostic and Interventional Radiology, 2012, 18, 555-65. | 0.7 | 21 |
| 26 | Symptomatic ring-shaped lateral meniscus: magnetic resonance imaging and arthroscopy. Knee Surgery, Sports Traumatology, Arthroscopy, 2002, 10, 280-283. | 2.3 | 20 |
| 27 | Pneumatised superior turbinate: a common anatomic variation?. Surgical and Radiologic Anatomy, 1996, 18, 137-139. | 0.6 | 19 |
| 28 | Bilateral bone metastasis in endometrial adenocarcinoma. Lancet Oncology, The, 2003, 4, 547. | 5.1 | 19 |
| 29 | Magnetic Resonance Imaging of the Rotator Interval in Patients on Long-term Hemodialysis. Journal of Computer Assisted Tomography, 2007, 31, 970-975. | 0.5 | 18 |
| 30 | Accessory Anterolateral Talar Facet in Populations With and Without Symptoms: Prevalence and Relevant Associated Ankle MRI Findings. American Journal of Roentgenology, 2016, 207, 846-851. | 1.0 | 18 |
| 31 | Bipositional MR imaging vs. arthrography for the evaluation of femoral head sphericity and containment in Legg–Calvé–Perthes disease. Clinical Imaging, 2002, 26, 342-346. | 0.8 | 17 |
| 32 | Three-Dimensional MDCT Angiography of the Extremities: Clinical Applications with Emphasis on Musculoskeletal Uses. American Journal of Roentgenology, 2004, 183, 113-117. | 1.0 | 17 |
| 33 | Vascular malformation in the infrapatellar (Hoffa's) fat pad. Knee, 2004, 11, 137-140. | 0.8 | 17 |
| 34 | Cerebellar and basal ganglion involvement in Langerhans cell histiocytosis. Neuroradiology, 1999, 41, 443-446. | 1.1 | 16 |
| 35 | Solitary Esophageal Metastasis of Breast Cancer After 11 Years: A Case Report. Medical Oncology, 2002, 19, 171-176. | 1.2 | 16 |
| 36 | Etanercept treatment in five cases of refractory chronic recurrent multifocal osteomyelitis (CRMO). Joint Bone Spine, 2015, 82, 471-473. | 0.8 | 16 |

| # | Article | IF | CITATIONS |
|----|--|-----|-----------|
| 37 | The Deep Infrapatellar Bursa. Journal of Computer Assisted Tomography, 2004, 28, 557-561. | 0.5 | 15 |
| 38 | Demystifying ABER (ABduction and External Rotation) sequence in shoulder MR arthrography. Diagnostic and Interventional Radiology, 2014, 20, 507-509. | 0.7 | 14 |
| 39 | A complete supra-patellar plica with an unusual presentation. Knee Surgery, Sports Traumatology, Arthroscopy, 2006, 14, 872-874. | 2.3 | 13 |
| 40 | Pseudomyogenic (epithelioid sarcoma-like) hemangioendothelioma of bone: Clinicopathologic features of 5 cases. Annals of Diagnostic Pathology, 2019, 41, 116-123. | 0.6 | 13 |
| 41 | Combination of Extremity Computed Tomography Angiography and Abdominal Imaging in Patients With Musculoskeletal Tumors. Journal of Computer Assisted Tomography, 2004, 28, 273-277. | 0.5 | 12 |
| 42 | Sclerosing epithelioid fibrosarcoma of bone: morphological, immunophenotypical, and molecular findings of 9 cases. Virchows Archiv Fur Pathologische Anatomie Und Physiologie Und Fur Klinische Medizin, 2021, 478, 767-777. | 1.4 | 12 |
| 43 | Calcium within a bronchogenic cyst with a fluid level British Journal of Radiology, 1997, 70, 761-763. | 1.0 | 11 |
| 44 | Ways to improve a journal's impact factor in the online publication era. Diagnostic and Interventional Radiology, 2010, 16, 255-6. | 0.7 | 11 |
| 45 | Diffusion-weighted imaging for the differentiation of Ewing sarcoma from osteosarcoma. Skeletal Radiology, 2021, 50, 2023-2030. | 1.2 | 10 |
| 46 | The need for radiologists' awareness of nephrogenic systemic fibrosis. Diagnostic and Interventional Radiology, 2006, 12, 161-2. | 0.7 | 10 |
| 47 | Pseudotumor formation in tibia in Gaucher's disease. European Journal of Radiology, 1998, 26, 284-286. | 1.2 | 9 |
| 48 | Comparison of qualitative and quantitative analyses of age-related changes in clivus bone marrow on MR imaging. Clinical Anatomy, 2003, 16, 304-308. | 1.5 | 9 |
| 49 | ???Black??? Contrast Effect During Magnetic Resonance Arthrography Attributable to Inadvertent Administration of Excessive Gadolinium Chelates. Journal of Computer Assisted Tomography, 2005, 29, 333-335. | 0.5 | 9 |
| 50 | MRI of lower extremity impingement and friction syndromes in children. Diagnostic and Interventional Radiology, 2016, 22, 566-573. | 0.7 | 9 |
| 51 | Rotator cuff tear characteristics: how comparable are the pre-operative MRI findings with intra-operative measurements following debridement during arthroscopic repair?. International Orthopaedics, 2019, 43, 1171-1177. | 0.9 | 9 |
| 52 | Anterior labroligamentous periosteal sleeve avulsion lesion at the superior glenoid labrum. Knee Surgery, Sports Traumatology, Arthroscopy, 2002, 10, 122-125. | 2.3 | 7 |
| 53 | CT and MR imaging of splenic leiomyoma in a child with ataxia telangiectasia. Pediatric Radiology, 1995, 25, 45-47. | 1.1 | 6 |
| 54 | Brown tumour presenting as a soft-tissue mass. Clinical Radiology, 2012, 67, 286-289. | 0.5 | 6 |

| # | Article | IF | CITATIONS |
|----|---|-----|-----------|
| 55 | Spinal involvement in juvenile idiopathic arthritis: what do we miss without imaging?. Rheumatology International, 2022, 42, 519-527. | 1.5 | 6 |
| 56 | Intramuscular Chondroid Lipoma: Magnetic Resonance Imaging Diagnosis by â€~Fat Ring Sign'. Balkan Medical Journal, 2015, 32, 107-110. | 0.3 | 5 |
| 57 | Ultrasonography-Guided Injection for Quadriceps Fat Pad Edema: Preliminary Report of a Six-Month Clinical and Radiological Follow-Up. Journal of the Belgian Society of Radiology, 2016, 100, 78. | 0.2 | 5 |
| 58 | MRI in the Diagnosis and Treatment Response Assessment of Chronic Nonbacterial Osteomyelitis in Children and Adolescents. Current Rheumatology Reports, 2022, 24, 27-39. | 2.1 | 5 |
| 59 | CT and MRI of microcephalia vera. Neuroradiology, 1998, 40, 332-334. | 1.1 | 4 |
| 60 | Orbital emphysema after tracheotomy: a potential pitfall on MR imaging American Journal of Roentgenology, 1998, 170, 511-511. | 1.0 | 4 |
| 61 | Quiz case of the month. European Radiology, 2000, 10, 1205-1206. | 2.3 | 4 |
| 62 | Association of Medial Meniscus Extrusion With the Prominence of a Fascicular Capsulofemoral Band Subjacent to the Deep Medial Collateral Ligament. American Journal of Roentgenology, 2016, 206, 810-816. | 1.0 | 4 |
| 63 | Lipoma Arborescens Associated With Psoriatic Arthritis in an Adolescent Boy. Journal of Clinical Rheumatology, 2020, 26, e47-e49. | 0.5 | 4 |
| 64 | Pregnancy- and lactation-associated vertebral compression fractures: MRI prevalence and characteristics. Osteoporosis International, 2021, 32, 981-989. | 1.3 | 4 |
| 65 | TSR guidelines for the practice of teleradiology: 2021 update*. Diagnostic and Interventional Radiology, 2021, 27, 504-510. | 0.7 | 4 |
| 66 | Rice bodies within the neuropathic hip in a child with congenital insensitivity to pain. Pediatric Radiology, 2015, 45, 782-783. | 1.1 | 3 |
| 67 | Radiological Assessment of the Shoulder Region. FTR - Turkiye Fiziksel Tip Ve Rehabilitasyon Dergisi, 2014, 60, 68-77. | 0.1 | 3 |
| 68 | Figures, tables, and references: integral but sometimes neglected components of scientific articles. Diagnostic and Interventional Radiology, 2005, 11, 67-8. | 0.7 | 3 |
| 69 | Bilateral triradiate cartilage injury: an overuse syndrome in an adolescent football player. Skeletal Radiology, 2012, 41, 353-355. | 1.2 | 2 |
| 70 | Imaging findings of lipomatosis: a comprehensive review. Japanese Journal of Radiology, 2013, 31, 1-8. | 1.0 | 2 |
| 71 | An Incidental Periscapular Lipoma With Marked Bone Erosion in an Elderly Woman With Contralateral Shoulder Pain. PM and R, 2018, 10, 1292-1293. | 0.9 | 2 |
| 72 | Anterior inferior iliac spine morphology: quantitative and qualitative assessment in an asymptomatic population. Surgical and Radiologic Anatomy, 2018, 40, 1275-1281. | 0.6 | 2 |

| # | Article | IF | CITATIONS |
|----|---|-----|-----------|
| 73 | A Novel Physical Examination Test for Ischiofemoral Impingement: Validation With Magnetic Resonance Imaging Correlation. Journal of Computer Assisted Tomography, 2021, 45, 722-727. | 0.5 | 2 |
| 74 | Urethro-vaso-cutaneous fistula in a 5-year-old child. Pediatric Radiology, 1997, 27, 11-13. | 1.1 | 1 |
| 75 | Intraosseous pseudotumor in a child with hypofibrinogenemia. Pediatric Radiology, 2014, 44, 1458-1461. | 1.1 | 1 |
| 76 | Magnetic Resonance Imaging (MRI) of Snapping Scapula in a 10-Year-Old Boy. Polish Journal of Radiology, 2017, 82, 685-687. | 0.5 | 1 |
| 77 | Expanding the genotype-phenotype spectrum of autosomal recessive Charcot-Marie-Tooth disease: A novel PLEKHG5 gene mutation. Neurology Asia, 2021, 26, 607-612. | 0.1 | 1 |
| 78 | Opportunities and challenges presented by a leap in impact factor. Diagnostic and Interventional Radiology, 2014, 20, 365-367. | 0.7 | 0 |
| 79 | Radial Imaging of the Hip Also for Properly Measuring the α Angle. Radiographics, 2014, 34, 1141-1142. | 1.4 | 0 |
| 80 | Re. American Journal of Physical Medicine and Rehabilitation, 2016, 95, e90. | 0.7 | 0 |
| 81 | Validity of US measurements of cam-type femoroacetabular impingement parameters: a preliminary study in an asymptomatic adult population. Japanese Journal of Radiology, 2020, 38, 1082-1089. | 1.0 | 0 |
| 82 | Punched-out erosions in sacroiliac joints. Clinical Rheumatology, 2021, 40, 3859-3860. | 1.0 | 0 |
| 83 | Atypical medial femoral condylar fracture in Stuve-Wiedemann syndrome. Clinical Dysmorphology, 2021, Publish Ahead of Print, 28-30. | 0.1 | Ο |