Marta Soler LaguÃa

List of Publications by Year in descending order

Source: https://exaly.com/author-pdf/4282445/publications.pdf

Version: 2024-02-01

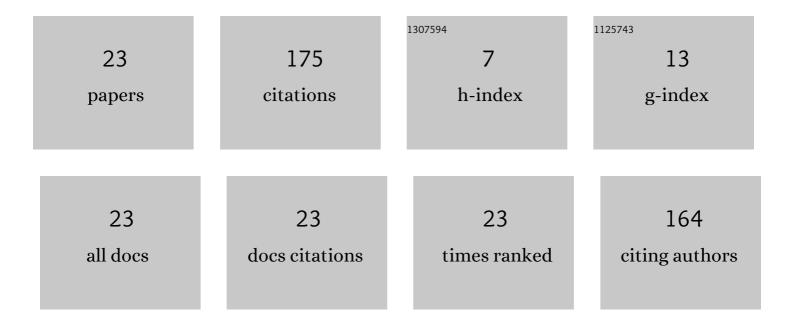

#	Article	IF	CITATIONS
1	Evaluation of High-Volume Injections Using a Modified Dorsal Quadratus Lumborum Block Approach in Canine Cadavers. Animals, 2022, 12, 18.	2.3	9
2	Comparative Anatomy of the Nasal Cavity in the Common Dolphin Delphinus delphis L., Striped Dolphin Stenella coeruleoalba M. and Pilot Whale Globicephala melas T.: A Developmental Study. Animals, 2021, 11, 441.	2.3	9
3	Endoscopic Study of the Oral and Pharyngeal Cavities in the Common Dolphin, Striped Dolphin, Risso's Dolphin, Harbour Porpoise and Pilot Whale: Reinforced with Other Diagnostic and Anatomic Techniques. Animals, 2021, 11, 1507.	2.3	1
4	Imaging features of unilateral renal Tâ€cell lymphoma occurring simultaneously in the urinary bladder wall and contralateral ureter with secondary polycythaemia in a dog. Veterinary Record Case Reports, 2021, 9, e108.	0.2	1
5	Ultrasonographic measurement of adrenal glandâ€ŧoâ€aorta ratio as a method of estimating adrenal size in dogs. Veterinary Record, 2020, 186, e27.	0.3	4
6	Carcinoma arising from an oesophageal duplication cyst in an adult cat. Veterinary Record Case Reports, 2020, 8, e001217.	0.2	1
7	Changes in Renal Resistive Index Values in Healthy Puppies during the First Months of Life. Animals, 2020, 10, 1338.	2.3	3
8	Short-Term Effects of Deliberate Subparaneural or Subepineural Injections With Saline Solution or Bupivacaine 0.75% in the Sciatic Nerve of Rabbits. Frontiers in Veterinary Science, 2020, 7, 217.	2.2	3
9	Sclerotherapy treatment of an assumed aneurysmal bone cyst in a dog. Veterinary Record Case Reports, 2020, 8, e000975.	0.2	3
10	Cholangiocarcinoma and hepatic myelolipoma incarcerated in a peritoneopericardial diaphragmatic hernia with pulmonary metastasis and carcinomatosis in a cat. Journal of Feline Medicine and Surgery Open Reports, 2019, 5, 205511691983508.	0.2	5
11	A Study of the Head during Prenatal and Perinatal Development of Two Fetuses and One Newborn Striped Dolphin (Stenella coeruleoalba, Meyen 1833) Using Dissections, Sectional Anatomy, CT, and MRI: Anatomical and Functional Implications in Cetaceans and Terrestrial Mammals. Animals, 2019, 9, 1139.	2.3	4
12	Radiographic, ultrasonographic, and computed tomographic characteristics of an accessory liver lobe in a cat. Veterinary Radiology and Ultrasound, 2019, 60, E29-E32.	0.9	3
13	Traumatic pulmonary pseudocysts associated to pneumothorax and rib fractures in a dog. Veterinary Record Case Reports, 2018, 6, e000593.	0.2	4
14	IMAGING DIAGNOSIS—RADIOGRAPHIC, ULTRASONOGRAPHIC, AND COMPUTED TOMOGRAPHIC CHARACTERISTICS OF A DUODENAL DUPLICATION CYST IN A YOUNG CAT. Veterinary Radiology and Ultrasound, 2018, 59, E22-E27.	0.9	6
15	Effects of midazolam before or after alfaxalone for co-induction of anaesthesia in healthy dogs. Veterinary Anaesthesia and Analgesia, 2018, 45, 609-617.	0.6	20
16	Evaluation of an ultrasound-guided technique for axillary brachial plexus blockade in cats. Journal of Feline Medicine and Surgery, 2017, 19, 146-152.	1.6	10
17	Imaging diagnosis: azygos continuation of a discontinuous caudal vena cava associated with portocaval shunting, incomplete situs inversus and polysplenia in a dog. Veterinary Record Case Reports, 2017, 5, e000522.	0.2	0
18	IMAGING DIAGNOSIS—URETHROVAGINAL FISTULA CAUSED BY A MIGRATING GRASS AWN IN THE VAGINA. Veterinary Radiology and Ultrasound, 2016, 57, E30-3.	0.9	16

#	Article	IF	CITATIONS
19	Validation of the dorsal approach for the blockade of the femoral nerve using ultrasound and nerve electrolocation in cats. Journal of Feline Medicine and Surgery, 2016, 18, 620-625.	1.6	6
20	Comparison of two techniques for ultrasound-guided axillary brachial plexus blockade in cats. Journal of Feline Medicine and Surgery, 2015, 17, 476-485.	1.6	10
21	IMAGING DIAGNOSISâ€INFILTRATIVE LIPOMA CAUSING SPINAL CORD AND LUMBAR NERVE ROOT COMPRESSION IN A DOG. Veterinary Radiology and Ultrasound, 2013, 54, 381-383.	0.9	14
22	Ultrasonographic, computed tomographic and magnetic resonance imaging anatomy of the normal canine stifle joint. Veterinary Journal, 2007, 174, 351-361.	1.7	42
23	Bilateral ectopic ureteroceles complicated by a large calculus within the left ureterocele in a dog. Veterinary Record Case Reports, 0, , e200.	0.2	1