Marta Soler LaguÃa

List of Publications by Year in descending order

Source: https://exaly.com/author-pdf/4282445/publications.pdf

Version: 2024-02-01

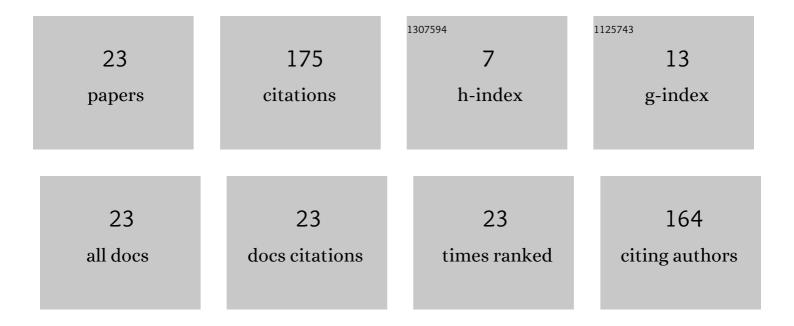

MARTA SOLER LACHÃA

#	Article	IF	CITATIONS
1	Ultrasonographic, computed tomographic and magnetic resonance imaging anatomy of the normal canine stifle joint. Veterinary Journal, 2007, 174, 351-361.	1.7	42
2	Effects of midazolam before or after alfaxalone for co-induction of anaesthesia in healthy dogs. Veterinary Anaesthesia and Analgesia, 2018, 45, 609-617.	0.6	20
3	IMAGING DIAGNOSIS—URETHROVAGINAL FISTULA CAUSED BY A MIGRATING GRASS AWN IN THE VAGINA. Veterinary Radiology and Ultrasound, 2016, 57, E30-3.	0.9	16
4	IMAGING DIAGNOSISâ€INFILTRATIVE LIPOMA CAUSING SPINAL CORD AND LUMBAR NERVE ROOT COMPRESSION IN A DOG. Veterinary Radiology and Ultrasound, 2013, 54, 381-383.	¹ 0.9	14
5	Comparison of two techniques for ultrasound-guided axillary brachial plexus blockade in cats. Journal of Feline Medicine and Surgery, 2015, 17, 476-485.	1.6	10
6	Evaluation of an ultrasound-guided technique for axillary brachial plexus blockade in cats. Journal of Feline Medicine and Surgery, 2017, 19, 146-152.	1.6	10
7	Comparative Anatomy of the Nasal Cavity in the Common Dolphin Delphinus delphis L., Striped Dolphin Stenella coeruleoalba M. and Pilot Whale Globicephala melas T.: A Developmental Study. Animals, 2021, 11, 441.	2.3	9
8	Evaluation of High-Volume Injections Using a Modified Dorsal Quadratus Lumborum Block Approach in Canine Cadavers. Animals, 2022, 12, 18.	2.3	9
9	Validation of the dorsal approach for the blockade of the femoral nerve using ultrasound and nerve electrolocation in cats. Journal of Feline Medicine and Surgery, 2016, 18, 620-625.	1.6	6
10	IMAGING DIAGNOSIS—RADIOGRAPHIC, ULTRASONOGRAPHIC, AND COMPUTED TOMOGRAPHIC CHARACTERISTICS OF A DUODENAL DUPLICATION CYST IN A YOUNG CAT. Veterinary Radiology and Ultrasound, 2018, 59, E22-E27.	0.9	6
11	Cholangiocarcinoma and hepatic myelolipoma incarcerated in a peritoneopericardial diaphragmatic hernia with pulmonary metastasis and carcinomatosis in a cat. Journal of Feline Medicine and Surgery Open Reports, 2019, 5, 205511691983508.	0.2	5
12	Traumatic pulmonary pseudocysts associated to pneumothorax and rib fractures in a dog. Veterinary Record Case Reports, 2018, 6, e000593.	0.2	4
13	A Study of the Head during Prenatal and Perinatal Development of Two Fetuses and One Newborn Striped Dolphin (Stenella coeruleoalba, Meyen 1833) Using Dissections, Sectional Anatomy, CT, and MRI: Anatomical and Functional Implications in Cetaceans and Terrestrial Mammals. Animals, 2019, 9, 1139.	2.3	4
14	Ultrasonographic measurement of adrenal glandâ€ŧoâ€aorta ratio as a method of estimating adrenal size in dogs. Veterinary Record, 2020, 186, e27.	0.3	4
15	Radiographic, ultrasonographic, and computed tomographic characteristics of an accessory liver lobe in a cat. Veterinary Radiology and Ultrasound, 2019, 60, E29-E32.	0.9	3
16	Changes in Renal Resistive Index Values in Healthy Puppies during the First Months of Life. Animals, 2020, 10, 1338.	2.3	3
17	Short-Term Effects of Deliberate Subparaneural or Subepineural Injections With Saline Solution or Bupivacaine 0.75% in the Sciatic Nerve of Rabbits. Frontiers in Veterinary Science, 2020, 7, 217.	2.2	3
18	Sclerotherapy treatment of an assumed aneurysmal bone cyst in a dog. Veterinary Record Case Reports, 2020, 8, e000975.	0.2	3

#	Article	IF	CITATIONS
19	Carcinoma arising from an oesophageal duplication cyst in an adult cat. Veterinary Record Case Reports, 2020, 8, e001217.	0.2	1
20	Endoscopic Study of the Oral and Pharyngeal Cavities in the Common Dolphin, Striped Dolphin, Risso's Dolphin, Harbour Porpoise and Pilot Whale: Reinforced with Other Diagnostic and Anatomic Techniques. Animals, 2021, 11, 1507.	2.3	1
21	Imaging features of unilateral renal Tâ€cell lymphoma occurring simultaneously in the urinary bladder wall and contralateral ureter with secondary polycythaemia in a dog. Veterinary Record Case Reports, 2021, 9, e108.	0.2	1
22	Bilateral ectopic ureteroceles complicated by a large calculus within the left ureterocele in a dog. Veterinary Record Case Reports, 0, , e200.	0.2	1
23	Imaging diagnosis: azygos continuation of a discontinuous caudal vena cava associated with portocaval shunting, incomplete situs inversus and polysplenia in a dog. Veterinary Record Case Reports, 2017, 5, e000522.	0.2	0