## Yoshiaki Shibata

List of Publications by Year in descending order

Source: https://exaly.com/author-pdf/4100118/publications.pdf Version: 2024-02-01

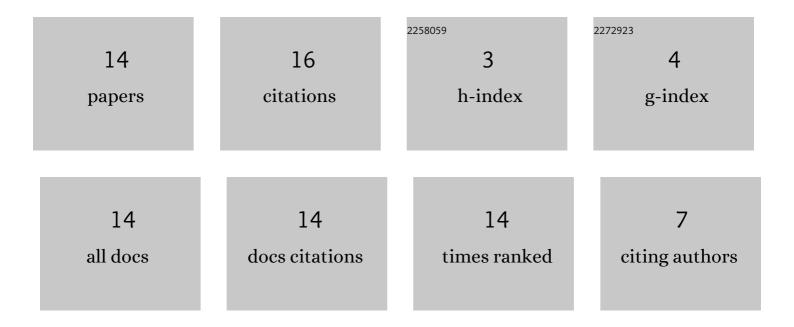

#	Article	IF	CITATIONS
1	Factors That Help Predict the Bleeding Source in Patients with Obscure Gastrointestinal Bleeding. Gastrointestinal Endoscopy, 2008, 67, AB272.	1.0	0
2	Predicting the Probability of Malignancy in Small Intestinal GIST By Double Balloon Endoscopy. Gastrointestinal Endoscopy, 2008, 67, AB272-AB273.	1.0	0
3	Determination of Factors That Foil Successful Observation of the Entire Small Intestine During Double Balloon Endoscopy. Gastrointestinal Endoscopy, 2007, 65, AB167.	1.0	0
4	Double-Balloon Endoscopy for the Treatment of Small Intestinal Diseases. Gastrointestinal Endoscopy, 2006, 63, AB177.	1.0	0
5	Usefulness of Double-Balloon Endoscopy for Diagnosis and Treatment of the Post-Operative Gastrointestinal Tract. Gastrointestinal Endoscopy, 2006, 63, AB291.	1.0	1
6	Perspective of Double-Balloon Enteroscopic Diagnoses of Small Intestinal Diseases. Gastrointestinal Endoscopy, 2005, 61, AB176.	1.0	0
7	A case of pneumatosis cystoides intestinalis with polymyositis improved by high flow oxygen therapy. Progress of Digestive Endoscopy, 2005, 66, 35-38.	0.0	1
8	A case of intestinal Behçet's disease with recurrent pharyngeal ulcer. Progress of Digestive Endoscopy, 2004, 65, 94-95.	0.0	0
9	Risk of colorectal cancer in patients with hematologic disease. Journal of Gastroenterology and Hepatology (Australia), 2000, 15, 1272-1276.	2.8	3
10	Mean corpuscular volume may be a useful index of risk for colorectal adenoma in middle-aged Japanese men. American Journal of Gastroenterology, 2000, 95, 793-797.	0.4	6
11	A Case of Acquired Immunodeficiency Syndrome (AIDS) with Amoebic Colitis. Progress of Digestive Endoscopy(1972), 1999, 53, 184-185.	0.0	0
12	Endoscopic diagnosis of lower intestinal lesions of leukaemia and malignant lymphoma. Journal of Gastroenterology and Hepatology (Australia), 1998, 13, 961-967.	2.8	5
13	A Case of Amoebic Colitis Complicated with Giardiasis. Progress of Digestive Endoscopy(1972), 1998, 52, 150-151.	0.0	0
14	A Case of Colonic Carcinoid that Caused Massive Bloody Stool Induced by Ticlopidine. Progress of Digestive Endoscopy(1972), 1995, 46, 184-185.	0.0	0