## Bharat Rekhi, Dnb, Miac

List of Publications by Year in descending order

Source: https://exaly.com/author-pdf/4075854/publications.pdf Version: 2024-02-01

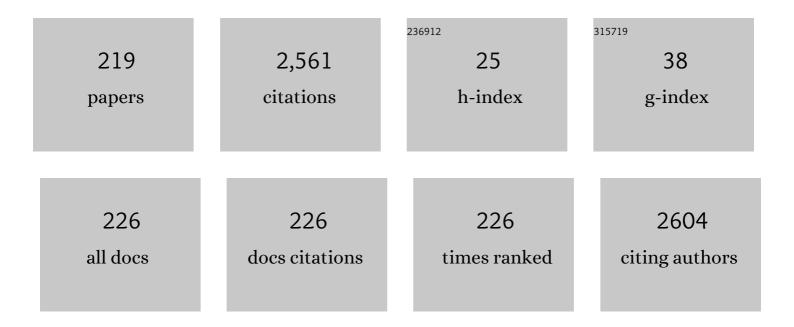

| #  | Article  | IF  | CITATIONS |
|----|--|-----|-----------|
| 1  | Killer cell immunoglobulinâ€like receptor (KIR) gene contents: Are they associated with cervical cancer?. Journal of Medical Virology, 2023, 95, .   | 5.0 | 2         |
| 2  | A Rare Case of a Solitary Fibrous Tumor in a Child, Presenting as a Congenital Mass, Displaying<br><i>NAB2ex4::STAT6ex2</i> Gene Fusion with an Incidental Ganglioneuroblastoma. International<br>Journal of Surgical Pathology, 2023, 31, 321-331.  | 0.8 | 1         |
| 3  | A unique case of adamantinoma-like Ewing sarcoma in the calcaneus, exhibiting prominent squamous<br>differentiation and displaying EWSR1 gene rearrangement. Skeletal Radiology, 2022, 51, 209-217.  | 2.0 | 4         |
| 4  | Clear Cell Chondrosarcoma—Oncological Outcomes in an Asian Cohort. Indian Journal of Surgical<br>Oncology, 2022, 13, 282-287.  | 0.7 | 2         |
| 5  | IGF1R-α6 integrin-S100A4 network governs the organ-specific metastasis of chemoresistant epithelial<br>ovarian cancer cells. Biochimica Et Biophysica Acta - Molecular Basis of Disease, 2022, 1868, 166282.   | 3.8 | 4         |
| 6  | Proximal-type epithelioid sarcoma of vulva – Case series of a rare tumor. Gynecologic Oncology<br>Reports, 2022, 39, 100921.   | 0.6 | 3         |
| 7  | Adamantinoma-Like Ewing Sarcoma of the Head and Neck: A Case-Series of a Rare and Challenging<br>Diagnosis. Head and Neck Pathology, 2022, 16, 679-694.  | 2.6 | 9         |
| 8  | Outcomes of Cervical Cancer in HIV-Positive Women Treated With Radiotherapy at a Tertiary Care<br>Center in India. JCO Global Oncology, 2022, 8, e2100312.   | 1.8 | 2         |
| 9  | Primary Alveolar Soft Part Sarcoma of Bone. Archives of Pathology and Laboratory Medicine, 2022, , .   | 2.5 | Ο         |
| 10 | Detection of gene amplification on tissue microarray-based Fluorescence In-Situ Hybridization (FISH)<br>in well-differentiated and dedifferentiated liposarcomas, displaying a wide morphological spectrum: A<br>validation study at a tertiary cancer referral centre Indian Journal of Pathology and Microbiology,<br>2022, 65, 65-75. | 0.2 | 3         |
| 11 | Pulmonary inflammatory myofibroblastic tumor coexisting with lymphangitis carcinomatosis:<br>Mimicking metastatic papillary thyroid carcinoma with nodular fasciitis-like stroma Indian Journal of<br>Pathology and Microbiology, 2022, 65, 422-425.   | 0.2 | Ο         |
| 12 | Radiation Therapy Dose Escalation in Unresectable Ewing Sarcoma: Final Results of a Phase 3<br>Randomized Controlled Trial. International Journal of Radiation Oncology Biology Physics, 2022, 113,<br>996-1002.   | 0.8 | 11        |
| 13 | Homo and Heterotypic Cellular Cross-Talk in Epithelial Ovarian Cancer Impart Pro-Tumorigenic<br>Properties through Differential Activation of the Notch3 Pathway. Cancers, 2022, 14, 3365.   | 3.7 | 1         |
| 14 | A Case of Inv(1)(q23q31) <i>TPR-NTRK1</i> Fusion-Positive Spindle Cell Neoplasm in an<br>Infant—Uncovered by Next-Generation Sequencing: Diagnostic Challenge, Review, and Therapeutic<br>Implications. International Journal of Surgical Pathology, 2021, 29, 102-108.  | 0.8 | 6         |
| 15 | Adamantinoma of Pelvis: A Rare Tumor at an Uncommon Site, with Diagnostic Implications. Indian<br>Journal of Orthopaedics, 2021, 55, 261-266.  | 1.1 | 1         |
| 16 | High Response Rates and Promising Outcomes of Patients with Relapsed Ewing Sarcoma, Especially in<br>Adolescents and Young Adults Treated on a Novel Hybrid Salvage Chemotherapy Regimen. Journal of<br>Adolescent and Young Adult Oncology, 2021, 10, 185-192.  | 1.3 | 2         |
| 17 | Revisiting cytomorphology, including unusual features and clinical scenarios of 8 cases of alveolar soft part sarcoma with TFE3 immunohistochemical staining in 7 cases. Cytopathology, 2021, 32, 20-28.   | 0.7 | 2         |
| 18 | Cytomorphological features and literature review of CICâ€DUX4 â€positive sarcoma, confirmed by reverse transcription polymerase chain reaction in a paediatric patient. Cytopathology, 2021, 32, 120-126.  | 0.7 | 3         |

| #  | Article   | IF               | CITATIONS        |
|----|---|------------------|------------------|
| 19 | Cytomorphological features of an unusual case of a multifocal pseudomyogenic (epithelioid) Tj ETQq1 1 0.7843  | 14 rgBT /<br>1.0 | Overlock 10<br>4 |
| 20 | E106-E112.<br>Two Cases of Intraosseous Pseudomyogenic (Epithelioid Sarcoma-Like) Hemangioendothelioma With<br>Unusual Features, Expanding the Clinicopathological Spectrum. International Journal of Surgical  | 0.8              | 2                |
| 21 | Pathology, 2021, 29, 454-461.<br>Grossing and reporting of bone tumor specimens in surgical oncology: Rationale with current<br>evidence and recent updates. Indian Journal of Cancer, 2021, 58, 326.   | 0.2              | 0                |
| 22 | Recent updates in the diagnosis of soft tissue tumors: Newly described tumor entities, newer<br>immunohistochemical and genetic markers, concepts, including "inter-tumor relationships― Indian<br>Journal of Pathology and Microbiology, 2021, 64, 448.                        | 0.2              | 2                |
| 23 | Remote Reporting from Home for Primary Diagnosis in Surgical Pathology: A Tertiary Oncology Center Experience during the COVID-19 Pandemic. Journal of Pathology Informatics, 2021, 12, 3.  | 1.7              | 14               |
| 24 | "Rosette forming" Primary high-grade B-cell lymphoma, presenting as a scapular mass, masquerading<br>Ewing sarcoma: A rare case with diagnostic implications. Indian Journal of Pathology and<br>Microbiology, 2021, 64, 617.   | 0.2              | 1                |
| 25 | Molecular imaging of the kinetics of hyperactivated ERK1/2-mediated autophagy during acquirement of chemoresistance. Cell Death and Disease, 2021, 12, 161.   | 6.3              | 9                |
| 26 | Clinical and Laboratory Characteristics of Patients with Peritoneal Tuberculosis Mimicking Advanced<br>Ovarian Cancer. South Asian Journal of Cancer, 2021, 10, 102-106.  | 0.6              | 6                |
| 27 | Adolescent–adult nonmetastatic Ewing sarcoma—Experience from a large developing country.<br>Pediatric Blood and Cancer, 2021, 68, e29081.   | 1.5              | 3                |
| 28 | A case of a large solitary fibrous tumor in the thigh, displaying NAB2ex4-STAT6ex2 gene fusion.<br>Skeletal Radiology, 2021, 50, 2299-2307.   | 2.0              | 0                |
| 29 | Cytopathology of solitary fibrous tumor: a series of 34 cases. Journal of the American Society of<br>Cytopathology, 2021, 10, 382-390.  | 0.5              | 10               |
| 30 | Epithelioid sarcoma: A rare neoplasm presenting in a sporotrichoid pattern. Indian Journal of<br>Dermatology, Venereology and Leprology, 2021, 87, 690-692.   | 0.6              | 1                |
| 31 | Serous endometrial intraepithelial carcinoma: A clinico-pathological study of 48 cases and its<br>association with endometrial polyps – A tertiary care oncology centre experience. European Journal<br>of Obstetrics, Gynecology and Reproductive Biology, 2021, 264, 168-172. | 1.1              | 5                |
| 32 | Outcomes of osteosarcoma, chondrosarcoma and chordoma treated with image guided-intensity modulated radiation therapy. Radiotherapy and Oncology, 2021, 164, 216-222.   | 0.6              | 6                |
| 33 | Demographics, Pattern of Care, and Outcome Analysis of Malignant Melanomas - Experience From a<br>Tertiary Cancer Centre in India. Frontiers in Oncology, 2021, 11, 710585.   | 2.8              | 7                |
| 34 | Poorly differentiated chordoma showing loss of SMARCB1/INI1: Clinicopathological and radiological spectrum of nine cases, including uncommon features of a relatively under-recognized entity. Annals of Diagnostic Pathology, 2021, 55, 151809.                                | 1.3              | 17               |
| 35 | A case of retroperitoneal tumor displaying epithelial differentiation, prominent myxoid stroma and loss of INI1/SMARCB1. Pathologica, 2021, 113, 456-462.   | 3.4              | 1                |
| 36 | Pazopanib in metastatic soft tissue sarcomas: Testing the waters in developing world. Indian Journal of Cancer. 2021, 58, 365.  | 0.2              | 2                |

Bharat Rekhi, DNB, Miac

| #  | Article  | IF   | CITATIONS |
|----|--|------|-----------|
| 37 | Catechism (Quiz 12). Indian Journal of Pathology and Microbiology, 2021, 64, 439-441.  | 0.2  | 0         |
| 38 | A rare case of a solitary fibrous tumor of vulva, displaying fusion. Indian Journal of Pathology and<br>Microbiology, 2021, 64, 177-179.   | 0.2  | 1         |
| 39 | ls immunohistochemistry always the panacea to morphologic mimics? Two, distinct soft tissue tumors<br>exhibiting alveolar pattern and TFE3 immunoreactivity. Indian Journal of Pathology and Microbiology,<br>2021, 64, 767-770.   | 0.2  | 0         |
| 40 | Immunohistochemical analysis of 36 cases of chondroblastomas: A single institutional experience.<br>Annals of Diagnostic Pathology, 2020, 44, 151440.  | 1.3  | 6         |
| 41 | Chondrosarcomas in adolescents: are they different?. Journal of Pediatric Orthopaedics Part B, 2020, 29, 505-509.  | 0.6  | 8         |
| 42 | Clinicopathologic, immunohistochemical, molecular cytogenetic profile with treatment and<br>outcomes of 34 cases of Ewing sarcoma with epithelial differentiation, including 6 cases with<br>"Adamantinoma-like―features, diagnosed at a single institution, India. Annals of Diagnostic Pathology,<br>2020, 49, 151625. | 1.3  | 13        |
| 43 | Phenotypic profiling with a living biobank of primary rhabdomyosarcoma unravels disease heterogeneity and AKT sensitivity. Nature Communications, 2020, 11, 4629.  | 12.8 | 32        |
| 44 | A curious case of Ewing sarcoma with epithelial differentiation, presenting as a breast mass. Breast<br>Journal, 2020, 26, 2244-2245.  | 1.0  | 2         |
| 45 | Cytomorphological spectrum, including immunohistochemical results of 16 cases of clear cell sarcoma of soft tissue, along with positive EWSR1 gene rearrangement result in two cases. Cytopathology, 2020, 31, 280-287.  | 0.7  | 6         |
| 46 | Decoding molecular interplay between RUNX1 and FOXO3a underlying the pulsatile IGF1R expression<br>during acquirement of chemoresistance. Biochimica Et Biophysica Acta - Molecular Basis of Disease,<br>2020, 1866, 165754.   | 3.8  | 13        |
| 47 | Clinicopathological features of 50 mismatch repair (MMR)-deficient endometrial carcinomas, tested by<br>immunohistochemistry: A single institutional feasibility study, India. Annals of Diagnostic Pathology,<br>2020, 47, 151558.  | 1.3  | 2         |
| 48 | Comparison between Fluorescence in-situ Hybridization (FISH), Reverse Transcriptase PCR (RT-PCR) and<br>fragment analysis, for detection of t (X; 18) (p11; q11) translocation in synovial sarcomas. Indian<br>Journal of Pathology and Microbiology, 2020, 63, 64.  | 0.2  | 1         |
| 49 | Evaluation of cell blocks from effusion specimens in Gynecologic Oncopathology: An experience of 220 cases, diagnosed at a Tertiary Cancer Referral Center. Indian Journal of Pathology and Microbiology, 2020, 63, 427.   | 0.2  | 5         |
| 50 | Subtype specific biomarkers associated with chemoresistance in epithelial ovarian cancer. Indian<br>Journal of Pathology and Microbiology, 2020, 63, 64.   | 0.2  | 5         |
| 51 | Dedifferentiated liposarcoma with heterologous spindle cell rhabdomyoblastic de-differentiation: An<br>unusual pattern expanding the morphological spectrum. Indian Journal of Pathology and<br>Microbiology, 2020, 63, 630.   | 0.2  | 1         |
| 52 | Indian academy of cytologists guidelines for collection, preparation, interpretation, and reporting of serous effusion fluid samples. Journal of Cytology, 2020, 37, 1.  | 0.6  | 19        |
| 53 | Indian academy of cytologists national guidelines for cytopathology laboratories for handling<br>suspected and positive COVID-19 (SARS-COV-2) patient samples. Journal of Cytology, 2020, 37, 67.  | 0.6  | 11        |
| 54 | Spindle Cell Lipoma/Pleomorphic Lipoma. Encyclopedia of Pathology, 2020, , 1-6.  | 0.0  | 0         |

## Bharat Rekhi, DNB, Miac

| #  | Article  | IF  | CITATIONS |
|----|--|-----|-----------|
| 55 | Clear cell carcinoma arising in a seromucinous borderline tumor with co-existing endometriosis-<br>Case report of a rare association. Indian Journal of Pathology and Microbiology, 2020, 63, 676.   | 0.2 | 0         |
| 56 | Recent advances in gynecologic oncopathologyGenito Urinary Pathology. Indian Journal of Pathology and Microbiology, 2020, 63, 5.   | 0.2 | 0         |
| 57 | Lymph node metastasis in extremity chondrosarcomas. South Asian Journal of Cancer, 2020, 09, 01-03.  | 0.6 | 3         |
| 58 | Role of immunohistochemistry in gynec oncopathology including specific diagnostic scenarios with associated treatment implications. Indian Journal of Pathology and Microbiology, 2020, 63, 70.  | 0.2 | 3         |
| 59 | Grossing and reporting of a soft tissue tumor specimen in surgical pathology: Rationale, current evidence, and recommendations. Indian Journal of Cancer, 2020, 58, 17-27.   | 0.2 | 1         |
| 60 | Catechism (Quiz 9). Indian Journal of Pathology and Microbiology, 2020, 63, 511.   | 0.2 | 0         |
| 61 | IGF1R predicts better survival in high-grade serous epithelial ovarian cancer patients and correlates with hCtr1 levels. Biomarkers in Medicine, 2019, 13, 511-521.  | 1.4 | 9         |
| 62 | Merkel cell polyomavirus is implicated in a subset of Merkel cell carcinomas, in the Indian subcontinent. Microbial Pathogenesis, 2019, 137, 103778.   | 2.9 | 7         |
| 63 | Osteosarcoma journey over two decades in India: Small steps, big changes. Pediatric Blood and<br>Cancer, 2019, 66, e27877.   | 1.5 | 9         |
| 64 | Pseudomyogenic (epithelioid sarcoma-like) hemangioendothelioma of bone: Clinicopathologic<br>features of 5 cases. Annals of Diagnostic Pathology, 2019, 41, 116-123.   | 1.3 | 13        |
| 65 | Five rare cases of Ewing sarcoma, including with epithelial differentiation, involving the female<br>genital tract, displaying EWSR1 rearrangement: Diagnostic challenge and treatment implications.<br>Annals of Diagnostic Pathology, 2019, 41, 1-7. | 1.3 | 6         |
| 66 | Types of Human Papillomavirus Observed in Hospital-Based Population. Indian Journal of Medical<br>Microbiology, 2019, 37, 557-562.   | 0.8 | 2         |
| 67 | Comparison of MRI and Histopathology with regard to Intramedullary Extent of Disease in Bone<br>Sarcomas. Sarcoma, 2019, 2019, 1-5.  | 1.3 | 7         |
| 68 | Can 18F-FDG PET/CT diagnose malignant change in benign chondroid tumors?. Nuclear Medicine<br>Communications, 2019, 40, 645-651.   | 1.1 | 10        |
| 69 | Clinicocytopathological spectrum, including uncommon forms, of nine cases of chordomas with<br>immunohistochemical results, including brachyury immunostaining: A single institutional experience.<br>Cytopathology, 2019, 30, 229-235.                | 0.7 | 3         |
| 70 | Extraâ€gastrointestinal stromal tumours displaying pure epithelioid cytomorphology are a diagnostic challenge on cytology smears. Cytopathology, 2019, 30, 245-248.  | 0.7 | 1         |
| 71 | Clinicopathologic Features of Two Rare Cases of Dedifferentiated Adamantinomas, Including<br>Diagnostic Implications. International Journal of Surgical Pathology, 2019, 27, 193-202.  | 0.8 | 9         |
| 72 | A Rare Case of a Vaginal Solitary Fibrous Tumor, Presenting as a Cystic Mass, Showing<br>NAB2ex4-STAT6ex2 Fusion and STAT6 Immunostaining. International Journal of Gynecological<br>Pathology, 2019, 38, 21-26.                                       | 1.4 | 8         |

| #  | Article  | IF  | CITATIONS |
|----|--|-----|-----------|
| 73 | Utility of YWHAE fluorescent in-situ hybridisation in mesenchymal tumors of uterus- An initial experience from tertiary oncology centre in India. Indian Journal of Cancer, 2019, 56, 335.   | 0.2 | 2         |
| 74 | Clinicopathologic features of undifferentiated round cell sarcomas of bone & soft tissues: An<br>attempt to unravel the BCOR-CCNB3- & CIC-DUX4-positive sarcomas. Indian Journal of Medical<br>Research, 2019, 150, 557.   | 1.0 | 17        |
| 75 | Core needle biopsy versus fine needle aspiration cytology in bone and soft tissue tumors. Journal of<br>Cytology, 2019, 36, 118.   | 0.6 | 7         |
| 76 | Catechism (Quiz 3). Indian Journal of Pathology and Microbiology, 2019, 62, 189.   | 0.2 | 0         |
| 77 | Small round cell lesions of the bone: Diagnostic approach, differential diagnoses and impact on treatment. Indian Journal of Pathology and Microbiology, 2019, 62, 199.  | 0.2 | 5         |
| 78 | Catechism (Quiz 4). Indian Journal of Pathology and Microbiology, 2019, 62, 360.   | 0.2 | 0         |
| 79 | A Rare Case of Intradural Extramedullary Ewing's Sarcoma in the Cervical Region. Neurology India, 2019, 67, 1543.  | 0.4 | 2         |
| 80 | Catechism (Quiz 6). Indian Journal of Pathology and Microbiology, 2019, 62, 647.   | 0.2 | 0         |
| 81 | Catechism (Quiz 5). Indian Journal of Pathology and Microbiology, 2019, 62, 516.   | 0.2 | 0         |
| 82 | Poorly Differentiated Chordomas Showing Loss of INI1/SMARCB1: A Report of 2 Rare Cases With Diagnostic Implications. International Journal of Surgical Pathology, 2018, 26, 637-643.   | 0.8 | 9         |
| 83 | Sporadic Retroperitoneal Fibrosis: a Gentle Giant. Indian Journal of Surgical Oncology, 2018, 9, 71-73.  | 0.7 | 0         |
| 84 | Napsin A and WT 1 are useful immunohistochemical markers for differentiating clear cell carcinoma<br>ovary from highâ€grade serous carcinoma. Apmis, 2018, 126, 45-55.   | 2.0 | 28        |
| 85 | Outcomes in Treatment-NaÃ⁻ve Patients With Metastatic Extremity Osteosarcoma Treated With OGS-12, a<br>Novel Non–High-Dose Methotrexate–Based, Dose-Dense Combination Chemotherapy, in a Tertiary Care<br>Cancer Center. Journal of Global Oncology, 2018, 4, 1-10.            | 0.5 | 16        |
| 86 | National Cancer Grid of India Consensus Guidelines on the Management of Cervical Cancer. Journal of<br>Global Oncology, 2018, 4, 1-15.   | 0.5 | 17        |
| 87 | Polymorphisms in Cytotoxic T-lymphocyte Associated Antigen 4 Gene Does Not Affect sCytotoxic<br>T-lymphocyte Associated Antigen 4 Levels in Human Papillomavirus-Infected Women with or without<br>Cervical Cancer. Indian Journal of Medical Microbiology, 2018, 36, 207-210. | 0.8 | 6         |
| 88 | A rare case of a solitary fibrous tumour of bone showing <i><scp>NAB</scp>2–<scp>STAT</scp>6</i> exon 3–exon 19 fusion. Histopathology, 2018, 73, 708-711.   | 2.9 | 3         |
| 89 | <i>Raspberry bodies</i> and hyaline globules with positive napsin A immunoexpression are useful features in diagnosing clear cell carcinoma of the female genital tract in cytology samples. Cytopathology, 2018, 29, 600-602.   | 0.7 | 3         |
| 90 | Clinicopathologic features of 300 rhabdomyosarcomas with emphasis upon differential expression of skeletal muscle specific markers in the various subtypes: A single institutional experience. Annals of Diagnostic Pathology, 2018, 36, 50-60.                                | 1.3 | 29        |

Bharat Rekhi, Dnb, Miac

| #   | Article   | IF  | CITATIONS |
|-----|---|-----|-----------|
| 91  | Locally advanced cervical cancer: A study of 5-year outcomes. Indian Journal of Cancer, 2018, 55, 45.   | 0.2 | 43        |
| 92  | Outcomes of advanced epithelial ovarian cancer treated with neoadjuvant chemotherapy. Indian<br>Journal of Cancer, 2018, 55, 50.  | 0.2 | 14        |
| 93  | Analysis of bone and soft-tissue sarcomas registered during the year 2012 at Tata Memorial Hospital,<br>Mumbai, with clinical outcomes. Indian Journal of Cancer, 2018, 55, 37.   | 0.2 | 16        |
| 94  | Isolated Primary non‑Hodgkin's Lymphoma of the Esophagus. Indian Journal of Medical and Paediatric<br>Oncology, 2018, 39, 244-246.  | 0.2 | 3         |
| 95  | Superficial CD34-positive fibroblastic tumor in the forearm of a middle-aged patient: A newly described, rare soft-tissue tumor. Indian Journal of Pathology and Microbiology, 2018, 61, 421.   | 0.2 | 9         |
| 96  | Catechism (Quiz 2). Indian Journal of Pathology and Microbiology, 2018, 61, 644.  | 0.2 | 0         |
| 97  | A comparative evaluation of diffuse reflectance and Raman spectroscopy in the detection of cervical cancer. Journal of Biophotonics, 2017, 10, 242-252.   | 2.3 | 20        |
| 98  | Clinicopathologic features and immunohistochemical spectrum of 11 cases of epithelioid malignant peripheral nerve sheath tumors, including INI1/SMARCB1 results and <i>BRAF V600E</i> analysis. Apmis, 2017, 125, 679-689.  | 2.0 | 25        |
| 99  | Wandering Pelvic Mass: Rhabdomyosarcoma of the Meckel Diverticulum. Journal of Pediatrics, 2017, 185, 249-249.e1.   | 1.8 | 2         |
| 100 | Role of fine needle aspiration cytology in the diagnosis of a rare case of a poorly differentiated<br>synovial sarcoma with "Rhabdoid―features, including treatment implications. Diagnostic<br>Cytopathology, 2017, 45, 662-667.   | 1.0 | 12        |
| 101 | Outcomes in non-metastatic treatment naive extremity osteosarcoma patients treated with a novel<br>non-high dosemethotrexate-based, dose-dense combination chemotherapy regimen â€~OGS-12'. European<br>Journal of Cancer, 2017, 85, 49-58.   | 2.8 | 31        |
| 102 | Molecular characterization of a series of solitary fibrous tumors, including immunohistochemical expression of STAT6 and NATB2-STAT6 fusion transcripts, using Reverse Transcriptase(RT) – Polymerase chain reaction(PCR) technique: An Indian experience. Pathology Research and Practice, 2017, 213, 1404-1411. | 2.3 | 26        |
| 103 | Clinicopathological Features of a Series of 27 Cases of Post-Denosumab Treated Giant Cell Tumors of<br>Bones: A Single Institutional Experience at a Tertiary Cancer Referral Centre, India. Pathology and<br>Oncology Research, 2017, 23, 157-164.   | 1.9 | 31        |
| 104 | Primary pulmonary artery sarcoma masquerading as pulmonary thromboembolism: a rare diagnosis unveiled. Clinical Sarcoma Research, 2017, 7, 13.  | 2.3 | 11        |
| 105 | Extraskeletal Myxoid Chondrosarcomas are not Characterized by Loss of INI1/SMARCB1:<br>Immunohistochemical Analysis of 16 Cases. Journal of Carcinogenesis & Mutagenesis, 2017, 08, .   | 0.3 | 0         |
| 106 | Myoepithelial tumor of soft tissue and bone: A current perspective. Histology and Histopathology, 2017, 32, 861-877.  | 0.7 | 10        |
| 107 | Cytopathologic features of an unusual case of multiple eccrine spiradenomas misdiagnosed as a<br>malignant round cell tumor. Journal of Cytology, 2017, 34, 39.   | 0.6 | 10        |
| 108 | Clinicopathologic features of four rare types of chordomas, confirmed by brachyury immunostaining.<br>Indian Journal of Pathology and Microbiology, 2017, 60, 350.  | 0.2 | 7         |

| #   | Article   | IF  | CITATIONS |
|-----|---|-----|-----------|
| 109 | Clinicopathological features of five unusual cases of intraosseous myoepithelial carcinomas,<br>mimicking conventional primary bone tumours, including <i>EWSR1</i> rearrangement in one case.<br>Apmis, 2016, 124, 278-290.                  | 2.0 | 26        |
| 110 | Ossifying Fibromyxoid Tumor: An Update. Archives of Pathology and Laboratory Medicine, 2016, 140, 371-375.  | 2.5 | 33        |
| 111 | Primary, large extraâ€axial chordoma in proximal tibia: a rare case report with literature review and diagnostic implications. Apmis, 2016, 124, 238-242.   | 2.0 | 10        |
| 112 | Utility of fine needle aspiration cytology in detecting metastatic deposits in an uncommon case of malignant transformation in a giant cell tumour of bone. Cytopathology, 2016, 27, 505-507.   | 0.7 | 1         |
| 113 | MYOD1 (L122R) mutations are associated with spindle cell and sclerosing rhabdomyosarcomas with aggressive clinical outcomes. Modern Pathology, 2016, 29, 1532-1540.   | 5.5 | 93        |
| 114 | Spectrum of cytopathologic features of epithelioid sarcoma in a series of 7 uncommon cases with immunohistochemical results, including loss of INI1/SMARCB1 in two test cases. Diagnostic Cytopathology, 2016, 44, 636-642.                   | 1.0 | 19        |
| 115 | Effective Management of Advanced Angiosarcoma by the Synergistic Combination of Propranolol and<br>Vinblastine-based Metronomic Chemotherapy: A Bench to Bedside Study. EBioMedicine, 2016, 6, 87-95.   | 6.1 | 100       |
| 116 | Osteoclast-rich, proximal-type epithelioid sarcoma: clinicopathologic features of 3 unusual cases expanding the histomorphological spectrum. Annals of Diagnostic Pathology, 2016, 21, 39-43.   | 1.3 | 5         |
| 117 | Angiomatoid fibrous histiocytoma: Clinicopathological spectrum of five cases, including EWSR1-CREB1 positive result in a single case. Indian Journal of Pathology and Microbiology, 2016, 59, 148.  | 0.2 | 7         |
| 118 | A rare case of multifocal pseudomyogenic hemangioendothelioma, involving soft tissues and bone,<br>misdiagnosed as a rhabdomyosarcoma: Diagnostic and treatment implications. Indian Journal of<br>Pathology and Microbiology, 2016, 59, 382. | 0.2 | 10        |
| 119 | A pathologist′s role in evaluation of postneoadjuvant chemotherapy epithelial ovarian carcinomas.<br>Indian Journal of Pathology and Microbiology, 2016, 59, 567.   | 0.2 | 1         |
| 120 | Indian data on bone and soft tissue sarcomas: A summary of published study results. South Asian<br>Journal of Cancer, 2016, 05, 138-145.  | 0.6 | 14        |
| 121 | Coexistence of psoriasis and primary high-grade subcutaneous leiomyosarcoma. Indian Dermatology<br>Online Journal, 2016, 7, 541.  | 0.5 | 0         |
| 122 | Giant Cell Tumor Developing in Paget's Disease of Bone: A Case Report with Review of Literature.<br>Journal of Orthopaedic Case Reports, 2016, 6, 103-107.  | 0.1 | 4         |
| 123 | Utility of characteristic â€~ <scp>W</scp> eak to <scp>A</scp> bsent'<br><scp>INI</scp> 1/ <scp>SMARCB</scp> 1/ <scp>BAF</scp> 47 expression in diagnosis of synovialÂsarcomas.<br>Apmis, 2015, 123, 618-628.                                 | 2.0 | 32        |
| 124 | Complex papillary hyperplasia of the endometrium: An uncommon case report with cytopathological features and diagnostic implications. Diagnostic Cytopathology, 2015, 43, 163-168.  | 1.0 | 4         |
| 125 | Fineâ€needle aspiration cytology in a rare case of recurrent mucinous carcinoma of skin, displaying psammoma bodies on smears. Diagnostic Cytopathology, 2015, 43, 937-940.   | 1.0 | 6         |
| 126 | Squamous carcinoma coexistent with teratoma of ovary: A clinicopathological study of 12 cases diagnosed over a 10-year period at a tertiary cancer referral center. Journal of Cancer Research and Therapeutics, 2015, 11, 211.               | 0.9 | 8         |

| #   | Article   | IF  | CITATIONS |
|-----|---|-----|-----------|
| 127 | Clinicopathological spectrum of a series of Merkel cell carcinomas diagnosed at a tertiary cancer referral center in India, with current concepts. Annals of Diagnostic Pathology, 2015, 19, 341-346.   | 1.3 | 5         |
| 128 | Unusual sites of metastatic recurrence of osteosarcoma detected on fluorine-18 fluorodeoxyglucose positron emission tomography/computed tomography. Indian Journal of Nuclear Medicine, 2015, 30, 171.  | 0.3 | 3         |
| 129 | Primary Ewing sarcoma of vulva, confirmed with molecular cytogenetic analysis: A rare case report<br>with diagnostic and treatment implications. Indian Journal of Pathology and Microbiology, 2015, 58,<br>341.  | 0.2 | 9         |
| 130 | Mismatch repair protein deficient endometrioid adenocarcinomas, metastasizing to adrenal gland and<br>lymph nodes: Unusual cases with diagnostic implications. Indian Journal of Pathology and<br>Microbiology, 2015, 58, 491.  | 0.2 | 6         |
| 131 | Two uncommon cases of uterine leiomyosarcomas displaying heterologous osteosarcomatous de-differentiation. Journal of Cancer Research and Therapeutics, 2015, 11, 654.  | 0.9 | 6         |
| 132 | Small cell carcinoma in common bile duct brushing: A rare cytopathological diagnosis. Journal of Cytology, 2015, 32, 74.  | 0.6 | 0         |
| 133 | An Audit of 204 Histopathology Reports Over Three Years of Carcinoma of Cervix: Experience from a<br>Tertiary Referral Centre. Asian Pacific Journal of Cancer Prevention, 2015, 16, 5643-5645.   | 1.2 | Ο         |
| 134 | Inferior Vena Caval Tumor Thrombus in Giant Cell Tumor of Sacrum - An Unusual Complication<br>Treated with Multimodality Management. Journal of Orthopaedic Case Reports, 2015, 5, 54-6.  | 0.1 | 1         |
| 135 | Curious Case of a Primary Intranodal Kaposi Sarcoma, Confirmed by Immunohistochemistry, in an HIV-positive African Male. Journal of Cancer Research and Therapeutics, 2014, 10, 213.  | 0.9 | Ο         |
| 136 | Histopathological, immunohistochemical and molecular cytogenetic analysis of 21 spindle cell/sclerosing rhabdomyosarcomas. Apmis, 2014, 122, 1144-1152.   | 2.0 | 25        |
| 137 | Clinicopathological and Molecular Spectrum of Ewing Sarcomas/PNETs, Including Validation of<br>EWSR1 Rearrangement by Conventional and Array FISH Technique in Certain Cases. Pathology and<br>Oncology Research, 2014, 20, 503-516.  | 1.9 | 26        |
| 138 | Rapidly Progressive Congenital Rhabdomyosarcoma Presenting with Multiple Cutaneous Lesions: An<br>Uncommon Diagnosis and a Therapeutic Challenge. Pathology Research and Practice, 2014, 210, 328-333.  | 2.3 | 10        |
| 139 | Intraosseous myoepithelioma: A rare, distinct tumor entity. Indian Journal of Pathology and<br>Microbiology, 2014, 57, 269.   | 0.2 | 5         |
| 140 | Bilateral ovarian serous cystadenofibromas coexisting with an incidental unilateral Brenner tumor<br>and Walthard cell rests in bilateral Fallopian tubes: An unusual case with diagnostic implications and<br>histogenesis. Indian Journal of Pathology and Microbiology, 2014, 57, 347. | 0.2 | 3         |
| 141 | Cyclin D1 and p16INK4 positive endometrial stromal sarcoma: A case report with new insights. Indian<br>Journal of Pathology and Microbiology, 2014, 57, 606.  | 0.2 | 9         |
| 142 | Myxoinflammatory fibroblastic sarcoma with areas resembling hemosiderotic fibrolipomatous tumor:<br>A rare case indicating proximity between the two tumors. Indian Journal of Pathology and<br>Microbiology, 2014, 57, 647.  | 0.2 | 4         |
| 143 | Malignant Ossifying Fibromyxoid Tumors: A report of two rare cases displaying retained INI1/SMARCB1 expression. Indian Journal of Pathology and Microbiology, 2014, 57, 652.  | 0.2 | 5         |
| 144 | Chemotherapy compliance in patients with osteosarcoma. Pediatric Blood and Cancer, 2013, 60, 41-44.   | 1.5 | 25        |

| #   | Article  | IF  | CITATIONS |
|-----|--|-----|-----------|
| 145 | Metastatic paraganglioma presenting as a primary shoulder mass. Skeletal Radiology, 2013, 42, 1617-1622.   | 2.0 | 1         |
| 146 | Extraskeletal osteosarcoma with synchronous regional lymph node and soft tissue metastasis: a rare presentation of an uncommon tumour. European Journal of Orthopaedic Surgery and Traumatology, 2013, 23, 317-321.  | 1.4 | 4         |
| 147 | Spectrum of neuroendocrine carcinomas of the uterine cervix, including histopathologic features,<br>terminology, immunohistochemical profile, and clinical outcomes in a series of 50 cases from a single<br>institution in India. Annals of Diagnostic Pathology, 2013, 17, 1-9.  | 1.3 | 51        |
| 148 | Immunohistochemical validation of INI1/SMARCB1 in a spectrum of musculoskeletal tumors: An experience at a Tertiary Cancer Referral Centre. Pathology Research and Practice, 2013, 209, 758-766.   | 2.3 | 23        |
| 149 | Cytopathological features of scar endometriosis mimicking an adenocarcinoma: A diagnostic pitfall.<br>Journal of Cytology, 2013, 30, 280.  | 0.6 | 4         |
| 150 | Perineurial malignant peripheral nerve sheath tumor in the setting of multiple soft tissue<br>perineuriomas: A rare presentation of an uncommon tumor. Journal of Cancer Research and<br>Therapeutics, 2013, 9, 131.   | 0.9 | 11        |
| 151 | Serendipitously identified Strongyloides stercoralis in a cervicovaginal smear. Journal of Cytology, 2013, 30, 270.  | 0.6 | 6         |
| 152 | Pleomorphic hyalinizing angiectatic tumor exhibiting intricate branching vasculature: An interesting pattern in a rare tumor. Indian Journal of Pathology and Microbiology, 2013, 56, 321.   | 0.2 | 7         |
| 153 | Clinico-pathological spectrum of primary ovarian malignant mixed mullerian tumors (OMMMT) from a tertiary cancer institute: A series of 27 cases. Indian Journal of Pathology and Microbiology, 2013, 56, 365.   | 0.2 | 19        |
| 154 | Congenital Angiosarcoma of the Arm in a Pediatric Patient: A Therapeutic Dilemma. Journal of Clinical<br>Oncology, 2012, 30, e112-e114.  | 1.6 | 6         |
| 155 | Cytomorphological spectrum of hydatidosis with eosinophilia, clinically mimicking a malignancy: An uncommon presentation. Journal of Cytology, 2012, 29, 48.   | 0.6 | 1         |
| 156 | Alveolar soft part sarcoma â€~revisited': clinicopathological review of 47 cases from a tertiary cancer<br>referral centre, including immunohistochemical expression of TFE3 in 22 cases and 21 other tumours.<br>Pathology, 2012, 44, 11-17.  | 0.6 | 56        |
| 157 | Ovarian endometriosis with co-existing granulomatous inflammation—a rare association. Medical<br>Journal Armed Forces India, 2012, 68, 182-184.  | 0.8 | 1         |
| 158 | Histopathological, immunohistochemical and molecular spectrum of myoepithelial tumours of soft<br>tissues. Virchows Archiv Fur Pathologische Anatomie Und Physiologie Und Fur Klinische Medizin,<br>2012, 461, 687-697.  | 2.8 | 74        |
| 159 | Primitive Neuroectodermal Tumor of Ovary in a Young Lady, Confirmed with Molecular and<br>Cytogenetic Results—A Rare Case Report with a Diagnostic and Therapeutic Challenge. Pathology and<br>Oncology Research, 2012, 18, 1101-1106.   | 1.9 | 14        |
| 160 | Desmoplastic Small Round Cell Tumor-Clinicopathological Spectrum, Including Unusual Features and<br>Immunohistochemical Analysis of 45 Tumors Diagnosed at a Tertiary Cancer Referral Centre, with<br>Molecular Results t(11; 22) (p13; q12) (EWS-WT1) in Select Cases. Pathology and Oncology Research,<br>2012, 18, 917-927. | 1.9 | 21        |
| 161 | Osteosarcoma of the femur mimicking Ewing sarcoma/primitive neuroectodermal tumour on biopsy and metastatic carcinoma on resection. Skeletal Radiology, 2012, 41, 1163-1168.   | 2.0 | 2         |
| 162 | Accuracy of concurrent visual and cytology screening in detecting cervical cancer precursors in rural India. International Journal of Cancer, 2012, 131, E954-62.  | 5.1 | 34        |

| #   | Article  | IF  | CITATIONS |
|-----|--|-----|-----------|
| 163 | Lymphangiosarcoma arising after 33 years within a background of chronic filariasis: a case report with review of literature. Journal of Cutaneous Pathology, 2012, 39, 52-55.  | 1.3 | 11        |
| 164 | Critical histopathological analysis of 25 dedifferentiated liposarcomas, including uncommon<br>variants, reviewed at a Tertiary Cancer Referral Center. Indian Journal of Pathology and<br>Microbiology, 2012, 55, 294.                                  | 0.2 | 15        |
| 165 | Clinicopathological spectrum of 19 adenosarcomas of female genital tract, including uncommon<br>clinical associations and immunohistochemical profile, reviewed at a single institution. Indian<br>Journal of Pathology and Microbiology, 2012, 55, 326. | 0.2 | 4         |
| 166 | Retroperitoneal sclerosing PEComa with melanin pigmentation and granulomatous inflammation-A<br>rare association within an uncommon tumor. Indian Journal of Pathology and Microbiology, 2012, 55,<br>395.   | 0.2 | 10        |
| 167 | Perineurial soft tissue tumors: A tale of three cases exemplifying underdiagnoses of these<br>"uncommon" tumors. Indian Journal of Pathology and Microbiology, 2012, 55, 598.  | 0.2 | Ο         |
| 168 | Immunohistochemical validation of TLE1, a novel marker, for synovial sarcomas. Indian Journal of<br>Medical Research, 2012, 136, 766-75.   | 1.0 | 10        |
| 169 | Epithelioid malignant peripheral nerve sheath tumor of the uterine corpus. Annals of Diagnostic<br>Pathology, 2011, 15, 441-445.   | 1.3 | 8         |
| 170 | Primary leiomyosarcoma of bone—a clinicopathologic study of 8 uncommon cases with<br>immunohistochemical analysis and clinical outcomes. Annals of Diagnostic Pathology, 2011, 15, 147-156.  | 1.3 | 27        |
| 171 | Low-grade fibromyxoid sarcoma: a clinicopathologic study of 18 cases, including histopathologic relationship with sclerosing epithelioid fibrosarcoma in a subset of cases. Annals of Diagnostic Pathology, 2011, 15, 303-311.                           | 1.3 | 53        |
| 172 | Primary intraosseous myoepithelioma arising in the iliac bone and displaying trisomies of 11, 15, 17 with<br>del (16q) and del (22q11)—A rare case report with review of literature. Pathology Research and<br>Practice, 2011, 207, 780-785.             | 2.3 | 14        |
| 173 | Rhinosporidiosis isolated to the distal clavicle: a rare presentation clinicoradiologically mimicking a bone tumor. Skeletal Radiology, 2011, 40, 225-228.   | 2.0 | 5         |
| 174 | Melanotic neuroectodermal tumor of infancy in thigh of an infant—a rare case report with<br>diagnostic implications. Skeletal Radiology, 2011, 40, 1079-1084.  | 2.0 | 15        |
| 175 | Phosphaturic mesenchymal tumor with chondromyxoid fibroma-like feature: an unusual morphological appearance. Skeletal Radiology, 2011, 40, 1481-1485.  | 2.0 | 17        |
| 176 | Sclerosing Epithelioid Fibrosarcoma–A Report of Two Cases with Cytogenetic Analysis of FUS Gene<br>Rearrangement by FISH Technique. Pathology and Oncology Research, 2011, 17, 145-148.  | 1.9 | 40        |
| 177 | Kaposiform hemangioendothelioma in tonsil of a child associated with cervical lymphangioma: a rare<br>case report. World Journal of Surgical Oncology, 2011, 9, 57.  | 1.9 | 14        |
| 178 | Cytomorphological spectrum of amoebic liver abscess in an uncommon case, clinically masquerading as malignancy. Diagnostic Cytopathology, 2011, 39, 827-829.   | 1.0 | 2         |
| 179 | Microfilariae coexisting with a follicular lesion in thyroid aspirate smears in an uncommon case of a retrosternal thyroid mass, clinically presenting as malignancy. CytoJournal, 2011, 8, 4.   | 1.7 | 6         |
| 180 | Multifocal calcifying fibrous tumor of the mesentery: An unusual case report with literature review and therapeutic implications. Journal of Cancer Research and Therapeutics, 2011, 7, 500.   | 0.9 | 9         |

| #   | Article   | IF  | CITATIONS |
|-----|---|-----|-----------|
| 181 | Post mastectomy local recurrence at the tattoo site – a proof of principle?. Acta Oncológica, 2011, 50,<br>598-599.   | 1.8 | 3         |
| 182 | Unilateral malignant struma ovarii in a case of bilateral ovarian teratoma with raised CA-125 level: A rare case with treatment dilemmas. Indian Journal of Pathology and Microbiology, 2011, 54, 578.                            | 0.2 | 5         |
| 183 | Uterine smooth muscle tumors of uncertain malignant potential and atypical leiomyoma: a<br>morphological study of these grey zones with clinical correlation. Indian Journal of Pathology and<br>Microbiology, 2011, 54, 706-11.  | 0.2 | 13        |
| 184 | Malignant transformation in a hybrid schwannoma/perineurioma: addition to the spectrum of a<br>malignant peripheral nerve sheath tumor. Indian Journal of Pathology and Microbiology, 2011, 54,<br>825-8.                         | 0.2 | 20        |
| 185 | Immature teratoma of the ovary: a clinicopathological study of 28 cases. Indian Journal of Pathology and Microbiology, 2011, 54, 730-5.   | 0.2 | 18        |
| 186 | Myxoinflammatory fibroblastic sarcomareport of two uncommon tumors occurring at classical and unusual sites. Indian Journal of Pathology and Microbiology, 2011, 54, 843-4.   | 0.2 | 3         |
| 187 | "Signetâ€ring―cells—A caveat in the diagnosis of a diffuse peritoneal mesothelioma occurring in a lady<br>presenting with recurrent ascites: An unusual case report. Diagnostic Cytopathology, 2010, 38,<br>435-439.              | 1.0 | 10        |
| 188 | ALK+ Anaplastic Large Cell Lymphoma with Cohesive, Perivascular Arrangements on Cytology,<br>Mimicking a Soft Tissue Sarcoma. Acta Cytologica, 2010, 54, 75-78.   | 1.3 | 19        |
| 189 | Metastatic recurrence of an intracranial hemangiopericytoma 8 years after treatment: report of a case with emphasis on the role of PET/CT in follow-up. Cancer Imaging, 2010, 10, 117-120.  | 2.8 | 16        |
| 190 | Evaluation of atypical squamous cells on conventional cytology smears: An experience from a screening program practiced in limited resource settings. CytoJournal, 2010, 7, 15.   | 1.7 | 6         |
| 191 | Morphologic spectrum, immunohistochemical analysis, and clinical features of a series of granular cell tumors of soft tissues: a study from a tertiary referral cancer center. Annals of Diagnostic Pathology, 2010, 14, 162-167. | 1.3 | 62        |
| 192 | Primary vaginal Ewing's sarcoma or primitive neuroectodermal tumor in a 17-year-old woman: a case<br>report. Journal of Medical Case Reports, 2010, 4, 88.  | 0.8 | 20        |
| 193 | A t (11; 22) (p13; q12) EWS-WT 1 positive desmoplastic small round cell tumor of the maxilla. Journal of Postgraduate Medicine, 2010, 56, 201-205.  | 0.4 | 9         |
| 194 | Malignant peripheral nerve sheath tumors: Clinicopathological profile of 63 cases diagnosed at a<br>tertiary cancer referral center in Mumbai, India. Indian Journal of Pathology and Microbiology, 2010,<br>53, 611.             | 0.2 | 18        |
| 195 | Morphological spectrum of inclusion body fibromatosis: A rare case report. Indian Journal of<br>Pathology and Microbiology, 2010, 53, 827.  | 0.2 | 3         |
| 196 | Revisiting Chordoma With Brachyury, a "New Age―Marker: Analysis of a Validation Study on 51 Cases.<br>Archives of Pathology and Laboratory Medicine, 2010, 134, 1181-1187.  | 2.5 | 94        |
| 197 | Metastatic synovial sarcoma, masquerading a carcinoma from a tonsillar primary: A rare case presentation. Indian Journal of Pathology and Microbiology, 2010, 53, 588.  | 0.2 | 0         |
| 198 | A giant solitary fibrous tumor of the pleura: Diagnostic implications in an unusual case with<br>literature review. Indian Journal of Pathology and Microbiology, 2010, 53, 550.  | 0.2 | 8         |

| #   | Article  | IF  | CITATIONS |
|-----|--|-----|-----------|
| 199 | Epithelioid variant of a pleomorphic liposarcoma displaying arborizing vascular arrangements on<br>cytology smears: a case report of an interesting cytomorphologic pattern in an uncommon tumor.<br>Acta Cytologica, 2010, 54, 963-7.   | 1.3 | 3         |
| 200 | Cytomorphology of a metastatic basaloid squamous carcinoma from an intranasal tumor: A<br>diagnostic mimic for a neuroendocrine tumor—A rare case report. Diagnostic Cytopathology, 2009, 37,<br>546-548.  | 1.0 | 1         |
| 201 | Pulmonary non-Hodgkin's lymphoma (NHL) of diffuse large B-cell type with simultaneous humeral<br>involvement in a young lady: An uncommon presentation with cytologic implications. Diagnostic<br>Cytopathology, 2009, 38, NA-NA.  | 1.0 | 3         |
| 202 | Calvarial Metastasis of a Renal Cell Carcinoma, Mimicking a Primary Alveolar Soft Part Sarcoma, in a<br>Young Girl—a Rare Case Report. Pathology and Oncology Research, 2009, 15, 137-141.   | 1.9 | 8         |
| 203 | Internal jugular vein vascular malformation presenting as mass at root of neck: a case report. BMC<br>Ear, Nose and Throat Disorders, 2009, 9, 5.  | 2.6 | 10        |
| 204 | Metastatic rhabdomyosarcomatous elements, mimicking a primary sarcoma, in the omentum, from a poorly differentiated ovarian Sertoli-Leydig cell tumor in a young girl: An unusual presentation with a literature review. Indian Journal of Pathology and Microbiology, 2009, 52, 554.                      | 0.2 | 10        |
| 205 | Clinicopathological features with outcomes of a series of conventional and proximal-type epithelioid<br>sarcomas, diagnosed over a period of 10Âyears at a tertiary cancer hospital in India. Virchows Archiv<br>Fur Pathologische Anatomie Und Physiologie Und Fur Klinische Medizin, 2008, 453, 141-153. | 2.8 | 50        |
| 206 | Cytomorphology of anaplastic giant cell type of medullary thyroid carcinoma—A diagnostic dilemma<br>in an elderly female: A case report. Diagnostic Cytopathology, 2008, 36, 136-138.  | 1.0 | 8         |
| 207 | Panorama of cytomorphological findings of filariasis in the contralateral breast, clinically mimicking<br>a carcinoma in a known case: A case report. Diagnostic Cytopathology, 2008, 36, 794-796.   | 1.0 | 3         |
| 208 | Spectrum of cytomorphological features, including literature review, of an extraskeletal myxoid<br>chondrosarcoma with t(9;22)(q22;q12) (TEC/EWS) results in one case. Diagnostic Cytopathology, 2008,<br>36, 868-875.   | 1.0 | 14        |
| 209 | Clinicopathological features and the value of differential Cytokeratin 7 and 20 expression in resolving diagnostic dilemmas of ovarian involvement by colorectal adenocarcinoma and vice-versa. Diagnostic Pathology, 2008, 3, 39.   | 2.0 | 16        |
| 210 | Clinicomorphologic features of a series of 10 cases of malignant triton tumors diagnosed over 10 years at a tertiary cancer hospital in Mumbai, India. Annals of Diagnostic Pathology, 2008, 12, 90-97.  | 1.3 | 25        |
| 211 | Localized amyloidosis of the urinary bladder, clinically masquerading as bladder cancer. Indian<br>Journal of Pathology and Microbiology, 2008, 51, 415.   | 0.2 | 6         |
| 212 | A t(X; 18) SYT-SSX2 positive synovial sarcoma in the pelvis of a young adult male: A rare case report with review of literature. Indian Journal of Cancer, 2008, 45, 67.   | 0.2 | 5         |
| 213 | Scope of FNAC in the diagnosis of soft tissue tumors-A study from a tertiary cancer referral center in<br>India. CytoJournal, 2007, 4, 20.   | 1.7 | 46        |
| 214 | Fibromatosis-like carcinoma-an unusual phenotype of a metaplastic breast tumor associated with a micropapilloma. World Journal of Surgical Oncology, 2007, 5, 24.  | 1.9 | 12        |
| 215 | Proximal-type epithelioid sarcoma – a rare, aggressive subtype of epithelioid sarcoma presenting as a recurrent perineal mass in a middle- aged male. World Journal of Surgical Oncology, 2007, 5, 28.   | 1.9 | 20        |
| 216 | A unique RET EXON 11 (G691S) polymorphism in an Indian patient with a collision tumor of the thyroid.<br>Diagnostic Pathology, 2007, 2, 39.  | 2.0 | 7         |

| #   | Article   | IF  | CITATIONS |
|-----|---|-----|-----------|
| 217 | Role of computerized morphometric analysis in diagnosis of effusion specimens. Diagnostic<br>Cytopathology, 2006, 34, 670-675.  | 1.0 | 10        |
| 218 | Clinico-morphological patterns of breast cancer including family history in a New Delhi hospital,<br>Indiaa cross-sectional study. World Journal of Surgical Oncology, 2005, 3, 67. | 1.9 | 90        |
| 219 | An uncommon diagnosis in pleural effusion cytology. CytoJournal, 0, 18, 29.   | 1.7 | Ο         |