## Ryota Urata

## List of Publications by Year in descending order

Source: https://exaly.com/author-pdf/3802355/publications.pdf Version: 2024-02-01

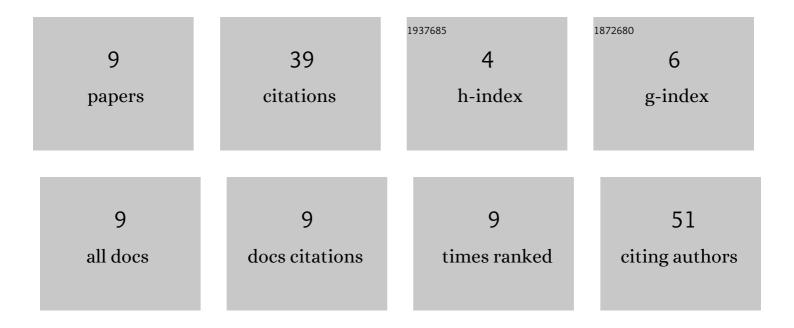

Ρνοτά Πράτα

#	Article	IF	CITATIONS
1	Successful bailout procedure for acute popliteal artery occlusion associated with EXOSEAL® vascular closure device: a case report. Journal of Medical Case Reports, 2019, 13, 90.	0.8	4
2	Tips of the dual-lumen microcatheter-facilitated reverse wire technique in percutaneous coronary interventions for markedly angulated bifurcated lesions. Cardiovascular Intervention and Therapeutics, 2018, 33, 146-153.	2.3	13
3	Bizarre Sequela With Cardiac VenousÂPerforation After PercutaneousÂCoronaryÂIntervention. JACC: Cardiovascular Interventions, 2017, 10, e95-e96.	2.9	2
4	Guide Catheter Extension Device Is Effective in Renal Angioplasty for Severely Calcified Lesions. American Journal of Case Reports, 2017, 18, 568-572.	0.8	2
5	Trans-Collateral Angioplasty in Vascular Access Intervention Therapy for Subacute Occluded Vessel. Journal of Vascular Access, 2016, 17, e39-e41.	0.9	Ο
6	Instructive percutaneous coronary intervention to avoid the risk of side branch occlusion at a lesion with a lotus root appearance: a case report. BMC Cardiovascular Disorders, 2016, 16, 157.	1.7	5
7	A rare appearance of a large mural thrombus in left atrium detected two years after the Maze procedure. Journal of Cardiology Cases, 2016, 13, 52-55.	0.5	1
8	Successful percutaneous coronary intervention with GuideLiner® catheter for subtotal occlusive lesion in the right coronary artery with anomalous origin from the left sinus of Valsalva: a case report. Journal of Medical Case Reports, 2015, 9, 163.	0.8	7
9	Practical Usefulness of Dual Lumen Catheterâ€Facilitated Reverse Wire Technique for Markedly Angulated Bifurcated Lesions. Journal of Interventional Cardiology, 2015, 28, 544-550.	1.2	5