Armia K Michael

List of Publications by Year in descending order

Source: https://exaly.com/author-pdf/3003213/publications.pdf Version: 2024-02-01

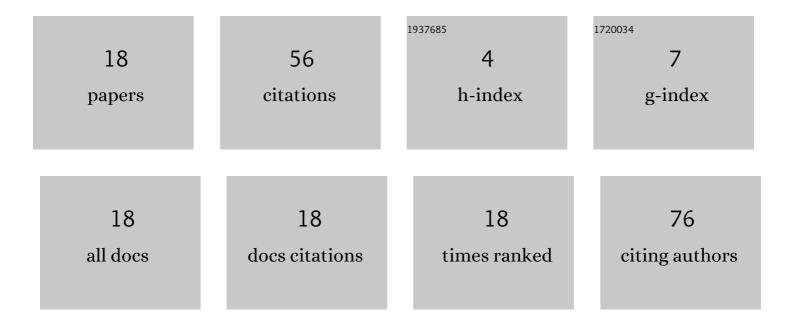

#	Article	IF	CITATIONS
1	Use of antenatal fluorinated corticosteroids in management of congenital heart block: Systematic review and meta-analysis. European Journal of Obstetrics and Gynecology and Reproductive Biology: X, 2019, 4, 100072.	1.1	19
2	Spontaneous prelabour recurrent uterine rupture after laparoscopic myomectomy. Journal of Obstetrics and Gynaecology, 2018, 38, 1033-1034.	0.9	8
3	Topical lidocaine-prilocaine cream versus lidocaine infiltration for pain relief during repair of perineal tears after vaginal delivery: randomized clinical trial. Journal of Maternal-Fetal and Neonatal Medicine, 2019, 32, 2182-2187.	1.5	6
4	Management of Spontaneous Labor in Primigravidae: Labor Scale versus WHO Partograph (SLiP Trial) Randomized Controlled Trial. American Journal of Perinatology, 2018, 35, 048-054.	1.4	5
5	Recurrent rupture uterus after hysteroscopic resection of uterine septum: A case report. Middle East Fertility Society Journal, 2017, 22, 340-342.	1.5	3
6	Caesarean Scar Ectopic Pregnancy Complicated by Uterine Rupture at 10 Weeks Gestation. Journal of Gynecologic Surgery, 2017, 33, 261-263.	0.1	3
7	Placenta percreta presenting with marked hemoperitoneum in the first trimester of pregnancy: A case report. Middle East Fertility Society Journal, 2018, 23, 251-253.	1.5	3
8	Recurrent spontaneous third-trimester uterine rupture after hysteroscopic resection of myoma: a case report. Proceedings in Obstetrics and Gynecology, 2017, 7, 1-7.	0.1	3
9	An unusual case of asymptomatic hyperreactio luteinalis present at cesarean section of a spontaneous singleton pregnancy. Middle East Fertility Society Journal, 2017, 22, 160-162.	1.5	2
10	Spontaneous Rupture of Subserous Uterine Vein in a 35-Weeks Pregnant Woman Who Presented with Massive Hemoperitoneum. Journal of Gynecologic Surgery, 2018, 34, 46-48.	0.1	1
11	Successful fertility-preserving management of a case of placenta percreta invading the urinary bladder and anterior abdominal wall: A case report. Middle East Fertility Society Journal, 2018, 23, 77-80.	1.5	1
12	Uncommon case of hydrosalpinx-induced adnexal torsion in a postmenopausal woman. Proceedings in Obstetrics and Gynecology, 2017, 7, 1-7.	0.1	1
13	A rare case of posterior uterine rupture with neonatal survival during trial of vaginal birth after cesarean section. Proceedings in Obstetrics and Gynecology, 2017, 7, 1-6.	0.1	1
14	Full term delivery of a Harlequin ichthyosis baby: a case report. Proceedings in Obstetrics and Gynecology, 2017, 7, 1-6.	0.1	0
15	Herniated gravid uterus through an infra-umbilical laparotomy scar: a case report. Proceedings in Obstetrics and Gynecology, 2017, 7, 1-6.	0.1	0
16	Recurrent second-trimester intrauterine fetal death due to undiagnosed atrioventricular block: A case report. Proceedings in Obstetrics and Gynecology, 2017, 7, 1-7.	0.1	0
17	A rare case of giant dermoid cyst with ipsilateral paratubal cystadenoma during pregnancy. Proceedings in Obstetrics and Gynecology, 2017, 7, 1-9.	0.1	0
18	A rare case of lethal campomelic dysplasia. Proceedings in Obstetrics and Gynecology, 2018, 8, 1-6.	0.1	0