## Giovanni Carbognin

List of Publications by Year in descending order

Source: https://exaly.com/author-pdf/2796668/publications.pdf Version: 2024-02-01

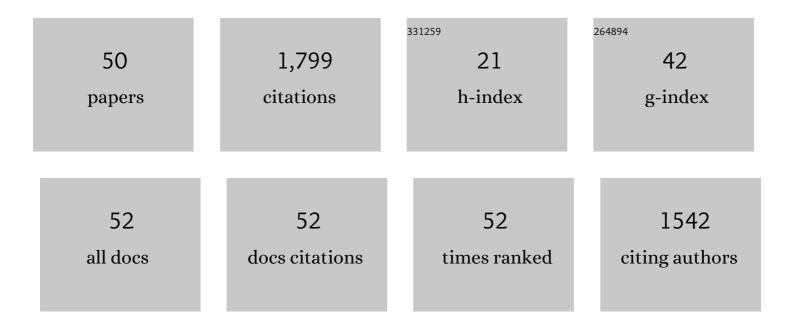

#	Article	IF	CITATIONS
1	Diagnostic Performance of Dual-Energy CT for Detecting Painful Hip Prosthesis Loosening. Radiology, 2021, 300, 641-649.	3.6	11
2	Evaluation of glenoid labral tears: comparison between dual-energy CT arthrography and MR arthrography of the shoulder. Radiologia Medica, 2020, 125, 39-47.	4.7	6
3	Role of diffusion tensor imaging of sciatic nerve in symptomatic patients with inconclusive lumbar MRI. European Journal of Radiology, 2020, 131, 109249.	1.2	6
4	Identification of bone marrow edema of the ankle: diagnostic accuracy of dual-energy CT in comparison with MRI. Radiologia Medica, 2019, 124, 1028-1036.	4.7	31
5	Preoperative Imaging Evaluation after Downstaging of Pancreatic Ductal Adenocarcinoma: A Multi-Center Study. Cancers, 2019, 11, 267.	1.7	24
6	Identification of residual–recurrent cholesteatoma in operated ears: diagnostic accuracy of dual-energy CT and MRI. Radiologia Medica, 2019, 124, 478-486.	4.7	11
7	Diagnostic accuracy of dual-energy CT and virtual non-calcium techniques to evaluate bone marrow edema in vertebral compression fractures. Radiologia Medica, 2019, 124, 487-494.	4.7	23
8	When and how to treat women with HER2-positive, small (pT1a-b), node-negative breast cancer?. Critical Reviews in Oncology/Hematology, 2018, 128, 130-138.	2.0	6
9	Characterization of adrenal lesions using MDCT wash-out parameters: diagnostic accuracy of several combinations of intermediate and delayed phases. Radiologia Medica, 2018, 123, 833-840.	4.7	18
10	MR arthrography of the shoulder: evaluation of isotropic 3D intermediate-weighted FSE and hybrid GRE T1-weighted sequences. Radiologia Medica, 2017, 122, 353-360.	4.7	9
11	Magnetic resonance imaging in pure neural leprosy. International Journal of Infectious Diseases, 2017, 60, 42-43.	1.5	7
12	MR arthrography of the hip: evaluation of isotropic 3D intermediate-weighted FSE and hybrid GRE T1-weighted sequences. Radiologia Medica, 2017, 122, 774-784.	4.7	11
13	Surprising Complete Response of Intramedullary Spinal Cord Metastasis from Breast Cancer: A Case Report and Literature Review. Tumori, 2017, 103, S28-S30.	0.6	2
14	Neuroendocrine Carcinoma of the Breast: Current Evidence and Future Perspectives. Oncologist, 2016, 21, 28-32.	1.9	92
15	18F-Sodium Fluoride PET–CT for the Assessment of Brain Metastasis from Lung Adenocarcinoma. Journal of Thoracic Oncology, 2015, 10, e67-e68.	0.5	6
16	Mucin-Producing Cystic Neoplasms. , 2013, , 1419-1446.		0
17	Endovascular treatment in postpartum haemorrhage. Radiologia Medica, 2013, 118, 215-228.	4.7	1
18	Haemosuccus pancreaticus in chronic pancreatitis: Direct diagnosis by CT. Digestive and Liver Disease, 2011, 43, e11.	0.4	1

**GIOVANNI CARBOGNIN** 

0

#	ARTICLE	IF	CITATIONS
19	Inflammatory breast carcinoma and locally advanced breast carcinoma: characterisation with MR imaging. Radiologia Medica, 2011, 116, 71-83.	4.7	14
20	MR-guided vacuum-assisted breast biopsy in the management of incidental enhancing lesions detected by breast MR imaging. Radiologia Medica, 2011, 116, 876-885.	4.7	13
21	Multifocal, multicentric and contralateral breast cancers: breast MR imaging in the preoperative evaluation of patients with newly diagnosed breast cancer. Radiologia Medica, 2011, 116, 1226-1238.	4.7	35
22	Combined radiofrequency and kyphoplasty in painful osteolytic metastases to vertebral bodies. Radiologia Medica, 2010, 115, 261-271.	4.7	21
23	Fischer's score criteria correlating with histopathological prognostic factors in invasive breast cancer. Radiologia Medica, 2010, 115, 421-433.	4.7	14
24	Inflammatory breast cancer: MR imaging findings. Radiologia Medica, 2010, 115, 70-82.	4.7	13
25	Utility of second-look ultrasound in the management of incidental enhancing lesions detected by breast MR imaging. Radiologia Medica, 2010, 115, 1234-1245.	4.7	51
26	Treatment of type-A3 amyelic thoracolumbar fractures (burst fractures) with kyphoplasty: initial experience. Radiologia Medica, 2009, 114, 133-140.	4.7	9
27	Autoimmune pancreatitis: imaging findings on contrast-enhanced MR, MRCP and dynamic secretin-enhanced MRCP. Radiologia Medica, 2009, 114, 1214-1231.	4.7	70
28	Imaging of Pancreatic Pseudocyst. Medical Radiology, 2009, , 269-293.	0.0	0
29	Autoimmune Pancreatitis: CT Patterns and Their Changes after Steroid Treatment. Radiology, 2008, 247, 435-443.	3.6	101
30	Collateral branches IPMTs: secretin-enhanced MRCP. Abdominal Imaging, 2007, 32, 374-380.	2.0	41
31	Branch duct IPMTs: value of cross-sectional imaging in the assessment of biological behavior and follow-up. Abdominal Imaging, 2006, 31, 320-325.	2.0	51
32	Angiosonography in suspicious breast lesions with non-diagnostic FNAC: comparison with Power Doppler US. Radiologia Medica, 2006, 111, 61-72.	4.7	4
33	Assessment of pelvic endometriosis: correlation of US and MRI with laparoscopic findings. Radiologia Medica, 2006, 111, 687-701.	4.7	28
34	Endovascular versus Surgical Preemptive Repair of Forearm Arteriovenous Fistula Juxta-Anastomotic Stenosis: Analysis of Data Collected Prospectively from 1999 to 2004. Clinical Journal of the American Society of Nephrology: CJASN, 2006, 1, 448-454.	2.2	93
35	Pancreatic Neoplasms and Tumor-like Conditions. , 2005, , 409-446.		2

Diagnostic Imaging: Diagnosis and Staging. , 2005, , 23-34.

3

**GIOVANNI CARBOGNIN** 

#	Article	IF	CITATIONS
37	Retroperitoneal Tumors. , 2005, , 619-643.		3
38	Spiral computed tomography assessment of resectability of pancreatic ductal adenocarcinoma: analysis of results. Digestive and Liver Disease, 2002, 34, 739-747.	0.4	9
39	What preoperative assessment is necessary for insulinomas? Calculating the degree of waste: analysis of 29 cases. Chirurgia Italiana, 2002, 54, 597-604.	0.2	5
40	Autoimmune Pancreatitis: Possibilities of CT Characterization. Pancreatology, 2001, 1, 246-253.	0.5	68
41	Cystic pancreatic masses: cross-sectional imaging observations and serial follow-up. Abdominal Imaging, 2001, 26, 640-647.	2.0	103
42	Nonfunctioning endocrine tumors of the pancreas: possibilities of spiral CT characterization. European Radiology, 2001, 11, 1175-1183.	2.3	91
43	Intraductal papillary mucinous tumors of the pancreas: spectrum of CT and MR findings with pathologic correlation. European Radiology, 2001, 11, 1939-1951.	2.3	62
44	CT features of malignant mucinous cystic tumors of the pancreas. European Radiology, 2001, 11, 1626-1630.	2.3	129
45	Duodenal duplication cyst identified with MRCP. European Radiology, 2000, 10, 1277-1279.	2.3	10
46	Afferent loop syndrome presenting as enterolith after Billroth II subtotal gastrectomy: a case report. Abdominal Imaging, 2000, 25, 129-131.	2.0	26
47	Intraductal Papillary Mucinous Tumor of the Pancreas: A Pictorial Essay. Radiographics, 1999, 19, 1447-1463.	1.4	167
48	Thoracic aorta: comparison of single-dose breath-hold and double-dose non-breath-hold gadolinium-enhanced three-dimensional MR angiography American Journal of Roentgenology, 1999, 173, 145-150.	1.0	35
49	Characterization of Cystic Tumors of the Pancreas: CT Accuracy. Journal of Computer Assisted Tomography, 1999, 23, 906-912.	0.5	172
50	Cystic dystrophy of the duodenal wall: radiologic findings Radiology, 1997, 205, 741-747.	3.6	94