Frederic R Lyimo

List of Publications by Year in descending order

Source: https://exaly.com/author-pdf/2510204/publications.pdf Version: 2024-02-01

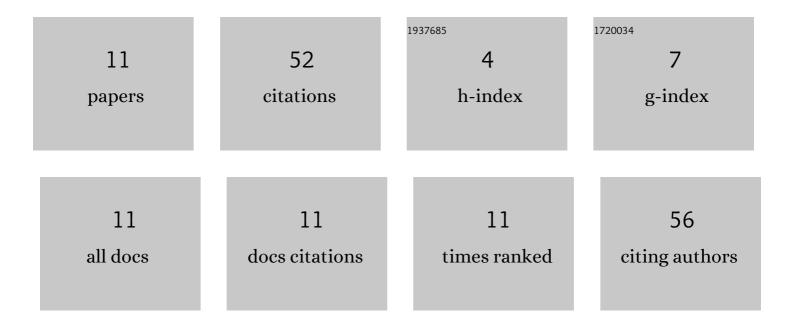

#	Article	IF	CITATIONS
1	Complete heart block ensuing from a metastatic small cell carcinoma: a case report. Journal of Medical Case Reports, 2022, 16, 77.	0.8	5
2	Massive Bilateral Hydroureteronephrosis and End-Stage Renal Disease Ensuing From Chronic Schistosomiasis: A Case Report. Journal of Investigative Medicine High Impact Case Reports, 2020, 8, 232470962091091.	0.6	1
3	Takayasu Arteritis Mistaken for Epilepsy: A Case Presenting With Convulsive Syncope. Journal of Medical Cases, 2020, 11, 37-40.	0.7	1
4	Complex congenital cardiac anomalies in the setting of right isomerism in a 31-month-old infant: a case report. Journal of Medical Case Reports, 2018, 12, 324.	0.8	4
5	Primary mediastinal large B cell lymphoma in a woman who is human immunodeficiency virus positive presenting with superior vena cava syndrome: a case report. Journal of Medical Case Reports, 2017, 11, 38.	0.8	2
6	Bilateral ocular ischemia-induced blindness as a presenting manifestation of Takayasu arteritis: a case report. Journal of Medical Case Reports, 2017, 11, 153.	0.8	10
7	Bilateral multiple pulmonary artery aneurysms associated with cavitary pulmonary tuberculosis: a case report. Journal of Medical Case Reports, 2017, 11, 196.	0.8	4
8	Spontaneous Subdural Empyema Following a High-Parasitemia Falciparum Infection in a 58-Year-Old Female From a Malaria-Endemic Region. Journal of Investigative Medicine High Impact Case Reports, 2016, 4, 232470961666656.	0.6	14
9	Semilobar holoprosencephaly in a 12-month-old baby boy born to a primigravida patient with type 1 diabetes mellitus: a case report. Journal of Medical Case Reports, 2016, 10, 358.	0.8	7
10	Bilateral anomalous drainage of the posterior divisions of renal veins into the azygos venous system in a 20-year-old woman: a case report. Journal of Medical Case Reports, 2016, 10, 344.	0.8	3
11	Anomalous Origin of the Right Pulmonary Artery From the Ascending Aorta in a 10-Month-Old Child. Journal of Investigative Medicine High Impact Case Reports, 2016, 4, 232470961664899.	0.6	1