Massimo Tonolini

List of Publications by Year in descending order

Source: https://exaly.com/author-pdf/2346689/publications.pdf Version: 2024-02-01

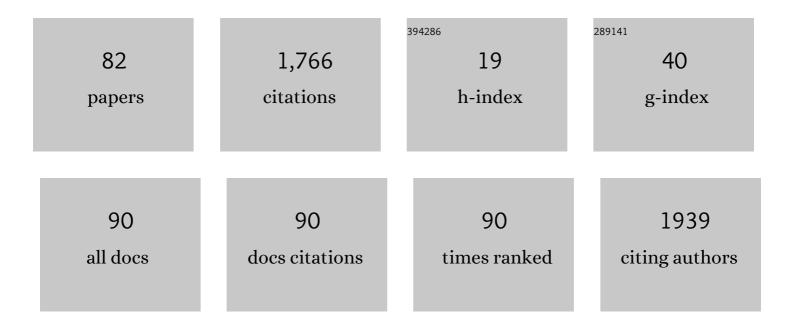

| # | Article | IF | CITATIONS |
|----|--|-----|-----------|
| 1 | Essential Techniques for Successful Radio-frequency Thermal Ablation of Malignant Hepatic Tumors. Radiographics, 2001, 21, S17-S35. | 1.4 | 331 |
| 2 | Ultrasound of thyroid, parathyroid glands and neck lymph nodes. European Radiology, 2001, 11, 2411-2424. | 2.3 | 216 |
| 3 | Guidance and monitoring of radiofrequency liver tumor ablation with contrast-enhanced ultrasound. European Journal of Radiology, 2004, 51, S19-S23. | 1.2 | 189 |
| 4 | The role of contrast-enhanced ultrasound in the detection of focal liver leasions. European Radiology, 2001, 11, E15-E26. | 2.3 | 145 |
| 5 | Aspergillus meningitis: A rare clinical manifestation of central nervous system aspergillosis. Case report and review of 92 cases. Journal of Infection, 2013, 66, 218-238. | 1.7 | 93 |
| 6 | Transperineal Perineal Ultrasound Versus Magnetic Resonance Imaging In the Assessment of Perianal Crohn's Disease. Inflammatory Bowel Diseases, 2013, 19, 2737-2743. | 0.9 | 55 |
| 7 | Urgent MRI with MR cholangiopancreatography (MRCP) of acute cholecystitis and related complications: diagnostic role and spectrum of imaging findings. Emergency Radiology, 2012, 19, 341-348. | 1.0 | 51 |
| 8 | Monitoring RF ablation. European Radiology, Supplement, 2004, 14, P34-P42. | 1.8 | 50 |
| 9 | HIV-related/AIDS cholangiopathy: pictorial review with emphasis on MRCP findings and differential diagnosis. Clinical Imaging, 2013, 37, 219-226. | 0.8 | 30 |
| 10 | Extravasation of Radiographic Contrast Media: Prevention, Diagnosis, and Treatment. Current Problems in Diagnostic Radiology, 2012, 41, 52-55. | 0.6 | 26 |
| 11 | MRI and CT of anal carcinoma: a pictorial review. Insights Into Imaging, 2013, 4, 53-62. | 1.6 | 26 |
| 12 | Multidetector CT cystography for imaging colovesical fistulas and iatrogenic bladder leaks. Insights Into Imaging, 2012, 3, 181-187. | 1.6 | 24 |
| 13 | Common and unusual diseases involving the iliopsoas muscle compartment: spectrum of cross-sectional imaging findings. Abdominal Imaging, 2012, 37, 118-139. | 2.0 | 24 |
| 14 | Non-perforated peptic ulcer disease: multidetector CT findings, complications, and differential diagnosis. Insights Into Imaging, 2017, 8, 455-469. | 1.6 | 23 |
| 15 | Common and unusual urogenital Crohn's disease complications: spectrum of cross-sectional imaging findings. Abdominal Imaging, 2013, 38, 32-41. | 2.0 | 22 |
| 16 | Ileal pouch and related complications: spectrum of imaging findings with emphasis on MRI. Abdominal Imaging, 2011, 36, 698-706. | 2.0 | 21 |
| 17 | Cross-sectional imaging of complicated urinary infections affecting the lower tract and male genital organs. Insights Into Imaging, 2016, 7, 689-711. | 1.6 | 21 |
| 18 | Cross-sectional imaging of common and unusual complications after endoscopic retrograde cholangiopancreatography. Insights Into Imaging, 2015, 6, 323-338. | 1.6 | 20 |

| # | Article | IF | CITATIONS |
|----|---|-----|-----------|
| 19 | Multidetector CT of expected findings and early postoperative complications after current techniques for ventral hernia repair. Insights Into Imaging, 2016, 7, 541-551. | 1.6 | 20 |
| 20 | Radiation overexposure from repeated CT scans in young adults with acute abdominal pain. Emergency Radiology, 2018, 25, 21-27. | 1.0 | 20 |
| 21 | Nontraumatic splenic emergencies: cross-sectional imaging findings and triage. Emergency Radiology, 2013, 20, 323-332. | 1.0 | 19 |
| 22 | Cross-sectional imaging of iatrogenic complications after extracorporeal and endourological treatment of urolithiasis. Insights Into Imaging, 2014, 5, 677-689. | 1.6 | 18 |
| 23 | Enterocutaneous fistulas: a primer for radiologists with emphasis on CT and MRI. Insights Into Imaging, 2017, 8, 537-548. | 1.6 | 17 |
| 24 | Multidetector CT of expected findings and complications after contemporary inguinal hernia repair surgery. Diagnostic and Interventional Radiology, 2016, 22, 422-429. | 0.7 | 15 |
| 25 | Atraumatic splenic rupture, an underrated cause of acute abdomen. Insights Into Imaging, 2016, 7, 641-646. | 1.6 | 15 |
| 26 | Totally laparoscopic, multi-stage, restorative proctocolectomy for inflammatory bowel diseases. A prospective study on safety, efficacy and long-term results. Digestive and Liver Disease, 2018, 50, 1283-1291. | 0.4 | 15 |
| 27 | Water enema multidetector CT technique and imaging of diverticulitis and chronic inflammatory bowel diseases. Insights Into Imaging, 2013, 4, 309-320. | 1.6 | 14 |
| 28 | Acute HIV-related gastrointestinal disorders and complications in the antiretroviral era: spectrum of cross-sectional imaging findings. Abdominal Imaging, 2013, 38, 994-1004. | 2.0 | 12 |
| 29 | Early cross-sectional imaging following open and laparoscopic cholecystectomy: a primer for radiologists. Insights Into Imaging, 2018, 9, 925-941. | 1.6 | 12 |
| 30 | Hemorrhagic Complications of Anticoagulant Therapy: Role of Multidetector Computed Tomography and Spectrum of Imaging Findings From Head to Toe. Current Problems in Diagnostic Radiology, 2012, 41, 233-247. | 0.6 | 11 |
| 31 | Usefulness of paclitaxel-releasing high-pressure balloon associated with cutting balloon angioplasty for treatment of outflow stenoses of failing hemodialysis arteriovenous shunts. Radiologia Medica, 2017, 122, 69-76. | 4.7 | 11 |
| 32 | Multidetector CT of expected findings and complications after hysterectomy. Insights Into Imaging, 2018, 9, 369-383. | 1.6 | 10 |
| 33 | Emergency CT for assessment and management of blunt traumatic splenic injuries at a Level 1 Trauma Center: 13-year study. Emergency Radiology, 2018, 25, 489-497. | 1.0 | 10 |
| 34 | Cross-sectional imaging of acute gynaecologic disorders: CT and MRI findings with differential diagnosis—part II: uterine emergencies and pelvic inflammatory disease. Insights Into Imaging, 2019, 10, 118. | 1.6 | 10 |
| 35 | Elucidating vaginal fistulas on CT and MRI. Insights Into Imaging, 2019, 10, 123. | 1.6 | 10 |
| 36 | Ethylene–vinyl alcohol copolymer as embolic agent for treatment of type II endoleak: our experience. Radiologia Medica, 2017, 122, 154-159. | 4.7 | 9 |

| # | Article | IF | CITATIONS |
|----|---|-----|-----------|
| 37 | Multidetector CT imaging of post-robot-assisted laparoscopic radical prostatectomy complications. Insights Into Imaging, 2013, 4, 711-721. | 1.6 | 8 |
| 38 | Symptomatic and complicated nonhereditary developmental liver cysts: cross-sectional imaging findings. Emergency Radiology, 2014, 21, 301-308. | 1.0 | 8 |
| 39 | Complications of Sporadic, Hereditary, and Acquired Renal Cysts: Cross-Sectional Imaging Findings. Current Problems in Diagnostic Radiology, 2014, 43, 80-90. | 0.6 | 8 |
| 40 | Endoscopic stenting of malignant, benign and iatrogenic colorectal disorders: a primer for radiologists. Insights Into Imaging, 2019, 10, 80. | 1.6 | 8 |
| 41 | Cross-sectional imaging of acute gynaecologic disorders: CT and MRI findings with differential diagnosis—part I: corpus luteum and haemorrhagic ovarian cysts, genital causes of haemoperitoneum and adnexal torsion. Insights Into Imaging, 2019, 10, 119. | 1.6 | 8 |
| 42 | Multidetector CT imaging of complications after laparoscopic nephron-sparing surgery. Insights Into Imaging, 2015, 6, 465-478. | 1.6 | 7 |
| 43 | Elucidating early CT after pancreatico-duodenectomy: a primer for radiologists. Insights Into Imaging, 2018, 9, 425-436. | 1.6 | 7 |
| 44 | A closer look at the stoma: multimodal imaging of patients with ileostomies and colostomies. Insights Into Imaging, 2019, 10, 41. | 1.6 | 7 |
| 45 | Pictorial review of normal postoperative cross-sectional imaging findings and infectious complications following laparoscopic appendectomy. Insights Into Imaging, 2015, 6, 65-72. | 1.6 | 6 |
| 46 | Advanced endoscopic interventions on the pancreas and pancreatic ductal system: a primer for radiologists. Insights Into Imaging, 2019, 10, 5. | 1.6 | 6 |
| 47 | Comprehensive MRI diagnosis of sacral osteomyelitis and multiple muscle abscesses as a rare complication of fistulizing Crohn's disease. Journal of Crohn's and Colitis, 2011, 5, 473-476. | 0.6 | 5 |
| 48 | Mesenterial, omental, and peritoneal disorders in antiretroviral-treated HIV/AIDS patients: spectrum of cross-sectional imaging findings. Clinical Imaging, 2013, 37, 427-439. | 0.8 | 5 |
| 49 | Spontaneous pneumobilia revealing choledocho-duodenal fistula: A rare complication of peptic ulcer disease. Journal of Emergencies, Trauma and Shock, 2013, 6, 146. | 0.3 | 5 |
| 50 | Letter to the editor: spontaneous renal haemorrhage in end-stage renal disease. Insights Into Imaging, 2015, 6, 693-695. | 1.6 | 5 |
| 51 | Diffusion-weighted MRI: new paradigm for the diagnosis of interstitial oedematous pancreatitis. Gland Surgery, 2019, 8, 197-206. | 0.5 | 5 |
| 52 | Renal and Urologic Disorders in Antiretroviral-Treated Patients with HIV Infection or AIDS: Spectrum of Cross-Sectional Imaging Findings. Current Problems in Diagnostic Radiology, 2013, 42, 266-278. | 0.6 | 4 |
| 53 | Pneumatosis intestinalis and perforation in Crohn's disease: Worrisome or not?. Journal of Crohn's and Colitis, 2014, 8, 338-339. | 0.6 | 4 |
| 54 | Evaluation of tablet ultrasound for routine abdominal interventional procedures. Radiologia Medica, 2016, 121, 675-680. | 4.7 | 4 |

0

| # | Article | IF | CITATIONS |
|----|--|-----|-----------|
| 55 | ePTFE stent graft in non-steno-occlusive arterial disease: 2 centers retrospective study. Radiologia Medica, 2016, 121, 482-493. | 4.7 | 4 |
| 56 | Contrast Medium Extravasation: The Importance of Radiographic Assessment. Current Problems in Diagnostic Radiology, 2016, 45, 236-237. | 0.6 | 4 |
| 57 | Early postoperative imaging after non-bariatric gastric resection: a primer for radiologists. Insights Into Imaging, 2017, 8, 393-404. | 1.6 | 4 |
| 58 | Hemoperitoneum from splenic rupture in an expatriate. Journal of Emergencies, Trauma and Shock, 2012, 5, 100. | 0.3 | 3 |
| 59 | Multidetector CT of iatrogenic and self-inflicted vascular lesions and infections at the groin. Insights Into Imaging, 2018, 9, 631-642. | 1.6 | 3 |
| 60 | Ablation of Liver Metastases. , 2005, , 311-321. | | 3 |
| 61 | Guidance of Percutaneous Tumor Ablation Procedures. , 2006, , 69-76. | | 3 |
| 62 | Anorectal Opportunistic Diseases in Human Immunodeficiency Virus/Acquired Immunodeficiency Syndrome Patients: Spectrum of Cross-Sectional Imaging Findings. Current Problems in Diagnostic Radiology, 2012, 41, 220-232. | 0.6 | 2 |
| 63 | Magnetic resonance imaging clinches diagnosis of haemorrhagic liver cyst. Digestive and Liver Disease, 2013, 45, 1061. | 0.4 | 2 |
| 64 | Predicting Risk of Contrast-Induced Nephrotoxicity in Hospitalized Patients Undergoing Computed Tomography Using the Mehran Stratification Score. Current Problems in Diagnostic Radiology, 2016, 45, 238-239. | 0.6 | 2 |
| 65 | Imaging the operated colon using water-enema multidetector CT, with emphasis on surgical anastomoses. Insights Into Imaging, 2018, 9, 413-423. | 1.6 | 2 |
| 66 | Reversible Acute Duodenitis as a Complication of Endoscopic Biliary Stenting. Journal of Gastrointestinal and Liver Diseases, 2020, 23, 8. | 0.5 | 2 |
| 67 | A foot-drop case. Internal and Emergency Medicine, 2010, 5, 321-324. | 1.0 | 1 |
| 68 | Assessment of the disease extension in children and adolescents with IBD: Comparison of bowel ultrasound and magnetic resonance enterography. Digestive and Liver Disease, 2014, 46, e120. | 0.4 | 1 |
| 69 | Ulcerative Colitis and Ileal Pouch Surgery. , 2013, , 177-183. | | 1 |
| 70 | Reversible acute duodenitis as a complication of endoscopic biliary stenting. Journal of Gastrointestinal and Liver Diseases, 2014, 23, 8. | 0.5 | 1 |
| 71 | Ultrasound Imaging in Tumor Ablation. , 2005, , 135-147. | | 0 |
| | | | |

⁷² Imaging of Extrarenal Spread, Fistulising and Atypical Pyelonephritis. , 2018, , 99-112.

5

| # | Article | IF | CITATIONS |
|----|--|-----|-----------|
| 73 | Cross-Sectional Imaging of Renal Cyst Infection. , 2018, , 121-126. | | Ο |
| 74 | Cross-Sectional Imaging of Urinary Bladder, Prostate and Seminal Vesicle Infections. , 2018, , 155-172. | | 0 |
| 75 | Cross-Sectional Imaging of Urethral, Penile and Scrotal Infections. , 2018, , 173-182. | | О |
| 76 | Cross-Sectional Imaging of Urosepsis. , 2018, , 185-189. | | 0 |
| 77 | Cross-Sectional Imaging of Acute Pyeloureteritis and Pyonephrosis. , 2018, , 73-83. | | О |
| 78 | Post-surgical Findings and Post-treatment MRI Follow-Up. , 2013, , 169-176. | | 0 |
| 79 | Imaging of Ileal Pouch Surgery and Related Complications. , 2014, , 125-139. | | Ο |
| 80 | Imaging Findings of Complications After Endoscopic Retrograde Cholangiopancreatography (ERCP) and Biliary Stenting. , 2016, , 89-109. | | 0 |
| 81 | Imaging Techniques, Expected and Reactive Appearances After Endoscopic Retrograde Cholangiopancreatography (ERCP). , 2016, , 77-87. | | Ο |
| 82 | Appendiceal mucocele in ulcerative colitis: a rare association and a crucial preoperative diagnosis. Journal of Gastrointestinal and Liver Diseases, 2015, 24, 128-9. | 0.5 | 0 |